Review

#### **Open Access**

Check for updates

# Oligometastatic prostate cancer: a new horizon for robotic radical prostatectomy

Vinayak G. Wagaskar<sup>1</sup>, Flora Barthe<sup>1,2</sup>, Alberto Martini<sup>3</sup>, Prasanna Sooriakumaran<sup>4,5</sup>, Ash Tewari<sup>1</sup>

<sup>1</sup>Department of Urology, Icahn School of Medicine at Mount Sinai Hospital, New York, NY 10029, USA.

<sup>2</sup>The Urology, Andrology, Renal Transplant Unit, Hospital Pasteur 2, Nice 06000, France.

<sup>3</sup>Department of Urology, Urological Research Institute, Vita-Salute University, San Raffaele Scientific Institute, Milan 20132, Italy. Department of Urology, Cleveland Clinic London, London NW3 2QG, UK.

<sup>5</sup>Department of Urology, University College London Hospitals NHS Foundation Trust, London NW3 2QG, UK.

Correspondence to: Dr. Vinayak G. Wagaskar, Department of Urology, Icahn School of Medicine at Mount Sinai Hospital, 1425 Madison Avenue, New York, NY 10029, USA. E-mail: vinayak.wagaskar@mountsinai.org

How to cite this article: Wagaskar VG, Barthe F, Martini A, Sooriakumaran P, Tewari A. Oligometastatic prostate cancer: a new horizon for robotic radical prostatectomy. Mini-invasive Surg 2022;6:14. https://dx.doi.org/10.20517/2574-1225.2021.106

Received: 1 Sep 2021 First Decision: 18 Oct 2021 Revised: 23 Dec 2021 Accepted: 29 Jan 2022 Published: 8 Mar 2022

Academic Editor: Giulio Belli Copy Editor: Xi-Jun Chen Production Editor: Xi-Jun Chen

### Abstract

The advent of modern diagnostic techniques and improved patient monitoring in the setting of clinical trials has led to an increased diagnosis of oligometastatic prostate cancer (OMPC), defined as three-to-five metastatic deposits in a single organ or multiple organs. OMPC is increasingly diagnosed in men who were in the past considered to have organ-confined disease. OMPC occurs at the transition between localized prostate cancer and widespread metastases. Our review evaluates the available evidence regarding robot-assisted cytoreductive prostatectomy feasibility and oncological outcomes in oligometastatic settings. We also consider the limitations and future directions for this approach. We performed a non-systematic PubMed and Google Scholar search. We screened pertinent studies published from 2014 up to May 2021. Our search identified 524 records. After excluding duplication, 54 full-text articles were identified and were screened for eligibility. We found nine papers (863 patients) that met the inclusion criteria for the review. The outcomes evaluated were 1-, 3-, and 5-year progression-free survival, cancer-specific and overall survival rates. Our review article demonstrates the feasibility and safety of Robot-assisted radical prostatectomy in patients with OMPC with proven oncological benefits. Prospective studies are ongoing and may provide further solid evidence.

**Keywords:** Oligometastatic prostate cancer, robotic radical prostatectomy, metastatic prostate cancer, localized prostate cancer



© The Author(s) 2022. Open Access This article is licensed under a Creative Commons Attribution 4.0 International License (https://creativecommons.org/licenses/by/4.0/), which permits unrestricted use, sharing, adaptation, distribution and reproduction in any medium or format, for any purpose, even commercially, as

long as you give appropriate credit to the original author(s) and the source, provide a link to the Creative Commons license, and indicate if changes were made.





# INTRODUCTION

Oligometastatic prostate cancer (OMPC) is generally defined as cancer in patients with 3-5 metastatic deposits in a single organ or multiple organs on conventional imaging. With the advent of modern diagnostic techniques and improved patient monitoring in the setting of clinical trials, OMPC is increasingly diagnosed in men who were in the past considered to have organ-confined disease<sup>[1,2]</sup>. OMPC occurs at the transition between localized prostate cancer and widespread metastases. Recent data suggest that molecular differences exist between OMPC and polymetastatic prostate cancer (PMPC) {metastases at > 5 sites}. It is known, as well, that OMPC patient populations behave differently from PMPC in the clinical setting<sup>[3-5]</sup>. A compelling difference in overall survival in men with OMPC *vs.* PMPC has also been shown (< 5 metastases at the time of diagnosis)<sup>[6]</sup>.

Men with localized prostate cancer are managed with active surveillance, focal therapy, or radical therapy, either radical prostatectomy or radiotherapy<sup>[7]</sup>. Robot-assisted radical prostatectomy (RARP) is the most common form of surgical treatment for localized prostate cancer. The current standard of care for men with metastatic prostate cancer (MPC) is chemohormonal therapy or androgen deprivation therapy with/without abiraterone acetate/prednisone<sup>[8]</sup>. Treatment of a primary tumor in the metastatic setting is pursued only as a palliative measure (e.g., patients with significant local symptoms secondary to primary tumor)<sup>[9]</sup>. It is biologically feasible, however, that an unchecked local tumor may encourage the progression of metastases, possibly acting as a source for tumor seeding, which has been shown in other types of metastatic cancer. This would mean that the longer the primary tumor remains in the body, the greater the chances of new metastatic deposits<sup>[10]</sup>. It is logical to say that treating primary tumor can delay the progression of metastases and improve survival in men with MPC.

Regardless of unsatisfactory evidence from survival statistics, local treatment is sometimes used in the management of OMPC. Our review evaluates the available evidence regarding robot-assisted cytoreductive prostatectomy (CRP) feasibility and oncological outcomes in oligometastatic settings. We also consider the limitations and future directions for this approach.

### EVIDENCE ACQUISITION AND SEARCH STRATEGY

A non-systematic PubMed and Google Scholar search were performed for English language publications from January 2014 to May 2021. Key search terms included "prostate cancer" and "oligometastatic" or "cytoreductive prostatectomy" or "robot-assisted prostatectomy" AND "oligometastatic". At first, we searched the abstracts of studies for relevant inclusion. Next, we retrieved full-text original articles from the selected abstracts. We utilized two reviewers (VW, FB) to independently assess abstracts and original articles for eligibility. We classified the relevant materials as inclusion, unsure, or exclusion. In the case of dispute between the two reviewers, consensus was reached to resolve the difference of opinion. Detailed screening of relevant full-text-articles' references was performed to identify additional pertinent articles not found in the PubMed database and through Google Scholar. Following studies were excluded: non-relevant or partially relevant secondary publications and systematic reviews, unavailable full-text articles. Figure 1 demonstrates flow chart of search strategy and final number of articles included in the current review.

Studies were eligible for inclusion in our review if they included patients who opted for open or robotassisted cytoreductive prostatectomy for histologically proven prostate cancer and evidence of oligometastatic disease on relevant imaging or biopsy. As a primary outcome, we evaluated whether the proposed open or robot-assisted CRP was associated with progression-free survival (PFS), cancer-specific survival (CSS) or overall survival (OS). Studies without CRP or oncological outcomes were excluded.

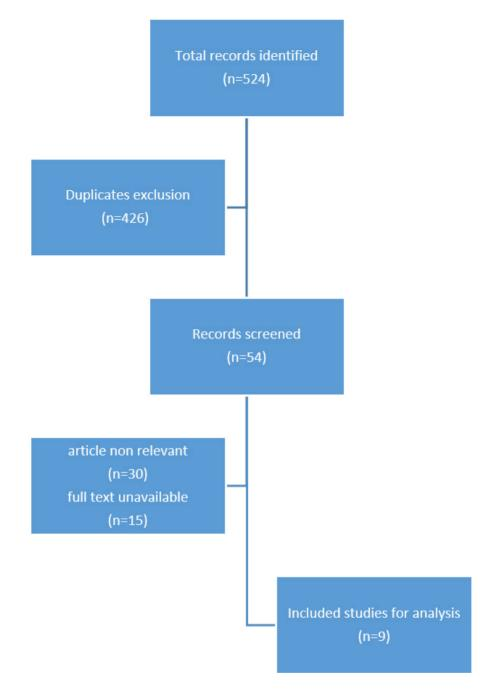



#### **Definition of progression**

PFS was defined as the time from starting androgen deprivation therapy to the evidence of biochemical or clinical progression. Biochemical progression was defined as two consecutive PSA readings  $\geq$  0.2 ng/mL separated by 2-week intervals if PSA decreased to undetectable serum levels postoperatively. Clinical progression was determined as the onset of new symptoms due to local progression or distant metastases. CSS was defined as the time from prostate cancer diagnosis to death related to prostate cancer events. OS was defined as the time from prostate cancer diagnosis to death from any noncancer-related cause.

### DATA-EXTRACTION

Table 1 shows the summary of included studies that were finalized after evidence acquisition and search strategy. It involves sample size, study design, the definition of OMPC, and the selected approach - CRP, PFS, CCS, and OS [Table 1].

# RESULTS

Our search identified 524 records. After excluding duplication, 54 full-text articles were identified and were screened for eligibility. We found nine papers (863 patients) that met the inclusion criteria for the review. Four studies were retrospective; four were population-based. One study was prospective.

Heidenreich et al.<sup>[7]</sup> assessed 113 patients with osseous MPC who underwent CRP. The results showed 80% 5-year OS, 9% risk of surgery-related complications, and 68% urinary continence at 12 months after CRP. Sooriakumaran et al.<sup>[11]</sup> retrospectively assessed 106 patients with MPC who underwent CRP with extended lymphadenectomy. They reported 89% OS at 23 months, 64% urinary continence at 3 months, and 14% surgery-related complications. Jang et al.<sup>[12]</sup> retrospectively reviewed records of 79 men with OMPC, 38 of whom underwent robot-assisted CRP. They found 75% PFS in patients with RA-CRP vs. 40% PFS in men without RA-CRP at 40 months. Additionally, 5% of men experienced surgery-related complications in the RA-CRP group. Culp et al.<sup>[13]</sup> used a population-based SEER database of 8185 men with MPC of whom 245 underwent CRP. They reported CSS of 76% in CRP vs. 61% with non-CRP men at 5 years. The authors also noted OS at 5 years at 67% in the CRP group vs. 53% in the non-CRP group. Gandaglia et al.<sup>[14]</sup> analyzed perioperative and long-term (7 years) oncologic outcomes of radical prostatectomy in a selected cohort of 11 patients with OMPC treated with RP and extended pelvic lymph node dissection. PFS was 45% and CSM was 82% with 18% of grade 3 post-operative complications. Satkunasivam et al.<sup>[15]</sup> assessed survival following local therapy in comparison with no local therapy for 4069 men with metastatic prostate cancer from the SEER-Medicare linked database. RP compared to NLT was associated with a 52% reduction in the risk of prostate cancer-specific mortality (HR = 0.48, 95%CI: 0.27-0.85). OS at 3 years was 73% for RP. Gratzke et al.<sup>[16]</sup> reported the results of 1538 patients from the Munich Cancer Registry with newly diagnosed MPCa. Of these, 1464 patients (95%) without surgery (RP-) vs. 74 patients (5%) underwent  $RP+^{[16]}$ . Patients in the RP+ group showed a 55% 5-year OS rate compared with 21% in the RP- group (P < P0.01). Antwi et al.<sup>[17]</sup> evaluated 7858 patients obtained from the SEER program who underwent RP or BT. In the RP group, they found a 73% (HR = 0.27, 95%CI: 0.20-0.38) lower risk of all-cause mortality and 72% (HR = 0.28, 95%CI: 0.20-0.39) reduced risk of death from prostate cancer<sup>[17]</sup>. Poelaert *et al*.<sup>[18]</sup> prospectively compared early results of 36 patients with cytoreductive radical prostatectomy (17) vs. no local treatment (29). RP group patients were younger (64 years vs. 72 years, P = 0.005), had lower initial prostate-specific antigen (15.9 g/L vs. 156 g/L, P = 0.002), and less high-volume metastatic disease (5.9% vs. 69%, P < 0.001). At 3 months 2 (6.8%), 11 (37.9%), and 2 (6.8%), patients suffered urge incontinence, obstructive voiding needing medical intervention, and ureteric obstruction, and 5 (29.4%) and 2 (11.8%) patients suffered grades 1 and 2 post-operative complications<sup>[18]</sup>.

### DISCUSSION

Robot-assisted radical prostatectomy (RARP) is the most common form of treatment in men with organconfined prostate cancer<sup>[19]</sup>. RARP has shown promising results in locally advanced prostate cancer treatment<sup>[20]</sup>. Here we reviewed 9 papers (4 retrospective, 4 population-based and 1 prospective) for oncological and functional outcomes of cytoreductive radical prostatectomy (open or robot-assisted) in OMPC settings. We identified 3 key themes: (1) improved overall survival statistics (PFS, OS, CSS) are seen after CRP for men with OMPC compared to men without CRP; (2) CPR is shown to be feasible and safe (fewer surgery-related complication rates with acceptable functional outcomes) with cytoreductive

#### Table 1. Summary of studies using CRP for OMPC

Authors	Study type	OMPC criteria (DM)	n	PFS	CSS	OS	Functional outcome	SRC (details)
Heidenreich <i>et al.</i> <sup>[7]</sup> (2018)	Retrospective	≤ 3 Bone (CT, SS)	104 (O-CRP) 9 (RA-CRP)	NR	89% at 3 years; 81% at 5 years	80% at 5 years	68% UC at 12 months	9% (5% - RL for bleeding; 4%- LD)
Sooriakumaran et al. <sup>[11]</sup> (2016)	Retrospective	M1a-M1b (CT, SS)	106 (O-CRP)	NR	NR	89% at 23 months	64% UC at 3 months	19% (14%-BT; 5%-LD)
Jang et al. <sup>[12]</sup> (2018)	Retrospective	≤5 Bone (SS)	38 (RA-CRP) 41 (NLT)	75% (RA-CRP) vs. 40% (NLT) at 40 months	NR	NR	NR	13% (8%-BT; 5%-RL for rectal injury; bleeding)
Culp et al. <sup>[13]</sup> (2014)	Population based	M1a-M1c (NR)	245 (O-CRP) 7811 (nCRP)	NR	76% (RP) vs. 61% (nCRP) at 5 years	67% (RP) vs. 53% (nCRP) at 5 years	NR	NR
Antwi and Everson <sup>[17]</sup> (2014)	Population based	M1a-M1c (SS)	222 (O-CRP)	NR	85%	82%	NR	NR
Gratzke et al. <sup>[16]</sup> (2014)	Population based	M1 (SS)	74 (O-CRP) 7811 (NLT)	NR	NR	55% (RP) vs. 21% (NLT) at 5 years	NR	NR
Satkunasivam <i>et al.</i> <sup>[15]</sup> (2015)	Population based	M1 (CT, SS)	47 (O-CRP)	NR	79% at 3 years	73% at 3 years	NR	NR
Gandaglia et al. <sup>[14]</sup> (2016)	Retrospective	≤5 Bone (CT/MRI, SS)	11 (RA-CRP)	NR	82% at 7 years	NR	NR	82% (73%-BT, 9%-RL for anastomotic leakage)
Poelaert <i>et al.</i> <sup>[18]</sup> (2017)	Prospective	< 4 Bone (SS)	1 (O-CRP) 15 (RA-CRP) 9 (NLT)	NR	100% (RP) vs. 61% (NLT) at 2 years	100% (RP) vs. 51% (NLT) at 2 years	49% UC at 3 months	0%

CRP: Cytoreductive radical prostatectomy; OMPC: oligometastatic prostate cancer; DM: diagnostic method; PFS: progression-free survival; CSS: cancer-specific survival; OS: overall survival; SRC: surgery-related complications; CT: computed tomography; SS: skeletal scintigraphy; MRI: magnetic resonance imaging; O-CRP: open cytoreductive radical prostatectomy; RA-CRP: robot-assisted cytoreductive radical prostatectomy; UC: urinary continence (defined as 0-1 pads per day); NLT: no local therapy; NR: not reported; RL: repeat laparotomy; LD: lymphocele drainage; BT: blood transfusion.

prostatectomy in OMPC settings; and (3) an emerging role for robot-assisted cytoreductive prostatectomy in selected men with OMPC.

Men diagnosed with metastatic prostate cancer usually receive systemic therapy, such as androgen deprivation therapy and chemotherapy, while radical prostatectomy is typically reserved for localized prostate cancers. However, Tzelepi *et al.*<sup>[21]</sup> demonstrated the intra-prostatic survival of lethal prostate cancer cell clones with the biological potential to metastasize despite systemic therapy. A growing body of evidence suggests that control of a primary tumor may delay the progress of metastases, thereby improving overall survival and reducing prostate cancer-specific mortality. Recently systematic review and meta-analysis were conducted that compared CRP to systemic and radiation therapy in the treatment of OMPC. This systematic review showed that CRP had significantly higher 1-, 3-, and 5-year CSS and OS rates compared to systemic therapy<sup>[22]</sup>. This review of the current literature also demonstrated that men with OMPC experience improved PFS, OS, and CSS after CRP.

Preisser *et al.*<sup>[23]</sup> compared perioperative results between CRP and RP for localized prostate cancer and reported that CRP results in more complications and longer hospital stays. However, CRP also reduces long-term local complications, including bleeding, bladder outlet obstruction, and ureteral obstruction. Published results of CR-related complication rates were 20% compared to 53% for systemic therapy and 47% for men who received radiotherapy. Surgery complication rates in our review series ranged from 5%-18%.

The debate surrounding RARP vs. ORP is unlikely to have a clear resolution soon, but an increasing number of surgeons are trained in, and routinely perform, RARP. The benefits of the technique have been described for nerve sparing and continence or sexual function preservation, and the robotic approach continues to gain acceptance for a larger number of indications. Numerous studies show that the robotic approach is increasingly becoming the first-choice strategy of urologists, even in metastatic cases<sup>[24]</sup>. In a 2010 study on CRP for OMPC patients, only 9 robotic CRP procedures were conducted vs. 104 open procedures<sup>[7]</sup>. Just a few years later, Sooriakumaran *et al.*<sup>[11]</sup> conducted a multicenter study where the choice of approach was left to the clinician's discretion and in one center, all 5 procedures (100%) were performed with robot-assisted procedures. In 2017 as described in Jang et al.<sup>[12]</sup>, 38 robotic surgeries were assessed; followed by Poelaert et al.<sup>[18]</sup> who described the outcomes of 17 patients, 16 of whom underwent robotically assisted CPR. In this study, the authors found return of 70.6% continence with no local symptoms in the surgery group vs. 44.8% in the non-RARP group (P = 0.014). Obstructive voiding with the need for medical intervention was present in 37.9% of patients who did not have robotic surgery and 6.8% had ureteric obstruction with 3.4% requiring JJ-stenting. Three months after CRP, 29.4% and 11.8% of patients suffered grade 1 and 2 complications, respectively. Robotic surgery was shown to be as safe in OMPC as in nonmetastatic disease with acceptable surgical morbidity and oncological outcomes. In Poelaert *et al.*<sup>[18]</sup>, there were no high-grade (> grade 2) complications. While 41.2% of patients suffered low-grade complications, outcomes appeared to be improved over the Heidenreich  $et al.^{[7]}$  open CRP series with a lower 39.1% complication rate, but with 13% of patients experiencing grade 3 complications. A recent randomized controlled trial of surgery plus best systemic therapy vs. best systematic therapy alone for men with OMPC has completed accrual in the UK (the TROMBONE trial) and is currently awaiting publication<sup>[25]</sup>.

### CONCLUSION

Reviewing the relevant literature, we find that RP and RARP in particular, appear to be feasible and safe for patients diagnosed with oligometastatic prostate cancer, providing oncological benefit for this growing population of patients with low volume metastasis. Future studies should address the selection of patients for potential multimodal therapeutic strategies.

### DECLARATIONS

### Acknowledgment

We thank Ms. Sima Rabinowitz for editorial assistance.

### Authors' contributions

Made substantial contributions to conception and design of the study and manuscript writing: Wagaskar VG, Barthe F

Manuscript reviewing and critical analysis: Sooriakumaran P, Martini A

Contributed to manuscript writing as well as provided administrative, technical, and material support: Tewari A

#### Availability of data and materials

Not applicable.

**Financial support and sponsorship** None.

#### **Conflicts of interest**

Dr. Tewari A has served as a site-PI on pharma/industry-sponsored clinical trials from Kite Pharma, Lumicell Inc, Dendreon, and Oncovir Inc. He has received research funding (grants) to his institution from DOD, NIH, Axogen, Intuitive Surgical, AMBFF, and other philanthropy. Dr. Tewari A has served as an unpaid consultant to Roivant Biosciences and advisor to Promaxo. He owns equity in Promaxo. Other authors declared that there are no conflicts of interest.

#### Ethical approval and consent to participate

Not applicable.

#### **Consent for publication**

Not applicable.

#### Copyright

© The Author(s) 2022.

#### REFERENCES

- 1. Khoo V. Is there another bite of the cherry? Eur Urol 2016;69:13-4. DOI PubMed
- Evangelista L, Briganti A, Fanti S, et al. New clinical indications for (18)F/(11)C-choline, new tracers for positron emission tomography and a promising hybrid device for prostate cancer staging: a systematic review of the literature. *Eur Urol* 2016;70:161-75. DOI PubMed
- 3. Ost P, Reynders D, Decaestecker K, et al. Surveillance or metastasis-directed therapy for oligometastatic prostate cancer recurrence: a prospective, randomized, multicenter phase II trial. *J Clin Oncol* 2018;36:446-53. DOI PubMed
- Gravis G, Boher JM, Chen YH, et al. Burden of metastatic castrate naive prostate cancer patients, to identify men more likely to benefit from early docetaxel: further analyses of CHAARTED and GETUG-AFU15 studies. *Eur Urol* 2018;73:847-55. DOI PubMed PMC
- 5. Parker CC, James ND, Brawley CD, et al. Radiotherapy to the primary tumour for newly diagnosed, metastatic prostate cancer (STAMPEDE): a randomised controlled phase 3 trial. *Lancet* 2018;392:2353-66. DOI PubMed PMC
- 6. Singh D, Yi WS, Brasacchio RA, et al. Is there a favorable subset of patients with prostate cancer who develop oligometastases? *Int J Radiat Oncol Biol Phys* 2004;58:3-10. DOI PubMed
- 7. Heidenreich A, Fossati N, Pfister D, et al. Cytoreductive radical prostatectomy in men with prostate cancer and skeletal metastases. *Eur Urol Oncol* 2018;1:46-53. DOI PubMed
- 8. Cornford P, Bellmunt J, Bolla M, et al. EAU-ESTRO-SIOG guidelines on prostate cancer. Part II: treatment of relapsing, metastatic, and castration-resistant prostate cancer. *Eur Urol* 2017;71:630-42. DOI PubMed
- 9. Mathieu R, Korn SM, Bensalah K, Kramer G, Shariat SF. Cytoreductive radical prostatectomy in metastatic prostate cancer: does it really make sense? *World J Urol* 2017;35:567-77. DOI PubMed
- Morrow M, Goldstein L. Surgery of the primary tumor in metastatic breast cancer: closing the barn door after the horse has bolted? J Clin Oncol 2006;24:2694-6. DOI PubMed
- 11. Sooriakumaran P, Karnes J, Stief C, et al. A Multi-institutional analysis of perioperative outcomes in 106 men who underwent radical prostatectomy for distant metastatic prostate cancer at presentation. *Eur Urol* 2016;69:788-94. DOI PubMed
- 12. Jang WS, Kim MS, Jeong WS, et al. Does robot-assisted radical prostatectomy benefit patients with prostate cancer and bone oligometastases? *BJU Int* 2018;121:225-31. DOI PubMed
- 13. Culp SH, Schellhammer PF, Williams MB. Might men diagnosed with metastatic prostate cancer benefit from definitive treatment of the primary tumor? *Eur Urol* 2014;65:1058-66. DOI PubMed
- 14. Gandaglia G, Fossati N, Stabile A, et al. Radical prostatectomy in men with oligometastatic prostate cancer: results of a singleinstitution series with long-term follow-up. *Eur Urol* 2017;72:289-92. DOI PubMed
- 15. Satkunasivam R, Kim AE, Desai M, et al. Radical prostatectomy or external beam radiation therapy vs no local therapy for survival benefit in metastatic prostate cancer: a SEER-Medicare analysis. *J Urol* 2015;194:378-85. DOI PubMed PMC
- 16. Gratzke C, Engel J, Stief CG. Role of radical prostatectomy in metastatic prostate cancer: data from the Munich Cancer Registry. *Eur Urol* 2014;66:602-3. DOI PubMed

- 17. Antwi S, Everson TM. Prognostic impact of definitive local therapy of the primary tumor in men with metastatic prostate cancer at diagnosis: a population-based, propensity score analysis. *Cancer Epidemiol* 2014;38:435-41. DOI PubMed
- 18. Poelaert F, Verbaeys C, Rappe B, et al. Cytoreductive prostatectomy for metastatic prostate cancer: first lessons learned from the multicentric prospective local treatment of metastatic prostate cancer (LoMP) trial. *Urology* 2017;106:146-52. DOI PubMed
- 19. Wagaskar VG, Mittal A, Sobotka S, et al. Hood technique for robotic radical prostatectomy-preserving periurethral anatomical structures in the space of Retzius and Sparing the pouch of Douglas, enabling early return of continence without compromising surgical margin rates. *Eur Urol* 2021;80:213-21. DOI PubMed
- 20. Saika T, Miura N, Fukumoto T, Yanagihara Y, Miyauchi Y, Kikugawa T. Role of robot-assisted radical prostatectomy in locally advanced prostate cancer. *Int J Urol* 2018;25:30-5. DOI PubMed
- 21. Tzelepi V, Efstathiou E, Wen S, et al. Persistent, biologically meaningful prostate cancer after 1 year of androgen ablation and docetaxel treatment. *J Clin Oncol* 2011;29:2574-81. DOI PubMed PMC
- 22. Shemshaki H, Al-Mamari SA, Geelani IA, Kumar S. Cytoreductive radical prostatectomy versus systemic therapy and radiation therapy in metastatic prostate cancer: a systematic review and meta-analysis. *Urologia* 2022;89:16-30. DOI PubMed
- 23. Preisser F, Mazzone E, Nazzani S, et al. Comparison of perioperative outcomes between cytoreductive radical prostatectomy and radical prostatectomy for nonmetastatic prostate cancer. *Eur Urol* 2018;74:693-6. DOI PubMed
- 24. Checcucci E, Amparore D, De Luca S, Autorino R, Fiori C, Porpiglia F. Precision prostate cancer surgery: an overview of new technologies and techniques. *Minerva Urol Nefrol* 2019;71:487-501. DOI PubMed
- 25. Sooriakumaran P. Testing radical prostatectomy in men with prostate cancer and oligometastases to the bone: a randomized controlled feasibility trial. *BJU Int* 2017;120:E8-E20. DOI PubMed