

Review

Open Access



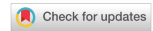

Is total arterial coronary artery bypass grafting the next step forward?

Justin Ren^{1,2} , Christopher Siderakis¹, Colin Royse^{1,3,4}, Bridget Hwang^{5,6}, Alistair Royse^{1,2,7,8}

¹Department of Surgery, University of Melbourne, Melbourne 3052, Australia.

²Department of Cardiothoracic Surgery, Royal Melbourne Hospital, Melbourne 3052, Australia.

³Department of Anesthesia, Royal Melbourne Hospital, Melbourne 3052, Australia.

⁴Outcomes Research Consortium, Cleveland Clinic, OH 44195, USA.

⁵Department of Cardiothoracic Surgery, Royal Prince Alfred Hospital, Sydney 2050, Australia.

⁶School of Medicine, University of New South Wales, Sydney 2052, Australia.

⁷Faculty of Medicine, RMIT University, Melbourne 3083, Australia.

⁸Department of Surgery, Universiti Kebangsaan Malaysia, Kuala Lumpur 56000, Malaysia.

Correspondence to: Prof. Alistair Royse, Department of Surgery, University of Melbourne, 300 Grattan St., Parkville, Melbourne 3052, Australia; Department of Cardiothoracic Surgery, Royal Melbourne Hospital, Melbourne 3052, Australia. E-mail: Alistair.Royse@gmail.com

How to cite this article: Ren J, Siderakis C, Royse C, Hwang B, Royse A. Is total arterial coronary artery bypass grafting the next step forward? *Vessel Plus* 2024;8:40. <https://dx.doi.org/10.20517/2574-1209.2024.47>

Received: 8 Oct 2024 **First Decision:** 4 Nov 2024 **Revised:** 26 Nov 2024 **Accepted:** 4 Dec 2024 **Published:** 20 Dec 2024

Academic Editor: Frank W. Sellke **Copy Editor:** Fangling Lan **Production Editor:** Fangling Lan

Abstract

Total arterial coronary artery bypass grafting (TAR) has emerged as a superior strategy in coronary revascularization due to its ability to enhance long-term graft patency and reduce postoperative adverse cardiac events compared to traditional saphenous vein graft (SVG)-based approaches. While coronary artery bypass grafting (CABG) remains the cornerstone for treating multivessel coronary artery disease, its historical reliance on SVG has been increasingly challenged by the recognized durability and superior clinical outcomes associated with arterial grafts, such as the internal mammary artery (IMA) and radial artery. This article highlights the advantages of TAR over both single arterial grafting (SAG) and multiple arterial grafting (MAG), emphasizing its potential to eliminate the long-term vulnerabilities associated with venous conduits. However, the adoption of TAR faces significant barriers, including perceived technical complexity, increased operative duration, and concerns over complications such as deep sternal wound infections, particularly when bilateral IMA grafts are used. In contrast, MAG represents a transitional approach that incorporates arterial grafts alongside SVG to mitigate these challenges, offering surgeons flexibility while advancing toward arterial revascularization. Despite growing evidence favoring TAR, its widespread implementation is limited by a lack of large-scale randomized trials and logistical challenges in training and execution. This article provides a balanced discussion of the benefits and



© The Author(s) 2024. **Open Access** This article is licensed under a Creative Commons Attribution 4.0 International License (<https://creativecommons.org/licenses/by/4.0/>), which permits unrestricted use, sharing, adaptation, distribution and reproduction in any medium or format, for any purpose, even commercially, as long as you give appropriate credit to the original author(s) and the source, provide a link to the Creative Commons license, and indicate if changes were made.



limitations of TAR, exploring its role in contemporary CABG practice and its potential to redefine coronary revascularization strategies.

Keywords: Coronary artery bypass grafting, total arterial revascularization, multiple arterial grafting, survival outcomes, radial artery, internal mammary artery, saphenous vein graft

THE EVOLUTION OF CORONARY REVASCULARIZATION

Coronary artery disease (CAD) remains the leading cause of death around the world^[1], characterized by atherosclerotic plaque formation and rupture, leading to eventual myocardial ischemia and infarction^[2]. Since 1990, deaths from acute myocardial infarction have fallen by 50%, owing to continued developments in percutaneous coronary intervention (PCI) and coronary artery bypass grafting (CABG) as primary interventions for CAD and acute coronary syndromes^[2]. Despite improvements in mortality risk, the prevalence of CAD will continue rising due to an aging population, demanding continued innovation and evolution in primary treatment modalities^[3].

Worldwide, CABG is the most frequently performed cardiac surgery procedure, with approximately 400,000 procedures completed annually in the United States^[4]. CABG has an extensive history, with the 1960s marking a “renaissance” period in its development. The first major successful procedure on a human was performed in 1960 by Robert Goetz with a right internal mammary artery (RIMA) to right coronary artery (RCA) graft in a male taxi driver. Russian surgeon Vasili Kolesov completed the first off-pump bypass surgery with a pedicled RIMA to RCA graft, and was later dubbed the “father of off-pump CABG”^[5]. New York surgeon George Green performed the first left internal mammary artery (LIMA) to left anterior descending artery (LAD) in 1968, which has remained the gold standard in modern practice^[6]. It was also at this time that Argentine surgeon Rene Geronimo Favaloro pioneered the end-to-side anastomosis with the saphenous vein graft (SVG), and used this technique in conjunction with bilateral or single internal mammary artery (IMA) grafting^[4]. By 1985, the propensity of SVG to develop accelerated atherosclerosis became readily apparent, compared to the IMA graft which showed ongoing disease-free patency^[7]. It was then reported by Loop *et al.* in 1986 that patients with LIMA grafts (with supplementary SVG) demonstrated significantly better survival, compared to patients who exclusively received SVG^[8]. The use of the radial artery (RA) conduit was first reported by Carpentier^[9] in 1972, but was quickly abandoned due to poor initial graft patency, though relevant evidence was not formally reported in literature. Inferior patient outcomes and accelerated atherosclerosis with the use of SVG prompted the revival of the RA conduit by Acar^[10] in 1992, with promising graft patency results, which have been replicated by other centers into the 21st century^[11-16]. RA grafting reduces the risks of myocardial infarction, all-cause mortality, and repeat revascularization compared to SVG^[17-20]. Despite this development, approximately 95% of CABG procedures worldwide continue to supplement LIMA-LAD grafts with the use of the SVG in circumflex (Cx) and RCA territories^[20,21]. The gastroepiploic artery (GEA) is an additional arterial conduit first used in 1973^[4], which has also since demonstrated patency rates superior to SVG^[22-24]. However, it is rarely used outside of Asia in conventional practice^[4]. Recently, robotically assisted CABG procedures have occurred with increasing frequency, potentially carving the landscape of the future practice of cardiothoracic surgery. However, procedures of this nature currently only account for less than 1% of CABG performed in the U.S.^[25], owing to the challenges of surgeon training, longer operative duration, and greater cost of delivery^[26].

Since the first successful LIMA-LAD graft by surgeon George Green in 1968^[6], this configuration has remained the “gold standard”, described as the most important primary coronary graft^[27]. Since CABG is recommended over PCI in patients with multivessel or anatomically complex CAD^[28], a supplementary

conduit is often required to revascularize the other non-LAD targets^[28,29]. The selection of additional conduits has remained a controversial topic among cardiothoracic surgeons from different continents^[20]. The use of supplementary SVG has remained prevalent since its introduction by Favaloro^[4], constituting up to 80% of conventional CABG practice^[30], making it the most frequently used conduit worldwide^[20]. The use of bilateral internal mammary artery (BIMA) conduits as a method of exclusive use of arterial grafts, referred to as total arterial revascularization (TAR), has demonstrated superior patency and survival compared to non-TAR, but this approach is often avoided due to deep sternal wound infections (DSWI) associated with IMA harvestings^[1,31]. This complication has, in part, resulted in the extensive use of the RA conduit in most TAR approaches to grafting^[1], commonly reported in centers outside North America. The 15-year outcomes of the radial artery patency and clinical outcomes trial (RAPCO) demonstrated that the RA as a second choice conduit was associated with superior patency, survival, and reduced major adverse cardiovascular events (MACE), compared with RIMA and SVG^[32]. These improved long-term outcomes have led to the American Heart Association's (AHA) recommendation that the RA should be used as a secondary conduit over both RIMA and SVG^[33]. While this is an encouraging development, our institutional experience suggests that the RA conduit is equivalent to any IMA graft and should therefore be considered alongside the LIMA in conduit selection, rather than exclusively as a secondary option. From our data, we observed equivalent patency and perfect patency between these conduits^[15,34], with both displaying preserved perfect patency status and resistance to the development of atherosclerosis from our observations with serial angiography^[16]. Few other studies have directly compared RA with IMA grafts, leaving a potential evidence gap.

CABG OR PCI

The primary objective in treating CAD is to restore or improve perfusion to ischemic or undersupplied myocardial tissue^[35]. PCI achieves this through angioplasty to dilate the site of primary stenosis within a native coronary artery, subsequently maintaining vessel patency with the deployment of a drug-eluting stent^[3,35]. However, PCI is inherently limited to addressing the localized “site of disease”, a strategy often referred to as a “spot intervention”^[36]. By contrast, CABG offers a distinct revascularization approach, where grafts are placed distal to the stenotic or occluded coronary segment, thereby creating an alternative route for myocardial blood supply that circumvents areas of diffuse coronary pathology^[1].

In patients undergoing PCI, complications such as in-stent restenosis remain prevalent and are a leading cause of recurrent myocardial infarction and increased mortality, risks that are notably reduced in patients receiving CABG^[1,3,35,36]. The long-term success of CABG is primarily dependent on the patency of the grafts distal to the diseased segment, which are unaffected by the progression of proximal native coronary artery disease^[35]. This fundamental difference in the mechanisms of revascularization is reflected in clinical outcomes, as demonstrated by several randomized controlled trials (RCTs). For instance, the 5-year SYNTAX trial revealed that PCI was associated with a higher incidence of myocardial infarction, all-cause mortality, and major adverse cardiac and cerebrovascular events (MACCE) compared to CABG^[37]. Similarly, the FREEDOM trial showed that in patients with diabetes and multivessel disease, CABG significantly reduced mortality and myocardial infarction rates at 5 years post-intervention^[38]. Furthermore, a recent meta-analysis of 11 RCTs comparing PCI and CABG at 5-year follow-up found higher incidences of all-cause mortality, myocardial infarction, and repeat revascularization in the PCI cohort^[39]. It is worth noting that saphenous vein grafts have a pronounced tendency to develop aggressive atherosclerosis in the proximal coronary artery, often leading to chronic total occlusion of the native vessel. This complication can pose considerable challenges for subsequent PCI revascularizations in the event of a graft failure^[40].

Given these findings, current guidelines from the American Heart Association (AHA) recommend CABG over PCI for the majority of patients with chronic CAD, particularly those with significant left main disease, high anatomical complexity, or multivessel disease, as CABG provides more substantial survival benefits^[33]. This recommendation is especially relevant in diabetic patients with complex CAD, as CABG minimizes the risks of mortality and the need for repeat revascularization. PCI is generally relevant for patients who are poor surgical candidates or diabetic patients with less complex CAD to reduce postoperative recovery time.

SHIFT TOWARD ARTERIAL REVASCULARIZATION

The conventional CABG configuration utilized in 95% of procedures globally is single arterial grafting (SAG), which relies on the SVG as supplementary conduits alongside the LIMA to the LAD. However, the growing body of evidence has prompted a paradigm shift toward favoring the increased use of arterial grafts. The recognized durability of arterial grafts, in contrast to the atherosclerotic susceptibility of SVGs, which are associated with a high rate of late graft occlusion and, therefore, adverse clinical outcomes, has promoted this change^[19,41]. A systematic review of individual patient-level data from six randomized trials reported a 56% relative reduction in graft occlusion rates in RA compared against SVG (hazard ratio [HR], 0.44; 95% confidence interval [CI], 0.28 to 0.70; $P < 0.001$). The superior long-term patency translated into a significantly reduced risk of death, myocardial infarction, and repeated revascularization (HR 0.67; 95%CI: 0.49-0.90; $P = 0.01$)^[42]. Similar improvement in long-term patency and clinical outcomes has also been observed in internal mammary artery conduits compared to SVG with 10-year follow-ups^[15,43].

As a result, conduit selection in CABG has evolved, with the primary goal of either completely avoiding or reducing the use of SVG from routine practice by using more arterial grafts^[1,44]. The current trend in the surgical community favors the latter option, which increases the frequency of arterial graft use with or without concomitant SVG^[1,4,41], a practice referred to as multiple arterial grafting (MAG). This differs from TAR, which exclusively uses arterial grafts, completely omitting SVGs^[45].

TAR: A PURSUIT OF OPTIMAL LONG-TERM REVASCULARIZATION

TAR, a technique aimed at achieving complete arterial revascularization, has garnered attention for its potential to deliver superior long-term graft longevity, offering an alternative approach to challenge conventional CABG practices. Our multinational retrospective analysis of 127,565 risk-adjusted patients revealed a significant reduction in all-cause mortality associated with TAR compared to non-TAR (HR 0.78; 95%CI: 0.72-0.85; $P < 0.001$). A Bayesian meta-analysis confirmed these findings by indicating a 99.9% probability that TAR is the superior grafting strategy^[21]. Similarly, a comparison conducted by Rocha *et al.* demonstrated that compared to vein-graft-dependent operations, TAR was associated with improved long-term freedom from major adverse cardiac and cerebrovascular events (HR 0.78; 95%CI: 0.68-0.89), further supporting its clinical benefits^[46]. The consistently observed survival difference is likely attributed to the complete avoidance of the problematic venous conduit, positioning TAR as an optimal long-term solution when technically feasible based on the patient's specific clinical circumstances. The recently launched Total Arterial (TA) Trial in Australia is a multicenter, randomized controlled trial designed to address the comparative outcomes of isolated TAR vs. non-TAR procedures. The trial aims to enroll 1,000 patients across 17 sites. To ensure generalizability, all aspects of intraoperative, perioperative, and postoperative management will follow the usual practices of the treating team, with the exception of the randomized treatment allocation. The primary endpoint of the trial is the number of perfectly patent grafts at 24 months, assessed using CT coronary angiography (CTCA). Secondary endpoints include CTCA at three months to evaluate the impact of competitive flow, clinical outcomes such as major adverse cardiac events (MACE), all-cause mortality, postoperative quality of recovery as measured by the postoperative Quality of Recovery Scale (PostopQRS), and a comprehensive health economics analysis to assess cost-effectiveness. This study

is expected to provide robust evidence that may significantly impact existing clinical guidelines, ensuring that treatment protocols are grounded in the most reliable and current data^[47].

Despite the growing body of positive evidence, broader adoption of TAR has encountered several challenges: (1) the perceived technical difficulties associated with arterial graft harvesting and revascularization; (2) concerns about increased postoperative complications, such as sternal wound infections, particularly when bilateral internal mammary arteries are utilized; (3) the perceived longer operation times; (4) the absence of a large-scale prospective randomized trial to provide definitive, unbiased evidence; and (5) a lack of financial incentives for surgeons, given the perception of longer and more complex operations. These limitations are perceived to be more pronounced in TAR than for MAG techniques, therefore restricting its global implementation. MAG, on the other hand, may serve as a transitional approach, balancing innovation with the learning curve of surgical execution, by offering the flexibility to incorporate SVG for surgeons who may not yet have complete confidence in performing full arterial grafting. TAR is a strategy to eliminate SVG - the conduit known to predictably fail - and its attainment is not dependent on the number of grafts, but rather, the number of venous grafts being zero.

MAG: A TECHNIQUE OF TRANSITION

While TAR advocates for an all-arterial approach, MAG represents a transitional alternative, allowing surgeons to combine multiple arterial conduits with the selective use of SVG if needed. This approach is especially relevant to surgeons who are unfamiliar with using more than one arterial graft. Recent data from the Society of Thoracic Surgeons Adult Cardiac Surgery Database shows a steady rise in MAG usage over the past several years, with the frequency of MAG increasing from 14.3% in 2020 to 15.9% in 2021^[41] largely driven by accumulating evidence from MAG *vs.* SAG comparisons, which consistently favor the use of additional arterial conduits due to their superior long-term patency compared to vein grafts. A propensity-matched investigation from British Columbia documented that MAG substantially reduced the risk of mortality (HR 0.79; 95%CI: 0.72-0.87) and myocardial infarction (HR 0.63; 95%CI: 0.47-0.85) in comparison to SAG at 15 years postoperatively^[48]. Another analysis conducted by Locker *et al.* involving 8,622 patients with multivessel disease also reported a 35% improvement in survival after 15 years of follow-up^[49]. These clinical benefits have also been observed in female, diabetic, and elderly patients^[50-52] with more complex coronary disease profiles, underscoring the important function of MAG in a diverse range of patient populations. The ROMA trial is expected to provide definitive evidence on whether multiple arterial revascularization offers significant clinical advantages over single arterial grafting^[53].

THE COMPETING STRATEGIES OF MAG AND TAR

Despite a growing trend toward MAG, approximately 95% of patients globally continue to receive ≥ 1 SVG in standard CABG procedures^[21]. While MAG is gaining wider recognition, MAG still relies on the use of SVG, which can be considered a “ticking time bomb” for patients with a propensity to develop late atherosclerotic occlusions. These occlusions may unpredictably result in severe cardiac complications and the need for repeat revascularization.

Our recent retrospective observational cohort study demonstrated a significant reduction in late mortality (HR 0.85; 95%CI: 0.80-0.91; $P < 0.001$) among patients receiving TAR compared to those undergoing MAG that included the use of SVG^[1]. Notably, the survival benefit associated with MAG diminished when the analysis accounted for the inclusion of SVGs, indicating that the presence of venous grafts substantially limits the advantages of MAG. A meta-analytic investigation by Yanagawa *et al.* further confirmed a significant reduction in all-cause mortality with TAR compared to MAG, based on matched observational studies^[54]. The Arterial Revascularisation Trial^[55] remains the largest multicenter unblinded RCT in this

field, enrolling 3,102 patients who were assigned to either bilateral or single IMA grafting. The primary intention-to-treat analysis found no difference in all-cause mortality at the 10-year follow-up, likely influenced by the high crossover rate (16.4%) and the use of supplementary SVGs in both groups. A subsequent post hoc comparison of MAG and TAR vs. SAG demonstrated improved survival with both techniques, though TAR appeared to offer even greater advantages, further emphasizing the potential benefits of entirely avoiding venous conduits^[56]. It is important to recognize that the conclusions drawn from observational or post-hoc studies are limited by selection bias, residual confounding, and the absence of randomization. These factors may influence the observed advantages of TAR over MAG and highlight the need for a cautious interpretation of the findings.

Approximately 95% of patients worldwide continue to receive at least one SVG in standard CABG practice, underscoring the significant work still needed to advance the shift toward arterial-based revascularization strategies. Although the adoption of MAG is steadily increasing, the persistent reliance on SVG highlights the ongoing need to optimize graft selection and further refine surgical techniques^[21].

CONCLUSION

The evolution of coronary revascularization from its inception to contemporary practice underscores significant advancements and ongoing challenges in managing CAD. While PCI has seen remarkable innovations, such as drug-eluting stents, its limitations in addressing diffuse coronary pathology highlight the enduring relevance of CABG. The historical and current reliance on saphenous vein grafts in CABG, despite their known long-term vulnerabilities, stresses the necessity of advancing arterial grafting techniques. Total arterial and multiple arterial revascularization techniques have emerged as superior strategies due to their enhanced patency and survival benefits, demonstrating particularly promising outcomes in diverse patient populations. However, the widespread adoption of TAR is hindered by technical challenges and the risk of complications like deep sternal wound infections, which are less prevalent in MAG, making it a practical interim strategy. Future research should focus on conducting large-scale prospective randomized trials to solidify the evidence base, providing clear guidelines for conduit selection that could shift global practice toward exclusive arterial revascularization.

DECLARATIONS

Author's contribution

Conceptualization, manuscript writing, manuscript review: Ren J

Manuscript writing: Siderakis C

Conceptualization, supervision, manuscript review: Royse C

Manuscript writing: Hwang B

Conceptualization, supervision, manuscript writing, manuscript review: Royse A

Availability of data and materials

Not applicable.

Financial support and sponsorship

None.

Conflicts of interest

Royse A is an Editorial Board member of the journal *Vessel Plus* and also serves as a Guest Editor for the Special Issue Advances in Total Arterial Coronary Bypass Surgery. Royse A was not involved in any steps of the editorial process, including reviewers' selection, manuscript handling, and decision making, while the other authors have declared that they have no conflicts of interest.

Ethical approval and consent to participate

Not applicable.

Consent for publication

Not applicable.

Copyright

© The Author(s) 2024.

REFERENCES

1. Ren J, Royse C, Royse A. Late clinical outcomes of total arterial revascularization or multiple arterial grafting compared to conventional single arterial with saphenous vein grafting for coronary surgery. *J Clin Med* 2023;12:2516. DOI
2. Shao C, Wang J, Tian J, Tang YD. Coronary artery disease: from mechanism to clinical practice. *Adv Exp Med Biol* 2020;1177:1-36. DOI
3. Canfield J, Totary-Jain H. 40 years of percutaneous coronary intervention: history and future directions. *J Pers Med* 2018;8:33. DOI PubMed PMC
4. Ghandakly EC, Iacona GM, Bakaeen FG. Coronary artery surgery: past, present, and future. *Rambam Maimonides Med J* 2024;15:e0001. DOI PubMed PMC
5. Olearchyk AS, Vasilii I, Kolesov: a pioneer of coronary revascularization by internal mammary-coronary artery grafting. *J Thorac Cardiovasc Surg* 1988;96:13-8. DOI
6. Melly L, Torregrossa G, Lee T, Jansens JL, Puskas JD. Fifty years of coronary artery bypass grafting. *J Thorac Dis* 2018;10:1960-7. DOI PubMed PMC
7. Lytle BW, Loop FD, Cosgrove DM, Ratliff NB, Easley K, Taylor PC. Long-term (5 to 12 years) serial studies of internal mammary artery and saphenous vein coronary bypass grafts. *J Thorac Cardiovasc Surg* 1985;89:248-58. DOI PubMed
8. Loop FD, Lytle BW, Cosgrove DM, et al. Influence of the internal-mammary-artery graft on 10-year survival and other cardiac events. *N Engl J Med* 1986;314:1-6. DOI
9. Carpentier A, Guermontprez JL, Deloche A, Frechette C, DuBost C. The aorta-to-coronary radial artery bypass graft. A technique avoiding pathological changes in grafts. *Ann Thorac Surg* 1973;16:111-21. DOI
10. Acar C, Jebara VA, Portoghesi M, et al. Revival of the radial artery for coronary artery bypass grafting. *Ann Thorac Surg* 1992;54:652-60. DOI
11. Achouh P, Isselmou KO, Boutekadjirt R, et al. Reappraisal of a 20-year experience with the radial artery as a conduit for coronary bypass grafting. *Eur J Cardiothorac Surg* 2012;41:87-92. DOI PubMed PMC
12. Kim KB, Cho KR, Jeong DS. Midterm angiographic follow-up after off-pump coronary artery bypass: serial comparison using early, 1-year, and 5-year postoperative angiograms. *J Thorac Cardiovasc Surg* 2008;135:300-7. DOI PubMed
13. Possati G, Gaudino M, Prati F, et al. Long-term results of the radial artery used for myocardial revascularization. *Circulation* 2003;108:1350-4. DOI
14. Gaudino M, Tondi P, Benedetto U, et al. Radial artery as a coronary artery bypass conduit: 20-year results. *J Am Coll Cardiol* 2016;68:603-10. DOI
15. Ren J, Royse C, Siderakis C, Srivastav N, Royse A. Long-term observational angiographic patency and perfect patency of radial artery compared with saphenous vein or internal mammary artery in coronary bypass surgery. *J Thorac Cardiovasc Surg* 2024;167:1293-302. e4. DOI
16. Siderakis C, Royse C, Ren J, et al. From a position of known angiographic perfect patency: what happens next? *Heart Lung Circ* 2024;33:890-7. DOI
17. Virk HUH, Lakhter V, Ahmed M, O'Murchu B, Chatterjee S. Radial artery versus saphenous vein grafts in coronary artery bypass surgery: a literature review. *Curr Cardiol Rep* 2019;21:36. DOI PubMed
18. Gaudino M, Benedetto U, Fremes S, et al. Association of radial artery graft vs saphenous vein graft with long-term cardiovascular outcomes among patients undergoing coronary artery bypass grafting: a systematic review and meta-analysis. *JAMA* 2020;324:179-87. DOI PubMed PMC
19. Ren J, Tian DH, Gaudino M, et al. Survival benefit of multiple arterial revascularization with and without supplementary saphenous vein graft. *J Am Heart Assoc* 2023;12:e031986. DOI PubMed PMC
20. Royse A, Pawanis Z, Canty D, et al. The effect on survival from the use of a saphenous vein graft during coronary bypass surgery: a large cohort study. *Eur J Cardiothorac Surg* 2018;54:1093-100. DOI
21. Royse A, Ren J, Royse C, et al. Coronary artery bypass surgery without saphenous vein grafting: JACC review topic of the week. *J Am Coll Cardiol* 2022;80:1833-43. DOI
22. Yamamoto T, Mutsuga M, Matsuura A, et al. Long-term outcome 10 years after free gastroepiploic artery graft for coronary artery bypass surgery. *Ann Thorac Surg* 2021;112:1447-52. DOI
23. Suma H. The right gastroepiploic artery graft for coronary artery bypass grafting: a 30-year experience. *Korean J Thorac Cardiovasc*

- Surg* 2016;49:225-31. DOI PubMed PMC
24. Suzuki T, Asai T, Nota H, et al. Early and long-term patency of in situ skeletonized gastroepiploic artery after off-pump coronary artery bypass graft surgery. *Ann Thorac Surg* 2013;96:90-5. DOI
 25. Gaudino M, Bakaeen F, Davierwala P, et al. New strategies for surgical myocardial revascularization. *Circulation* 2018;138:2160-8. DOI
 26. Dimeling G, Bakaeen L, Khatri J, Bakaeen FG. CABG: when, why, and how? *Cleve Clin J Med* 2021;88:295-303. DOI PubMed
 27. Karthik S, Fabri BM. Left internal mammary artery usage in coronary artery bypass grafting: a measure of quality control. *Ann R Coll Surg Engl* 2006;88:367-9. DOI PubMed PMC
 28. Wendler O, Hennen B, Demertzis S, et al. Complete arterial revascularization in multivessel coronary artery disease with 2 conduits (skeletonized grafts and T grafts). *Circulation* 2000;102:III79-83. DOI
 29. Doenst T, Thiele H, Haasenritter J, Wahlers T, Massberg S, Haverich A. The treatment of coronary artery disease: current status six decades after the first bypass operation. *Dtsch Arztebl Int* 2022;119:716-23. DOI PubMed PMC
 30. Klima U, Elsebay AA, Gantri MR, Bangardt J, Miller G, Emery RW. Computerized tomographic angiography in patients having eSVS Mesh® supported coronary saphenous vein grafts: intermediate term results. *J Cardiothorac Surg* 2014;9:126. DOI PubMed PMC
 31. Gaudino M, Lorusso R, Rahouma M, et al. Radial artery versus right internal thoracic artery versus saphenous vein as the second conduit for coronary artery bypass surgery: a network meta-analysis of clinical outcomes. *J Am Heart Assoc* 2019;8:e010839. DOI PubMed PMC
 32. Hamilton GW, Raman J, Moten S, et al. Radial artery vs. internal thoracic artery or saphenous vein grafts: 15-year results of the RAPCO trials. *Eur Heart J* 2023;44:2406-8. DOI PubMed
 33. Lawton JS, Tamis-Holland JE, Bangalore S, et al. 2021 ACC/AHA/SCAI guideline for coronary artery revascularization: a report of the American college of cardiology/American heart association joint committee on clinical practice guidelines. *Circulation* 2022;145:e18-114. DOI
 34. Royse A, Pamment W, Pawanis Z, et al. Patency of conduits in patients who received internal mammary artery, radial artery and saphenous vein grafts. *BMC Cardiovasc Disord* 2020;20:148. DOI PubMed PMC
 35. Doenst T, Haverich A, Serruys P, et al. PCI and CABG for treating stable coronary artery disease: JACC review topic of the week. *J Am Coll Cardiol* 2019;73:964-76. DOI
 36. Taggart DP. Percutaneous coronary interventions versus coronary artery bypass graft surgery in coronary artery disease. *Vascul Pharmacol* 2024;155:107367. DOI PubMed
 37. Mohr FW, Morice MC, Kappetein AP, et al. Coronary artery bypass graft surgery versus percutaneous coronary intervention in patients with three-vessel disease and left main coronary disease: 5-year follow-up of the randomised, clinical SYNTAX trial. *Lancet* 2013;381:629-38. DOI
 38. Farkouh ME, Domanski M, Sleeper LA, et al. Strategies for multivessel revascularization in patients with diabetes. *N Engl J Med* 2012;367:2375-84. DOI
 39. Formica F, Galligani A, Tuttolomondo D, et al. Long-term outcomes comparison between surgical and percutaneous coronary revascularization in patients with multivessel coronary disease or left main disease: a systematic review and study level meta-analysis of randomized trials. *Curr Probl Cardiol* 2023;48:101699. DOI
 40. Back L, Ladwiniec A. Saphenous vein graft failure: current challenges and a review of the contemporary percutaneous options for management. *J Clin Med* 2023;12:7118. DOI PubMed PMC
 41. Wyler von Ballmoos MC, Kaneko T, Iribarne A, et al. The society of thoracic surgeons adult cardiac surgery database: 2023 update on procedure data and research. *Ann Thorac Surg* 2024;117:260-70. DOI
 42. Gaudino M, Benedetto U, Fremes S, et al. Radial-artery or saphenous-vein grafts in coronary-artery bypass surgery. *N Engl J Med* 2018;378:2069-77. DOI
 43. Zeff RH, Kongtahworn C, Iannone LA, et al. Internal mammary artery versus saphenous vein graft to the left anterior descending coronary artery: prospective randomized study with 10-year follow-up. *Ann Thorac Surg* 1988;45:533-6. DOI
 44. Virani SS, Newby LK, Arnold SV, et al. 2023 AHA/ACC/ACCP/ASPC/NLA/PCNA guideline for the management of patients with chronic coronary disease: a report of the American heart association/American college of cardiology joint committee on clinical practice guidelines. *Circulation* 2023;148:e9-e119. DOI
 45. Ren J, Bowyer A, Tian DH, et al. Sex differences in long-term survival after total arterial coronary artery bypass grafting. *Eur J Cardiothorac Surg* 2024;65:ezae106. DOI
 46. Rocha RV, Tam DY, Karkhanis R, et al. Long-term outcomes associated with total arterial revascularization vs non-total arterial revascularization. *JAMA Cardiol* 2020;5:507-14. DOI PubMed PMC
 47. Royse A, Bowyer A, Ren J, Bellomo R, Royse C. The TA trial (total arterial) in Australia. *Heart Lung Circ* 2023;32:S325. DOI
 48. Pu A, Ding L, Shin J, et al. Long-term outcomes of multiple arterial coronary artery bypass grafting: a population-based study of patients in British Columbia, Canada. *JAMA Cardiol* 2017;2:1187-96. DOI PubMed PMC
 49. Locker C, Schaff HV, Dearani JA, et al. Multiple arterial grafts improve late survival of patients undergoing coronary artery bypass graft surgery: analysis of 8622 patients with multivessel disease. *Circulation* 2012;126:1023-30. DOI
 50. Ren J, Royse C, Srivastav N, Lu O, Royse A. Long-term survival of multiple versus single arterial coronary bypass grafting in elderly patients. *J Clin Med* 2023;12:2594. DOI PubMed PMC
 51. Ren J, Royse C, Tian DH, Gupta A, Royse A. Survival of multiple arterial grafting in diabetic populations: a 20-year national

- experience. *Eur J Cardiothorac Surg* 2023;63:ezad091. DOI PubMed PMC
52. Ren J, Bowyer A, Tian DH, Royse C, El-Ansary D, Royse A. Multiple arterial vs. single arterial coronary artery bypass grafting: sex-related differences in outcomes. *Eur Heart J* 2024;45:2536-44. DOI PubMed
53. Gaudino M, Alexander JH, Bakaeen FG, et al. Randomized comparison of the clinical outcome of single versus multiple arterial grafts: the ROMA trial-rationale and study protocol. *Eur J Cardiothorac Surg* 2017;52:1031-40. DOI
54. Yanagawa B, Verma S, Mazine A, et al. Impact of total arterial revascularization on long term survival: a systematic review and meta-analysis of 130,305 patients. *Int J Cardiol* 2017;233:29-36. DOI
55. Taggart DP, Benedetto U, Gerry S, et al. Bilateral versus single internal-thoracic-artery grafts at 10 years. *N Engl J Med* 2019;380:437-46. DOI
56. Taggart DP, Gaudino MF, Gerry S, et al. Effect of total arterial grafting in the Arterial Revascularization Trial. *J Thorac Cardiovasc Surg* 2022;163:1002-9.e6. DOI