# Review

Plastic and Aesthetic Research

Open Access
Check for updates

# Immediate lymphatic reconstruction for the prevention of breast cancer-related lymphedema: an experience highlighting the importance of lymphatic anatomy

# Rosie Friedman, Jacquelyn R. Kinney, Aneesh Bahadur, Dhruv Singhal

Division of Plastic and Reconstructive Surgery, Department of Surgery, Beth Israel Deaconess Medical Center, Harvard Medical School, Boston, MA 02215, USA.

**Correspondence to:** Dr. Dhruv Singhal, Division of Plastic and Reconstructive Surgery, Beth Israel Deaconess Medical Center, Harvard Medical School, 110 Francis St, Suite 5A, Boston, MA 02215, USA. E-mail: dsinghal@bidmc.harvard.edu

**How to cite this article:** Friedman R, Kinney JR, Bahadur A, Singhal D. Immediate lymphatic reconstruction for the prevention of breast cancer-related lymphedema: an experience highlighting the importance of lymphatic anatomy. *Plast Aesthet Res* 2023;10:23. https://dx.doi.org/10.20517/2347-9264.2022.100

Received: 1 Sep 2022 First Decision: 23 Feb 2023 Revised: 21 Apr 2023 Accepted: 18 May 2023 Published: 23 May 2023

Academic Editors: Xiao Long, Edward Chang Copy Editor: Yanbing Bai Production Editor: Yanbing Bai

# Abstract

Immediate lymphatic reconstruction (ILR) has become increasingly utilized for the prevention of breast cancerrelated lymphedema (BCRL). A growing body of evidence has demonstrated the long-term efficacy of ILR in reducing the rate of BCRL. While certain risk factors for BCRL are well-recognized, such as axillary lymph node dissection, regional lymph node radiation, and elevated body mass index, other potential risk factors such as age and taxane-based chemotherapeutics remain under discussion. Our experience with ILR has highlighted an additional potential risk factor for BCRL. Lymphatic anatomy, specifically compensatory lymphatic channels that bypass the axilla, may play a largely underrecognized role in determining which patients will develop BCRL after ILR. Foundational anatomic knowledge has primarily been based on cadaveric studies that predate the twentieth century. Modern approaches to lymphatic anatomical mapping using indocyanine green lymphography have helped to elucidate baseline lymphatic anatomy and compensatory channels, and certain variations within these channels may act as anatomic risk factors. Therefore, the purpose of this review was to highlight ways in which variations in lymphatic anatomy can inform the application and improve the accessibility of this procedure. As ILR continues to advance and evolve, anatomical mapping of the lymphatic system is valuable to both the patient and lymphatic microsurgeon and is a critical area of future study.



© The Author(s) 2023. **Open Access** This article is licensed under a Creative Commons Attribution 4.0 International License (https://creativecommons.org/licenses/by/4.0/), which permits unrestricted use, sharing, adaptation, distribution and reproduction in any medium or format, for any purpose, even commercially, as

long as you give appropriate credit to the original author(s) and the source, provide a link to the Creative Commons license, and indicate if changes were made.





Keywords: Lymphatic anatomy, immediate lymphatic reconstruction, lymphedema

#### INTRODUCTION

A significant survivorship issue following breast cancer treatment is breast cancer-related lymphedema (BCRL). BCRL arises due to the accumulation of lymphatic fluid in the upper extremity as a result of damage to the lymphatic system during axillary lymph node dissection (ALND)<sup>[1]</sup>. The fluid accumulation can result in disfiguring edema, erythema, pain, tightness, heaviness, and diminished function of the affected extremity<sup>[2,3]</sup>. If left untreated, BCRL is typically progressive and can be complicated by life-threatening infections. In addition to distressing physical symptoms, patients may face psychosocial burdens secondary to BCRL<sup>[4,5,6]</sup>. Additionally, patients with BCRL face considerable out-of-pocket costs irrespective of treatment modality<sup>[7,8]</sup>.

The incidence of BCRL following axillary lymph node dissection is reported to be between 21% to 34%<sup>[9-14]</sup>. Variation in reported incidence may be due to the lack of standardization in methods of assessment and diagnostic criteria. Notably, the incidence of lymphedema is disproportionately higher among Black and Hispanic patient populations, highlighting a healthcare disparity among breast cancer survivors<sup>[15]</sup>. Breast cancer mortality rates have declined due to advancements in diagnostic modalities and clinical management<sup>[16]</sup>. Therefore, the rates of BCRL can be expected to increase in the coming decades and there remains an unmet need for physicians and researchers dedicated to the prevention and treatment of this disease<sup>[17]</sup>.

The pathophysiology of BCRL occurs through three stages: fluid accumulation, fibrosis, and fatty tissue deposition. In the initial stages, interstitial fluid stasis takes place and proliferation of inflammatory cells  $ensues^{[18]}$ . This inflammatory response leads to lymphatic vessel deterioration, fibrosis, and inhibition of lymphangiogenesis<sup>[19-22]</sup>. Lastly, subcutaneous adipose tissue is deposited<sup>[23,24]</sup>. Notably, multiple genes have been implicated in the development of BCRL, including *HGF* and *GJC2* genes<sup>[25-28]</sup>. This knowledge has been utilized clinically by recommending genetic testing for patients for earlier detection of lymphedema, though further research is warranted<sup>[29]</sup>.

As the underlying inciting event of BCRL development is the disruption of lymphatic vessels during oncologic surgery, our team has focused on the operative prevention of BCRL. The purpose of this review is to highlight ways in which variations in lymphatic anatomy can inform the application and improve the accessibility of the surgical prevention of lymphedema. In order to adequately discuss surgical prevention, it is important to first understand identifiable preoperative risk factors.

# **RISK FACTORS FOR DEVELOPING BCRL**

The single greatest risk factor is ALND. Patients who undergo ALND are at a substantially higher risk of developing BCRL, with a relative risk of 3.47 in comparison to those who do not require ALND for oncologic treatment<sup>[11,30,31]</sup>. Findings from Yusof *et al.* determined that ten or more excised lymph nodes was associated with a three-fold increased risk of BCRL, due to more extensive damage to the lymphatic vessels<sup>[32]</sup>. Furthermore, patients with a larger burden of oncologic disease within the lymph nodes may be at higher risk of BCRL development, as the invasion of cancer cells within the lymph nodes may overcrowd and disrupt normal lymphatic architecture, thereby impairing lymphatic flow<sup>[30,33]</sup>.

Regional lymph node radiation (RLNR) substantially increases a patient's risk of BCRL in a delayed manner, as it can take months or years for radiation-related fibrosis to develop<sup>[34,35]</sup>. The development of fibrosis within the lymph node can compress and distort the lymphatic tissue, resulting in increased fluid accumulation in the distal lymphatics<sup>[36,37]</sup>. RLNR targeted at supraclavicular or axillary lymph nodes presents the greatest risk of BCRL, whereas the risk after chest wall radiotherapy appears to be lower<sup>[37]</sup>.

Body mass index (BMI) is recognized as the primary modifiable risk factor linked to the development of BCRL<sup>[30,38-40]</sup>. A higher BMI has been positively correlated with the development of BCRL, with obese patients having a greater risk of developing lymphedema compared to those who are overweight or within the normal range<sup>[39]</sup>. This correlation may be explained by underlying biochemical changes to the lymphatic system in patients with higher BMI, including inflammatory processes and direct injury to lymphatic endothelial cells, which likely induce baseline lymphatic disruption<sup>[41]</sup>.

There are other important risk factors that remain controversial. Multiple studies have reported an association between taxane-based chemotherapeutic administration and BCRL development<sup>[42-46]</sup>, while other studies have not supported this finding<sup>[47]</sup>. Cariati *et al.* demonstrated that the use of adjuvant taxane-based chemotherapy conferred a threefold increase in the risk of BCRL development<sup>[45]</sup>. In a large prospective study, Swaroop *et al.* noted that adjuvant docetaxol increased the risk of mild swelling though taxane-based chemotherapy was not a risk factor for BCRL development<sup>[47]</sup>. Fewer studies have focused on examining the effects of neoadjuvant taxane-based chemotherapy on the development of BCRL<sup>[48-50]</sup>. Johnson *et al.* demonstrated that patients who received neoadjuvant taxane-based chemotherapy had a reduction in lymphatic contractile function and demonstrated a possible association with the presence of peripheral neuropathy in those who received neoadjuvant taxane-based chemotherapy<sup>[48]</sup>.

Multiple prior studies have noted an association between increasing age and BCRL<sup>[51-53]</sup>. Shang *et al.* demonstrated that aging results in loss of muscle cells, impairment of lymphatic contractile function, and increased production of inflammatory cytokines<sup>[54]</sup>. However, other studies offer contradictory findings, with some reporting that the incidence of BCRL is higher in younger women<sup>[55-57]</sup>.

There is uncertainty as to how factors pertaining to oncologic breast surgery, such as the extent of breast surgery and reconstruction, may modify individual risk of BCRL. A previous investigation reported that modified radical mastectomy appeared to be an independent risk factor for BCRL<sup>[58]</sup>. Other studies have indicated that the rate of BCRL was higher in those who underwent a total mastectomy compared to those who underwent partial mastectomy<sup>[59]</sup>. Additionally, patients undergoing multiple surgeries including both mastectomy and lumpectomy on the same breast are likely at higher risk of BCRL than those having only one procedure alone<sup>[32]</sup>. In addition, multiple studies have examined the relationship between breast reconstruction and BCRL development. In a meta-analysis, Siotos *et al.* determined that breast reconstruction was associated with a lower risk of lymphedema compared to mastectomy alone<sup>[60]</sup>. In a matched cohort study of over 400 patients, Basta *et al.* reported that immediate breast reconstruction did seem to influence the risk of BCRL development<sup>[61]</sup>. Though the influence of breast reconstruction on the risk of BCRL development is not fully understood, breast reconstruction does not appear to adversely affect the risk of BCRL<sup>[62]</sup>.

# IMMEDIATE LYMPHATIC RECONSTRUCTION

Lymphovenous bypass (LVB), as described by Yukio Yamada in 1969 as a surgical treatment for chronic lymphedema, was the first successful surgical technique developed to restore lymphatic flow in an animal model<sup>[63]</sup>. In this study, a successful anastomosis of the thoracic duct into the venous system was created,

thereby restoring a novel afferent route for lymphatic fluid. In 2009, Boccardo *et al.* applied this innovation for the prevention of BCRL by rerouting arm lymphatics to an axillary vein tributary at the time of ALND<sup>[64]</sup>. This procedure, originally termed Lymphatic Microsurgical Preventative Healing Approach (LYMPHA)<sup>[64,65]</sup>, has more recently been referred to as immediate lymphatic reconstruction<sup>[66]</sup>. A growing body of evidence has demonstrated promising results of ILR for the prevention of BCRL, including a recent meta-analysis which reported a BCRL incidence of 5.7% in patients who underwent ILR compared to 34% in those who underwent ALND alone<sup>[13]</sup>.

An overview of the steps of immediate lymphatic reconstruction is outlined in Figure 1. Immediately prior to ALND, a lymphatic-specific dye is injected intradermally for lymphatic channel identification. In order to ensure comprehensive visualization of lymphatic channels, we perform intradermal injections of 0.25cc of 2% fluorescein isothiocyanate (FITC) mixed with albumin at the 1<sup>st</sup> and 4<sup>th</sup> dorsal hand web spaces and at the radial and ulnar aspects of the volar wrist crease. Additionally, 1cc of isosulfan blue is injected intradermally over the course of the cephalic vein, identified by ultrasound, in the lateral upper arm. The anatomic location of these injections can vary, with some opting for upper arm injections as originally described<sup>[67,68]</sup>. Once the ALND is complete, the dye allows for visualization of disrupted lymphatic channels within the axilla and the channels can then be prepared for the LVB.

Various dyes have been utilized for identification of lymphatic channels, including isosulfan blue, indocyanine green (ICG), and FITC<sup>[67]</sup>. Isosulfan blue dye was initially used for ILR, but this dye is also frequently utilized for the oncologic mapping of sentinel lymph nodes; therefore, this presented challenges in distinguishing sentinel lymph nodes from peripheral arm lymphatics. This necessitated the adoption of novel dyes for lymphatic channel identification, such as ICG, which remains a favorable option as it is not consistently used during the oncologic portion of the procedure. However, the use of ICG is limited by the inability to visualize the dye without a near-infrared camera and can compromise the surgeon's view of the surrounding structures under the surgical microscope. Additionally, some oncologic surgeons will utilize ICG for breast sentinel lymph node biopsy, though this is institution dependent. Some groups have utilized FITC as an effective alternative, given the ability of FITC to be visualized with a fluorescence filter applied to the microscope that does not limit the visibility of surrounding anatomical structures<sup>[69]</sup>. Therefore, both lymphatic channel visualization and microsurgical reconstruction can be carried out without interference. Notably, each of these techniques allows for visualization of superficial structures 1-2 cm below the skin and therefore, deep lymphatic channels are not currently able to be readily identified during ILR.

While each dye has distinct advantages and disadvantages, further research is necessary to develop standardized methods for lymphatic channel identification<sup>[70]</sup>. For example, increasing dye uptake in lymphatic vessels and improved visualization of deep lymphatic channels are notable obstacles in the application of newer dyes. Conjugating a fluorophore to a larger compound, such as to dextran, albumin, or polyethylene glycol (PEG), may have potential utilization, as any particle too small (< 5 nm) or too large (> 100 nm) precludes dye uptake into the lymphatic channels<sup>[71]</sup>. Prior investigations determined that the optimal size for lymphatic uptake is 10-100 nm; therefore, these dyes may aid in optimizing lymphatic uptake. Furthermore, near-infrared (NIR) dyes and upconverting nanoparticles (UCNPs) are other potential methods to enhance lymphatic visualization<sup>[72]</sup>.

Following the identification of the transected lymphatic channels, a target vein for the lymphovenous bypass is identified. There are multiple recipient venous candidates in the axilla, including the accessory vein (thoracoepigastric vein), lateral thoracic vein, medial pectoral vein, circumflex scapular vein, thoracodorsal vein, or other unnamed adjacent venous tributaries [Figure 2]<sup>[67,73]</sup>. The accessory vein, which is the most

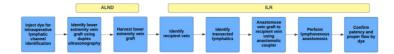

Figure 1. Comprehensive workflow of immediate lymphatic reconstruction (ILR) following axillary lymph node dissection (ALND).

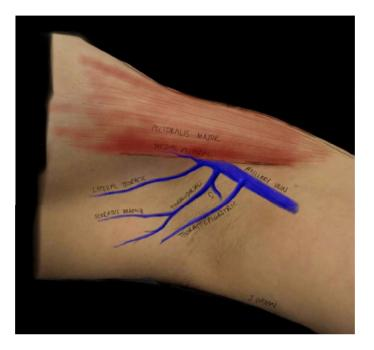

**Figure 2.** Potential recipient vein options in the axilla for immediate lymphatic reconstruction (reused with permission, Coriddi *et al.*, 2020, Plastic and Reconstructive Surgery Global Open<sup>[67]</sup>).

popular for ILR, is found coursing through the level 1 axillary lymph nodes, originating perpendicular from the axillary vein, 2 cm anterior to the thoracodorsal vessels. Due to its proximity to arm lymphatic channels, it has become an ideal candidate for the procedure<sup>[67]</sup>. Unfortunately, this proximity to the axillary lymph nodes also places this vein at risk for transection and removal during axillary lymph node excision. In this case, any of the previously mentioned veins can be used as an alternative<sup>[74,75]</sup>.

The recipient vein requires adequate length, which we have found to be ideally  $\geq$  5cm, as it must be long enough to reach the arm lymphatic vessels while avoiding undue tension on the anastomosis. The presence of at least one venous valve is vital for preventing venous back-bleeding through the site of the anastomosis. Significant back-bleeding can overwhelm the lymphatic system, given the pressure differential across the anastomosis, thereby preventing afferent lymphatic flow. Furthermore, the size of the recipient vein is a critical consideration as the lymphatic channels are significantly smaller than that of their venous counterparts. To help alleviate this size discrepancy, multiple lymphatic channels can be intussuscepted into the vein, or if the lymphatic vessels are large enough, an end-to-end anastomosis can be performed with a small vein<sup>[67,76]</sup>. Utilization of venous branches of the recipient vein has also become an effective method to optimize the size-matching of the lymphatic channel to the recipient vein<sup>[67]</sup>. Moreover, each branch point is likely to contain a valve, thereby further preventing the backflow of venous blood<sup>[77]</sup>. Of note, unlike lymphovenous bypasses for chronic lymphedema performed in the distal extremity where preoperative ultrasound can assist in identifying reflux-free veins<sup>[74,75]</sup>, this is not possible pre-operatively in preventative cases as the veins are deeper and their availability and physiology may be altered following lymphadenectomy. Even with careful consideration and selection of the recipient vein, venous backbleeding and inadequate recipient vein length are two technical challenges that impede the success of ILR and lead to aborting procedures intraoperatively. Recently, our team has instituted routine use of a lower extremity vein graft to overcome these venous-related complications<sup>[78]</sup>. In this technique, a 5 cm target vein is identified by ultrasound as a superficial secondary or tertiary branch of the greater saphenous vein in the medial lower leg, caudal to the medial epicondyle of the knee. This segment is ideally selected to ensure the presence of at least two branches or one venous valve, which can be visualized on ultrasonography. The vein is then harvested and anastomosed to the axillary vein tributary, maintaining the orientation of the vein graft in order to preserve the proper directionality of the venous valve. Since utilizing a lower extremity vein graft during ILR, our intraoperative aborted case rate was reduced from 14% to 0%, thereby suggesting the promising effects and potential utility of this innovation to mitigate venous-related complications<sup>[78]</sup>. Furthermore, the harvest of the lower extremity vein graft was performed synchronously with the ALND and therefore did not increase the intraoperative time of the overall operation<sup>[78]</sup>.

Of note, additional preventative surgical approaches to reducing the risk of lymphedema have been proposed, including peripheral supermicrosurgical anastomoses and prophylactic lymph node transplantations and lymphatic flaps<sup>[79-83]</sup>. Prophylactic peripheral lymphovenous bypasses offer an interesting approach which would essentially eliminate the effect of adjuvant radiotherapy which is usually targeted to the nodal region. The challenge of this prophylactic approach is identifying anatomically which lymphatic channels should be bypassed. Prophylactic lymph node transplantations and lymphatic flaps offer a promising approach. However, the surgeon must carefully balance the morbidity of the donor site with the relative risk reduction of lymphedema development<sup>[83,84]</sup>.

# LYMPHATIC ANATOMY

Despite continued evidence demonstrating the effectiveness of ILR for the prevention of BCRL, there are several barriers that may hinder the progress and advancement of this approach within the field of lymphatic surgery. Firstly, ILR remains a technically demanding procedure that is not frequently covered by health insurance<sup>[85]</sup>. Additionally, there are a limited number of lymphatic centers and surgeons formally trained in lymphatic microsurgery, and therefore patients are often required to travel long distances to undergo ILR<sup>[86]</sup>. While the incidence of BCRL after ALND and RLND approaches 25-30%, around 70% of patients do not ever develop lymphedema. Although the occurrence of BRCL may be moderate, counseling all patients regarding the risk of lymphedema after oncologic surgery is necessary for proper patient management. In addition, discussing the benefits of ILR and obtaining thorough informed consent enhances patient autonomy and understanding of medical information<sup>[87]</sup>. Importantly, identifying the individuals with the highest risk for BCRL development will allow us to overcome resource constraints and deliver this procedure to those who need it the most.

We believe that a better understanding of individual variations in lymphatic anatomy will help identify those patients in greatest need for ILR. To date, there is no modern comprehensive compendium or map of normal lymphatic anatomy and most of our current foundational knowledge has been obtained from cadaveric dissections that predate the twentieth century<sup>[88]</sup>. However, more recent efforts have been made to further the anatomic knowledge of the lymphatic system. In 2016, Suami *et al.* described the lymphosome concept [Figure 3], which is defined as predictable areas of the body in which the lymphatics will reliably drain to a designated group of lymph nodes<sup>[89,90]</sup>. This concept has advanced our understanding of lymphatic anatomy and allowed for more accurate predictions regarding the location of major lymphatic channels. A detailed appreciation of lymphatic anatomy based on the lymphosome concept may help guide lymphatic surgeons in selecting which lymphatic channels to bypass when multiple transected channels are identified

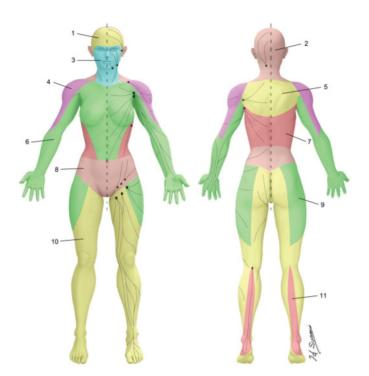

Figure 3. Major lymphosomes of the body (reused with permission, Suami et al. 2018, Seminars in Plastic Surgery<sup>(90)</sup>).

intraoperatively and knowledge of lymphatic anatomy in relation to venous vasculature may facilitate lymphovenous bypass<sup>[91]</sup>.

Based on delineated lymphosomes, in our experience with ILR, we have noted that different regions of the upper extremity drain to distinct areas of the axilla. We previously investigated lymphosomes of the upper extremity using two distinct dyes, FITC and isosulfan blue, in order to differentiate medial and lateral upper arm lymphosomes<sup>[92]</sup>. In this study, we demonstrated that the lateral upper arm drained via a lymphatic channel that did not course through the axilla in the vast majority of patients<sup>[92]</sup>. This pathway was distinct from those of the medial upper arm, which reliably were identified as draining to the axilla. Given its extra-axillary drainage, the lateral upper arm channel had previously been described as one of the few compensatory routes of lymphatic drainage following ALND, which was further supported by our study<sup>[92]</sup>. The lateral upper arm channel, along with other compensatory drainage routes that bypass the axilla, are postulated to be protective against BCRL and may help to explain why only a percentage of patients undergoing the same oncologic treatments ultimately go on to develop BCRL. This finding has focused our group on lymphatic anatomy as we believe characterization of baseline anatomy and compensatory channels will help to predict which patients will develop BCRL after ALND.

A surgical prevention program cannot exist without a comprehensive surveillance protocol involving a multidisciplinary preoperative assessment. As part of our program's preoperative assessment, we routinely perform ICG lymphography prior to ALND and ILR in order to visualize and map baseline superficial lymphatic anatomy. Over time, our group became increasingly focused on the visualization of compensatory lymphatic channels on ICG and this informed our ICG injection sites such that we implemented targeted ICG injection sites to capture these channels<sup>[93]</sup>. Early in our ICG experience, we performed two anterior ICG injections in the wrist crease and two posterior injections at the first and fourth webspace of the hand. However, we later refined our injection technique to include an additional injection

over the cephalic vein, which allowed us to reliably visualize the lateral upper arm channel<sup>[94]</sup>. Additionally, we have more recently added a peri-olecranon injection to visualize another compensatory channel: the tricipital or Caplan's pathway<sup>[95-99]</sup>.

Though we have observed significant variation in baseline lymphatic anatomy between individuals, we have noticed distinct trends in both the main channels and compensatory lymphatic channels [Figure 4]. In 102 preoperative ICG lymphographies performed, we observed that the main pathways arising from the hand and forearm (posterior radial, posterior ulnar, anterior radial, and anterior ulnar) often demonstrate a functional connection to one of two channels in the upper arm: the medial and lateral upper arm channels<sup>[100]</sup>. We also noticed variations in the connectivity of the lateral upper arm channel to the forearm channels, specifically long and short bundle phenotypes [Figure 5]<sup>[93]</sup>. The long bundle lateral upper arm channel is defined as having a functional connection with a forearm channel, most commonly, the posterior radial channel. In the short bundle phenotype, the lateral upper arm channel lacks a functional connection to the forearm channels and is only visualized following the targeted injection over the cephalic vein. Upon postoperative surveillance of 60 patients who underwent ALND, the short bundle lateral upper arm pathway appeared to act as an anatomic risk factor for BCRL<sup>[101]</sup>. We hypothesize that these findings were due to the short bundle phenotype resulting in a watershed region of lymphatic drainage between the forearm and upper arm. We have also observed analogous anatomic phenotypes in the tricipital pathway [Figure 6]. We believe that future investigations focusing on the anatomical variability of this and other compensatory channels such as the tricipital pathway, will help patients at the greatest risk for BCRL development<sup>[99]</sup>.

# **FUTURE DIRECTIONS**

This knowledge can be applied clinically at various levels of care in both the preoperative and postoperative settings. For the lymphatic surgeon, this information may inform which patients would benefit most from the ILR procedure. Ideally, every patient undergoing ALND would have access to ILR for the prevention of lymphedema despite their anatomical phenotype, as the morbidity of the procedure is quite low. However, the relative inaccessibility to lymphatic surgery and inconsistent healthcare coverage for ILR hinders patients' ability to access and undergo ILR. Preoperative mapping of lymphatic anatomy using ICG lymphography can be accomplished in an outpatient clinical setting and does not require a lymphatic surgeon. Therefore, this is a feasible way to identify patients at the greatest risk for lymphedema development and for whom ILR would be most beneficial.

Moreover, a better understanding of lymphatic anatomy may inform which lymphatic channels should be prioritized for bypass or identified with an additional dye, the channels in closer proximity to the axillary vein. This knowledge would be important not only to the lymphatic surgeon, but also to members of the tumor board. For example, oncologists may choose to consider anatomical risk when determining a patient's neoadjuvant chemotherapy regimen and avoid taxane-based regimens altogether when possible. Postoperatively, patients with high-risk anatomy can follow a more rigorous lymphedema surveillance protocol or wear compression garments prophylactically<sup>[102]</sup>. Additionally, understanding compensatory lymphatic channels can help guide both physical therapists and patients in performing manual lymphatic drainage<sup>[103]</sup>. Finally, anatomical knowledge can possibly inform radiotherapy planning and field design in efforts to protect collateral drainage pathways from radiation exposure<sup>[104]</sup>.

Finally, non-surgical methods for the prevention of lymphedema continue to be investigated. The use of pharmaceuticals that promote lymphangiogensis has been developed as potential treatment for lymphedema<sup>[105]</sup>. These drugs could potentially be applied to lymphedema prevention by enabling collateral

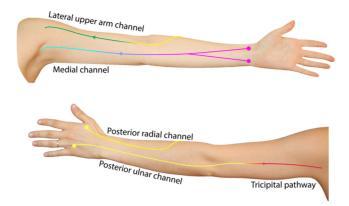

Figure 4. Schematic demonstrating the most frequently observed baseline lymphatic anatomy as visualized on preoperative ICG lymphography; colored circles represent webspace and wrist crease ICG injection sites.

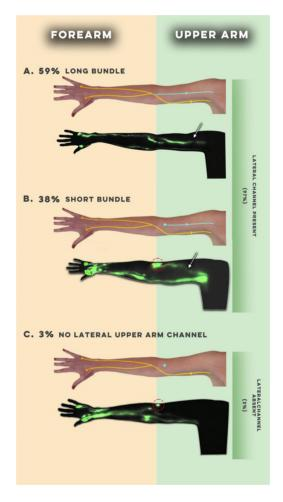

**Figure 5.** Long and short bundle phenotypes of the lateral upper arm lymphatic channel (reused with permission, Granoff *et al.* 2022, Plastic and Reconstructive Surgery<sup>(101)</sup>).

growth of lymphatic vessels, thereby allowing for continued lymphatic flow after ALND. Further investigation into methods of pharmacological treatment and prevention for lymphedema via

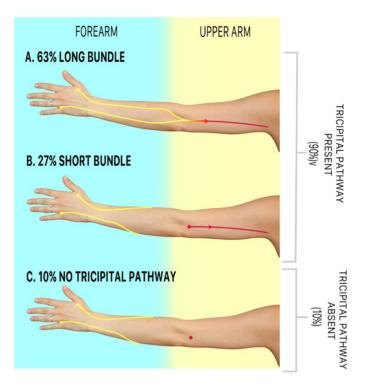

**Figure 6.** Long and short bundle phenotypes of the tricipital lymphatic channel (reused with permission, Friedman *et al.* 2022, Breast Cancer Research and Treatment<sup>[99]</sup>).

lymphangiogenic cytokine delivery, anti-inflammatory agents, as well as anti-fibrotic agents could aid in the non-surgical prevention and treatment of BCRL<sup>[105]</sup>.

# CONCLUSION

The development of breast cancer-related lymphedema following breast cancer treatment is multifactorial and surgical prevention with ILR can reduce the rate of BCRL development<sup>[13]</sup>. Although our understanding of risk factors has evolved, currently established risk factors do not fully account for the variation in BCRL development at the individual level<sup>[106]</sup>. A deeper appreciation of lymphatic anatomy will help to further our understanding of the pathologic changes that occur in BCRL and will help to explain why only a subset of patients develop BCRL after oncologic treatment and ILR. Therefore, there is high utility and value in anatomical mapping of the lymphatic system for both the patient and surgeon.

#### DECLARATION

# **Authors' Contributions**

Made substantial contributions to the completion or design of the work: Friedman R, Kinney JR, Bahadur A, Singhal D

Performed data acquisition, analysis, and interpretation of data for the work: Friedman R, Kinney JR, Bahadur A, Singhal D.

Helped with drafting or revision of the manuscript for important intellectual content: Friedman R, Kinney JR, Bahadur A, Singhal D.

Provided final approval of the version to be published and agreed to be accountable for all aspects of the work in ensuring that questions related to the accuracy or integrity of any part of the work are appropriately investigated and resolved: Friedman R, Kinney JR, Bahadur A, Singhal D.

#### Availability of data and materials

Not applicable.

#### Financial support and sponsorship

The research reported in this publication was partially supported by the National Heart, Lung, and Blood Institute of the National Institutes of Health (https://www.nhlbi.nih.gov/) under Award Number R01HL157991. Rosie Friedman is sponsored by the 2022 JOBST Lymphatic Research Grant awarded by the Boston Lymphatic Symposium, Inc.

#### **Conflict of Interest**

None.

# Ethical approval and consent to participate

Not applicable.

#### **Consent for publication**

Consent was obtained for the acquisition of intraoperative patient photographs for research purposes.

#### Copyright

© The Author(s) 2023.

# REFERENCES

- Gillespie TC, Sayegh HE, Brunelle CL, Daniell KM, Taghian AG. Breast cancer-related lymphedema: risk factors, precautionary measures, and treatments. *Gland Surg* 2018;7:379-403. DOI PubMed PMC
- Armer JM, Radina ME, Porock D, Culbertson SD. Predicting breast cancer-related lymphedema using self-reported symptoms. *Nurs Res* 2003;52:370-9. DOI PubMed
- Fu MR, Rosedale M. Breast cancer survivors' experiences of lymphedema-related symptoms. *J Pain Symptom Manage* 2009;38:849-59. DOI PubMed PMC
- 4. Jørgensen MG, Hermann AP, Madsen AR, et al. Cellulitis is associated with severe breast cancer-related lymphedema: an observational study of tissue composition. *Cancers* 2021;13:3584. DOI PubMed PMC
- Jørgensen MG, Toyserkani NM, Hansen FG, Bygum A, Sørensen JA. The impact of lymphedema on health-related quality of life up to 10 years after breast cancer treatment. *NPJ Breast Cancer* 2021;7:70. DOI PubMed PMC
- 6. Khan F, Amatya B, Pallant JF, Rajapaksa I. Factors associated with long-term functional outcomes and psychological sequelae in women after breast cancer. *Breast* 2012;21:314-20. DOI PubMed
- Boyages J, Xu Y, Kalfa S, et al. Financial cost of lymphedema borne by women with breast cancer. *Psychooncology* 2017;26:849-55. DOI PubMed PMC
- 8. Johnson AR, Asban A, Granoff MD, et al. Is Immediate lymphatic reconstruction cost-effective? Ann Surg 2021;274:e581-8. DOI
- 9. Shaitelman SF, Cromwell KD, Rasmussen JC, et al. Recent progress in the treatment and prevention of cancer-related lymphedema. *CA Cancer J Clin* 2015;65:55-81. DOI PubMed PMC
- Martínez-Jaimez P, Armora Verdú M, Forero CG, et al. Breast cancer-related lymphoedema: risk factors and prediction model. J Adv Nurs 2022;78:765-75. DOI
- 11. Johnson AR, Kimball S, Epstein S, et al. Lymphedema incidence after axillary lymph node dissection: quantifying the impact of radiation and the lymphatic microsurgical preventive healing approach. *Ann Plast Surg* 2019;82:S234-41. DOI
- DiSipio T, Rye S, Newman B, Hayes S. Incidence of unilateral arm lymphoedema after breast cancer: a systematic review and metaanalysis. *Lancet Oncol* 2013;14:500-15. DOI PubMed
- Hill WKF, Deban M, Platt A, Rojas-Garcia P, Jost E, Temple-Oberle C. Immediate lymphatic reconstruction during axillary node dissection for breast cancer: a systematic review and meta-analysis. *Plast Reconstr Surg Glob Open* 2022;10:e4291. DOI PubMed PMC
- 14. Pereira ACP, Koifman RJ, Bergmann A. Incidence and risk factors of lymphedema after breast cancer treatment: 10 years of follow-

up. Breast 2017;36:67-73. DOI PubMed

- 15. Montagna G, Zhang J, Sevilimedu V, et al. Risk factors and racial and ethnic disparities in patients with breast cancer-related lymphedema. *JAMA Oncol* 2022;8:1195-200. DOI
- Ahmad A. Breast Cancer Statistics: Recent Trends. In: Ahmad A, editor. Breast cancer metastasis and drug resistance. Cham: Springer International Publishing; 2019. pp. 1-7. DOI
- Schulze H, Nacke M, Gutenbrunner C, Hadamitzky C. Worldwide assessment of healthcare personnel dealing with lymphoedema. *Health Econ Rev* 2018;8:10. DOI PubMed PMC
- Duhon BH, Phan TT, Taylor SL, Crescenzi RL, Rutkowski JM. Current mechanistic understandings of lymphedema and lipedema: tales of fluid, fat, and fibrosis. *Int J Mol Sci* 2022;23:6621. DOI PubMed PMC
- Avraham T, Zampell JC, Yan A, et al. Th2 differentiation is necessary for soft tissue fibrosis and lymphatic dysfunction resulting from lymphedema. *FASEB J* 2013;27:1114-26. DOI PubMed PMC
- Savetsky IL, Ghanta S, Gardenier JC, et al. Th2 cytokines inhibit lymphangiogenesis. PLoS One 2015;10:e0126908. DOI PubMed PMC
- 21. Ogata F, Fujiu K, Matsumoto S, et al. Excess lymphangiogenesis cooperatively induced by macrophages and CD4(+) T cells drives the pathogenesis of lymphedema. *J Invest Dermatol* 2016;136:706-14. DOI
- 22. Baik JE, Park HJ, Kataru RP, et al. TGF-β1 mediates pathologic changes of secondary lymphedema by promoting fibrosis and inflammation. *Clin Transl Med* 2022;12:e758. DOI
- 23. Hespe G, Nitti M, Mehrara B. Pathophysiology of lymphedema. Available from:
- 24. Aschen S, Zampell JC, Elhadad S, Weitman E, De Brot Andrade M, Mehrara BJ. Regulation of adipogenesis by lymphatic fluid stasis: part II. expression of adipose differentiation genes. *Plast Reconstr Surg* 2012;129:838-47. DOI PubMed PMC
- Miaskowski C, Dodd M, Paul SM, et al. Lymphatic and angiogenic candidate genes predict the development of secondary lymphedema following breast cancer surgery. *PLoS One* 2013;8:e60164. DOI PubMed PMC
- 26. Finegold DN, Baty CJ, Knickelbein KZ, et al. Connexin 47 mutations increase risk for secondary lymphedema following breast cancer treatment. *Clin Cancer Res* 2012;18:2382-90. DOI PubMed PMC
- 27. Finegold DN, Schacht V, Kimak MA, et al. HGF and MET mutations in primary and secondary lymphedema. *Lymphat Res Biol* 2008;6:65-8. DOI PubMed PMC
- Rockson SG, Keeley V, Kilbreath S, Szuba A, Towers A. Cancer-associated secondary lymphoedema. Nat Rev Dis Primers 2019;5:22. DOI PubMed
- Sudduth CL, Greene AK. Primary lymphedema: update on genetic basis and management. Adv Wound Care 2022;11:374-81. DOI PubMed PMC
- Ahmed RL, Schmitz KH, Prizment AE, Folsom AR. Risk factors for lymphedema in breast cancer survivors, the iowa women's health study. Breast Cancer Res Treat 2011;130:981-91. DOI PubMed PMC
- 31. Tsai RJ, Dennis LK, Lynch CF, Snetselaar LG, Zamba GK, Scott-Conner C. The risk of developing arm lymphedema among breast cancer survivors: a meta-analysis of treatment factors. *Ann Surg Oncol* 2009;16:1959-72. DOI PubMed
- Yusof KM, Avery-Kiejda KA, Ahmad Suhaimi S, et al. Assessment of potential risk factors and skin ultrasound presentation associated with breast cancer-related lymphedema in long-term breast cancer survivors. *Diagnostics* 2021;11:1303. DOI PubMed PMC
- Armer JM, Ballman KV, McCall L, et al. Factors associated with lymphedema in women with node-positive breast cancer treated with neoadjuvant chemotherapy and axillary dissection. JAMA Surg 2019;154:800-9. DOI PubMed PMC
- Ariel IM, Resnick MI, Oropeza R. The effects of irradiation (external and internal) on lymphatic dynamics. Am J Roentgenol Radium Ther Nucl Med 1967;99:404-14. DOI PubMed
- 35. LENZI M, BASSANI G. The effect of radiation on the lymph and on the lymph vessels. Radiology 1963;80:814-7. DOI PubMed
- Allam O, Park KE, Chandler L, et al. The impact of radiation on lymphedema: a review of the literature. *Gland Surg* 2020;9:596-602. DOI PubMed PMC
- Warren LE, Miller CL, Horick N, et al. The impact of radiation therapy on the risk of lymphedema after treatment for breast cancer: a prospective cohort study. *Int J Radiat Oncol Biol Phys* 2014;88:565-71. DOI PubMed PMC
- Manirakiza A, Irakoze L, Shui L, Manirakiza S, Ngendahayo L. Lymphoedema after breast cancer treatment is associated with higher body mass index: a systematic review and meta-analysis. *East Afr Health Res J* 2019;3:178-92. DOI PubMed PMC
- 39. Wu R, Huang X, Dong X, Zhang H, Zhuang L. Obese patients have higher risk of breast cancer-related lymphedema than overweight patients after breast cancer: a meta-analysis. *Ann Transl Med* 2019;7:172. DOI PubMed PMC
- 40. Ridner SH, Dietrich MS, Stewart BR, Armer JM. Body mass index and breast cancer treatment-related lymphedema. *Support Care Cancer* 2011;19:853-7. DOI PubMed PMC
- 41. Mehrara BJ, Greene AK. Lymphedema and obesity: is there a link? Plast Reconstr Surg 2014;134:154e-60e. DOI PubMed PMC
- 42. Zhu W, Li D, Li X, et al. Association between adjuvant docetaxel-based chemotherapy and breast cancer-related lymphedema. *Anticancer Drugs* 2017;28:350-5. DOI
- Hugenholtz-Wamsteker W, Robbeson C, Nijs J, Hoelen W, Meeus M. The effect of docetaxel on developing oedema in patients with breast cancer: a systematic review. *Eur J Cancer Care* 2016;25:269-79. DOI PubMed
- 44. Kim M, Kim SW, Lee SU, et al. A model to estimate the risk of breast cancer-related lymphedema: combinations of treatment-related factors of the number of dissected axillary nodes, adjuvant chemotherapy, and radiation therapy. *Int J Radiat Oncol Biol Phys*

2013;86:498-503. DOI

- 45. Cariati M, Bains SK, Grootendorst MR, et al. Adjuvant taxanes and the development of breast cancer-related arm lymphoedema. *Br J Surg* 2015;102:1071-8. DOI
- Kilbreath SL, Refshauge KM, Beith JM, et al. Risk factors for lymphoedema in women with breast cancer: a large prospective cohort. Breast 2016;28:29-36. DOI
- 47. Swaroop MN, Ferguson CM, Horick NK, et al. Impact of adjuvant taxane-based chemotherapy on development of breast cancerrelated lymphedema: results from a large prospective cohort. *Breast Cancer Res Treat* 2015;151:393-403. DOI PubMed PMC
- Johnson AR, Granoff MD, Lee BT, Padera TP, Bouta EM, Singhal D. The impact of taxane-based chemotherapy on the lymphatic system. *Ann Plast Surg* 2019;82:S173-8. DOI PubMed
- Specht MC, Miller CL, Skolny MN, et al. Residual lymph node disease after neoadjuvant chemotherapy predicts an increased risk of lymphedema in node-positive breast cancer patients. *Ann Surg Oncol* 2013;20:2835-41. DOI
- 50. Jung SY, Shin KH, Kim M, et al. Treatment factors affecting breast cancer-related lymphedema after systemic chemotherapy and radiotherapy in stage II/III breast cancer patients. *Breast Cancer Res Treat* 2014;148:91-8. DOI
- 51. Wilke LG, McCall LM, Posther KE, et al. Surgical complications associated with sentinel lymph node biopsy: results from a prospective international cooperative group trial. *Ann Surg Oncol* 2006;13:491-500. DOI
- 52. Kim M, Park IH, Lee KS, et al. Breast cancer-related lymphedema after neoadjuvant chemotherapy. *Cancer Res Treat* 2015;47:416-23. DOI
- Hayes SC, Janda M, Cornish B, Battistutta D, Newman B. Lymphedema after breast cancer: incidence, risk factors, and effect on upper body function. J Clin Oncol 2008;26:3536-42. DOI PubMed
- 54. Shang T, Liang J, Kapron CM, Liu J. Pathophysiology of aged lymphatic vessels. Aging 2019;11:6602-13. DOI PubMed PMC
- 55. Kwan ML, Yao S, Lee VS, et al. Race/ethnicity, genetic ancestry, and breast cancer-related lymphedema in the pathways study. *Breast Cancer Res Treat* 2016;159:119-29. DOI PubMed PMC
- 56. Meeske KA, Sullivan-Halley J, Smith AW, et al. Risk factors for arm lymphedema following breast cancer diagnosis in Black women and White women. *Breast Cancer Res Treat* 2009;113:383-91. DOI
- 57. Guliyeva G, Huayllani MT, Boczar D, Avila FR, Lu X, Forte AJ. Age as a risk factor for breast cancer-related lymphedema: a systematic review. *J Cancer Surviv* 2023;17:246-53. DOI PubMed
- Zou L, Liu FH, Shen PP, et al. The incidence and risk factors of related lymphedema for breast cancer survivors post-operation: a 2year follow-up prospective cohort study. *Breast Cancer* 2018;25:309-14. DOI
- 59. Byun HK, Kim JS, Chang JS, et al. Validation of a nomogram for predicting the risk of lymphedema following contemporary treatment for breast cancer: a large multi-institutional study (KROG 20-05). *Breast Cancer Res Treat* 2022;192:553-61. DOI
- 60. Siotos C, Hassanein AH, Bello RJ, et al. Delayed breast reconstruction on patients with upper extremity lymphedema: a systematic review of the literature and pooled analysis. *Ann Plast Surg* 2018;81:730-5. DOI
- 61. Basta MN, Fischer JP, Kanchwala SK, et al. A propensity-matched analysis of the influence of breast reconstruction on subsequent development of lymphedema. *Plast Reconstr Surg* 2015;136:134e-43e. DOI
- McLaughlin SA, Brunelle CL, Taghian A. Breast Cancer-related lymphedema: risk factors, screening, management, and the impact of locoregional treatment. J Clin Oncol 2020;38:2341-50. DOI PubMed PMC
- 63. Yamada Y. The studies on lymphatic venous anastomosis in lymphedema. Available from: https://scholar.google.com/scholar?hl=zh-CN&as\_sdt=0%2C5&q=Yamada+Y.+The+Studies+on+Lymphatic+Venous+Anastomosis+in+Lymphedema.+Nagoya+J+Med+Sci.+ 1969%3B32%3A1-21.&btnG [Last accessed on 22 May 2023]
- 64. Boccardo F, Casabona F, De Cian F, et al. Lymphedema microsurgical preventive healing approach: a new technique for primary prevention of arm lymphedema after mastectomy. *Ann Surg Oncol* 2009;16:703-8. DOI
- 65. Boccardo F, Casabona F, De Cian F, et al. Lymphatic microsurgical preventing healing approach (LYMPHA) for primary surgical prevention of breast cancer-related lymphedema: over 4 years follow-up. *Microsurgery* 2014;34:421-4. DOI
- 66. Johnson AR, Singhal D. Immediate lymphatic reconstruction. J Surg Oncol 2018;118:750-7. DOI PubMed
- 67. Coriddi M, Mehrara B, Skoracki R, Singhal D, Dayan JH. Immediate lymphatic reconstruction: technical points and literature review. *Plast Reconstr Surg Glob Open* 2021;9:e3431. DOI PubMed PMC
- Wiser I, Weinstein A, Kenworthy E, Mehrara B, Dayan J. Standardizing upper extremity indocyanine green lymphography in a lymphedema outpatient setting. *Plast Reconstr Surg Glob Open* 2020;8:45. DOI
- 69. Spiguel L, Shaw C, Katz A, et al. Fluorescein isothiocyanate: a novel application for lymphatic surgery. *Ann Plast Surg* 2017;78:S296-8. DOI
- Russell PS, Velivolu R, Maldonado Zimbrón VE, et al. Fluorescent tracers for in vivo imaging of lymphatic targets. *Front Pharmacol* 2022;13:952581. DOI PubMed PMC
- Abdallah M, Müllertz OO, Styles IK, et al. Lymphatic targeting by albumin-hitchhiking: Applications and optimisation. J Control Release 2020;327:117-28. DOI
- 72. Trevaskis NL, Kaminskas LM, Porter CJ. From sewer to saviour targeting the lymphatic system to promote drug exposure and activity. *Nat Rev Drug Discov* 2015;14:781-803. DOI PubMed
- 73. Mele A, Fan B, Pardo J, et al. Axillary lymph node dissection in the era of immediate lymphatic reconstruction: Considerations for the breast surgeon. *J Surg Oncol* 2021;123:842-5. DOI
- 74. Visconti G, Yamamoto T, Hayashi N, Hayashi A. Ultrasound-assisted lymphaticovenular anastomosis for the treatment of peripheral

lymphedema. Plast Reconstr Surg 2017;139:1380e-1e. DOI PubMed

- 75. Caretto AA, Stefanizzi G, Garganese G, et al. Treatment of early-stage gynecological cancer-related lower limb lymphedema by lymphaticovenular anastomosis-the triple incision approach. *Medicina* 2022;58:631. DOI PubMed
- 76. Schwarz GS, Grobmyer SR, Djohan RS, et al. Axillary reverse mapping and lymphaticovenous bypass: Lymphedema prevention through enhanced lymphatic visualization and restoration of flow. *J Surg Oncol* 2019;120:160-7. DOI
- Gagne P, Sharma K. Relationship of common vascular anatomy to cannulated catheters. *Int J Vasc Med* 2017;2017:5157914. DOI PubMed PMC
- Nomoto S, Hirakawa K, Ogawa R. Safety of copolyamide filler injection for breast augmentation. *Plast Reconstr Surg Glob Open* 2021;9:e3296. DOI PubMed PMC
- Yamamoto T, Yamamoto N, Yamashita M, Furuya M, Hayashi A, Koshima I. Efferent lymphatic vessel anastomosis: supermicrosurgical efferent lymphatic vessel-to-venous anastomosis for the prophylactic treatment of subclinical lymphedema. *Ann Plast Surg* 2016;76:424-7. DOI PubMed
- Gentileschi S, Albanese R, Pino V, et al. SPECT/CT and fusion ultrasound to target the efferent groin lymph node for lymphatic surgery. *Microsurgery* 2019;39:605-12. DOI
- Gentileschi S, Servillo M, Garganese G, et al. The lymphatic superficial circumflex iliac vessels deep branch perforator flap: a new preventive approach to lower limb lymphedema after groin dissection-preliminary evidence. *Microsurgery* 2017;37:564-73. DOI
- Caretto AA, Stefanizzi G, Fragomeni SM, et al. Lymphatic function of the lower limb after groin dissection for vulvar cancer and reconstruction with lymphatic SCIP flap. *Cancers* 2022;14:1076. DOI PubMed PMC
- Samra F, Sobti N, Nelson JA, Allen RJ Jr, Mehrara B, Dayan JH. Frontiers in oncologic reconstruction. *Plast Reconstr Surg Glob Open* 2019;7:e2181. DOI PubMed PMC
- Chen WF, Knackstedt R. Delayed distally based prophylactic lymphaticovenular anastomosis: improved functionality, feasibility, and oncologic safety? J Reconstr Microsurg 2020;36:e1-2. DOI PubMed
- Johnson AR, Otenti D, Bates K, et al. Creating a policy for coverage of lymphatic surgery: addressing a critical unmet need. *Plast Reconstr Surg* 2023;10.1097/prs.00000000010239. DOI
- Johnson AR, Fleishman A, Tran BNN, et al. Developing a lymphatic surgery program: a first-year review. *Plast Reconstr Surg* 2019;144:975e-85e. DOI
- Bracaglia R, D'Ettorre M, Gentileschi S, Tambasco D. Was the surgeon a satisfactory informant? *Aesthet Surg J* 2014;34:632-5. DOI PubMed
- Sappey M, Karmanski A, Beau E, Bry A. Anatomie, Physiologie, Pathologie de Vaisseaux Lymphatiques. Adrain Delahaye, Imprimerie de E. Martinet; 1874. Available from: https://archive.org/details/BIUSante\_01562/page/n1/mode/2up [Last accessed on 22 May 2023]
- 89. Suami H. Lymphosome concept: Anatomical study of the lymphatic system. J Surg Oncol 2017;115:13-7. DOI PubMed
- 90. Suami H, Scaglioni MF. Anatomy of the lymphatic system and the lymphosome concept with reference to lymphedema. *Semin Plast Surg* 2018;32:5-11. DOI PubMed PMC
- Tourani SS, Taylor GI, Ashton MW. Anatomy of the superficial lymphatics of the abdominal wall and the upper thigh and its implications in lymphatic microsurgery. J Plast Reconstr Aesthet Surg 2013;66:1390-5. DOI PubMed
- 92. Johnson AR, Bravo MG, James TA, Suami H, Lee BT, Singhal D. The all but forgotten mascagni-sappey pathway: learning from immediate lymphatic reconstruction. *J Reconstr Microsurg* 2020;36:28-31. DOI PubMed
- 93. Kubik S. The role of the lateral upper arm bundle and the lymphatic watersheds in the formation of collateral pathways in lymphedema. *Acta bio Acad Sci Hung* 1980;31:191-200. PubMed
- Johnson AR, Granoff MD, Suami H, Lee BT, Singhal D. Real-time visualization of the mascagni-sappey pathway utilizing ICG lymphography. *Cancers* 2020;12:1195. DOI PubMed PMC
- 95. Ciucci J. Derivative lymphatic currents UL, Ciucci, JL English. In: Linfedema Del Miembro Superior Postratamiento Del Cancer de Mama. Nayarit Ed; 2004:29. Available from: https://linfedemahoy.com/linfedema-de-miembro-superior [Last accessed on 22 May 2023]
- Latorre J, Ciucci JL, Rosendo A, et al. Anatomía Del Sistema Linfático Del Miembro Superior Revisión. Available from: https:// filadd.com [Last accessed on 22 May 2023]
- Ciucci JL, Vadra GD, Sorocco J. Investigación anatómica del drenaje linfático del miembro superior. Su importancia en la patología traumatológica. Available from: https://www.aaot.org.ar/revista/1993\_2002/1997/1997\_4/620413.pdf [Last accessed on 22 May 2023]
- 98. Amore M, Tapia L, Mercado D, Pattarone G, Ciucci J. Lymphedema: a general outline of its anatomical base. *J Reconstr Microsurg* 2016;32:2-9. DOI
- 99. Friedman R, Bustos VP, Pardo J, et al. Superficial and functional imaging of the tricipital lymphatic pathway: a modern reintroduction. *Breast Cancer Res Treat* 2023;197:235-42. DOI
- Granoff MD, Pardo JA, Johnson AR, et al. Superficial and functional lymphatic anatomy of the upper extremity. *Plast Reconstr Surg* 2022;150:900-7. DOI PubMed PMC
- 101. Granoff MD, Pardo J, Shillue K, et al. Variable anatomy of the lateral upper arm lymphatic channel: a potential anatomic risk factor for the development of breast cancer related lymphedema. *Plast Reconstr Surg* 2023. DOI
- 102. Paramanandam VS, Dylke E, Clark GM, et al. Prophylactic use of compression sleeves reduces the incidence of arm swelling in

women at high risk of breast cancer-related lymphedema: a randomized controlled trial. J Clin Oncol 2022;40:2004-12.

- 103. Koelmeyer LA, Thompson BM, Mackie H, et al. Personalizing conservative lymphedema management using indocyanine greenguided manual lymphatic drainage. *Lymphat Res Biol* 2021;19:56-65. DOI
- 104. Gross JP, Sachdev S, Helenowski IB, et al. Radiation therapy field design and lymphedema risk after regional nodal irradiation for breast cancer. *Int J Radiat Oncol Biol Phys* 2018;102:71-8. DOI
- Brown S, Dayan JH, Coriddi M, et al. Pharmacological treatment of secondary lymphedema. Front Pharmacol 2022;13:828513. DOI PubMed PMC
- 106. Shah C, Vicini FA. Breast cancer-related arm lymphedema: incidence rates, diagnostic techniques, optimal management and risk reduction strategies. *Int J Radiat Oncol Biol Phys* 2011;81:907-14. DOI PubMed