Perspective



### Open Access

Understanding immune perspectives and options for the use of checkpoint immunotherapy in HCC post liver transplant

Chimaobi M. Anugwom<sup>1,2</sup>, Thomas M. Leventhal<sup>2</sup>, Jose D. Debes<sup>2,3</sup>

<sup>1</sup>HealthPartners Digestive Care, Saint Paul, Minnesota, MN 55130, USA. <sup>2</sup>Department of Medicine, Division of Gastroenterology, Hepatology and Nutrition and Division of Infectious Disease and International Medicine, University of Minnesota, Minneapolis, MN 55455, USA. <sup>3</sup>Department of Gastroenterology and Hepatology, Erasmus Medical Center, Postbus 2040, The Netherlands.

**Correspondence to:** Dr. Chimaobi M. Anugwom, Department of Medicine, Division of Gastroenterology, Hepatology and Nutrition and Division of Infectious Disease and International Medicine, University of Minnesota, 420 SE Delaware St., MMC 810, Minneapolis, MN 55455, USA. E-mail: anugw001@umn.edu

**How to cite this article:** Anugwom CM, Leventhal TM, Debes JD. Understanding immune perspectives and options for the use of checkpoint immunotherapy in HCC post liver transplant. *Hepatoma Res* 2022;8:7. https://dx.doi.org/10.20517/2394-5079.2021.123

Received: 11 Sep 2021 First Decision: 1 Dec 2021 Revised: 18 Dec 2021 Accepted: 20 Jan 2022 Published: 11 Feb 2022

Academic Editor: Antonio Bertoletti Copy Editor: Yue-Yue Zhang Production Editor: Yue-Yue Zhang

#### Abstract

Treatment modalities for hepatocellular carcinoma (HCC) vary from surgical techniques and interventional radiologic strategies to systemic therapy. For the latter, the use of immune checkpoint inhibitors (ICIs) has gained popularity due to successful trials showing increased survival. In patients who have undergone liver transplantation, recurrence of HCC poses a significant challenge. There is indeed considerable debate on the efficacy and safety of ICI use in liver transplant recipients due to competing immune interests in maintaining a healthy graft and combating the tumor. Recent reports and case series have highlighted a role for the type of immune therapy, timing of therapy, tissue expression of PD-1 and modulation of immunosuppression, in the understanding of the efficacy and risks of ICIs for HCC in liver transplant. In this article, we appraise the available literature on the usage of ICIs for HCC in liver transplant recipients and provide perspectives on immune concerns as well as potential recommendations to consider during the management of such complex cases.

Keywords: Hepatocellular carcinoma, liver transplant, checkpoint inhibitors



© The Author(s) 2022. **Open Access** This article is licensed under a Creative Commons Attribution 4.0 International License (https://creativecommons.org/licenses/by/4.0/), which permits unrestricted use, sharing, adaptation, distribution and reproduction in any medium or format, for any purpose, even commercially, as

long as you give appropriate credit to the original author(s) and the source, provide a link to the Creative Commons license, and indicate if changes were made.





#### INTRODUCTION

Hepatocellular carcinoma (HCC) is the predominant primary liver malignancy - representing about 75% of all primary liver cancers<sup>[1]</sup>. Consequently, HCC causes a significant global public health care burden, as it is the seventh most common malignancy and the second most common cause of cancer-related mortality worldwide<sup>[2]</sup>.

In the majority of individuals, HCC occurs as a complication of underlying chronic liver disease. Globally, hepatitis B is the most important risk factor for developing HCC, while hepatitis C, alcohol-related liver injury and non-alcoholic fatty liver disease represent prominent etiological risk factors in resource-rich countries<sup>[3-5]</sup>.

Treatment modalities for HCC include surgical resection, ablation therapies including radiofrequency ablation, microwave ablation and electroporation; as well as, in select candidates, liver transplantation (LT)<sup>[6-9]</sup>. Resection or ablation of HCC, in those deemed appropriate candidates, can lead to long-term disease-free survival and LT can provide the additional benefit of not only removing the malignancy but eliminating underlying chronic liver disease as well. In patients with HCC, despite the use of strict selection criteria for candidates for LT, there remains a risk of HCC recurrence in the transplant recipient<sup>[6,10]</sup>. The mean rate of HCC recurrence after LT is about 16%, and can be as high as 20%, with 75% of cases occurring within the first two years of the post-transplant period<sup>[10-12]</sup>. Even more concerning is the dramatic course of tumor recurrence. It is considered a systemic event, as the transplanted liver alone is involved in only 30% of cases while approximately 50% of cases of HCC recurrence post-LT involves multiple organs: the lungs, skeletal system, and adrenal glands being the most common sites of recurrence<sup>[13,14]</sup>.

The great strides in cancer therapy in recent years include the emergence of immunotherapeutic agents, which have become commonplace in the management of most cancers, including HCC<sup>[15]</sup>. Indeed, over the last few years, checkpoint immunotherapy for HCC has advanced at an explosive pace and despite the cost of treatment (including copays, office visits, and laboratory tests), the cost of management of adverse events and its contribution to the overall cost of cancer care; it is now considered first-line therapy for advanced HCC in those individuals that can tolerate it<sup>[16]</sup>. There is, however, still ongoing debate about the safety and efficacy of these medications in patients who have undergone LT, given the contrasting mechanism of action of these immunotherapeutic agents compared to immunosuppression for LT [Figure 1]. Moreover, there is an incomplete understanding of the effects caused by the inter-relation between the non-cancer-related activation of immune exhaustion triggered by immune-therapy and immune-modulation related to anti-rejection medications in these patients. In this review, we discuss critical aspects of checkpoint immunotherapy for HCC following LT based on existing data and as well as providing insight into controversial issues in the field.

# CHECKPOINT IMMUNOTHERAPY IN THE TREATMENT OF HEPATOCELLULAR CARCINOMA

Many drug classes are employed in the systemic treatment of hepatocellular carcinoma. Sorafenib was the first agent to demonstrate survival benefit as a first-line therapy for unresectable HCC based on the SHARP and Asian-Pacific trials and remained the sole resource for advanced HCC for over ten years<sup>[17,18]</sup>. Sorafenib is a multi-kinase inhibitor that acts by inhibiting a variety of tyrosine-kinase receptors, including vascular endothelial growth factor receptor and platelet-derived growth factor receptor and has mainly been shown to be effective in selected patients such as those with hepatitis C and favorable neutrocyte-lymphocyte ratio<sup>[19-21]</sup>. Additional therapies such as lenvatinib, regorafenib, and cabozantinib, all targeting a combination of tyrosine kinase receptors, as well as ramicirumab with specific targeting of VEGF, have been approved for

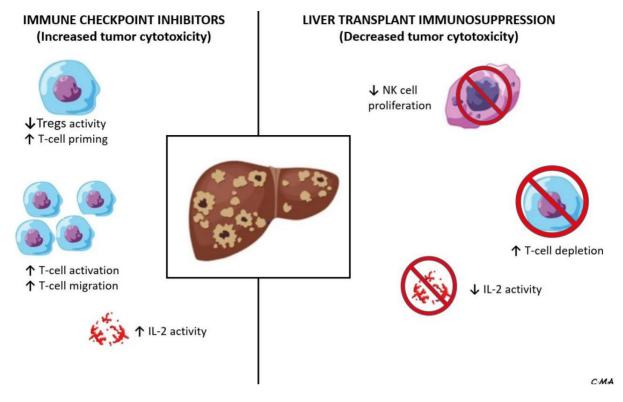

Figure 1. Interplay between immune checkpoint inhibitors and liver transplant immunosuppression in a recipient with hepatocellular carcinoma, emphasizing the effect of these medications on components of the immune system. NK: Natural killer; IL: interleukin.

the treatment of HCC<sup>[22-25]</sup>.

Although lymphocyte infiltration of HCC is variable, its presence, as reported by Yoong *et al.*<sup>[26]</sup>, may allude to the apparent immunogenicity of this tumor, thus making immunotherapy an exciting prospect for HCC therapy. This can be accomplished by either removing barriers to the body's natural immune response to tumor antigens - in the case of checkpoint inhibitors - or by stimulating a novel response by targeting specific HCC antigenic molecules.

During T-lymphocyte activation, binding of the programmed death ligand-1 (PD-L1) to the PD-1 receptor or the cytotoxic T-lymphocyte associated antigen-4 (CTLA-4) to B7-1/B7-2, produces a co-inhibitory signal, which prevents lymphocytes from attacking specific host cells<sup>[27,28]</sup>. Tumor cells may hijack these checkpoint mechanisms, thus escaping immunologic surveillance. Immune checkpoint inhibitors (ICIs), as the name indicates, are immunotherapeutic agents that are effective in targeting and inhibiting these checkpoints, thereby activating T-lymphocytes, and potentially those with anti-tumoral activity<sup>[28]</sup>. By removing this co-inhibitory signal, ICIs augment the immune response toward the tumor. However, removal of these checkpoints, in addition to the subsequent activation of other non-specific T-cells, lead to an increased risk of immune-related adverse effects (IRAEs) in the host<sup>[29]</sup>. The various ICIs approved or being studied for the systemic treatment of HCC are shown in Table 1.

Single-agent treatment of HCC with the PD-L1/PD-1 inhibitors comprises most of the initial data on this topic. Nivolumab and pembrolizumab (both PD-1 inhibitors) have shown significant promise in the treatment of HCC and were initially approved for use as second-line therapy in patients who have been exposed to sorafenib. The CheckMate-040 study was a single-arm, non-comparative, dose escalation and

Trial	Therapy class	Study therapy	Comparison	Population	Endpoint
KEYNOTE-240 <sup>[30]</sup>	PD1	Pembrolizumab	Placebo	Second line systemic therapy	OS, PFS
CheckMate 459 <sup>[31]</sup>	PD1	Nivolumab	Sorafenib	First systemic therapy	OS, ORR, PFS
IMbrave 150 <sup>[32]</sup>	PDL1/Anti- VEGF	Atezolizumab + Bevacizumab	Sorafenib	First systemic therapy	OS, PFS
ORIENT-32 <sup>[33]</sup> (NCT03794440)	PDL1/Anti- VEGF	Sintilimab + IBI305	Sorafenib	First systemic therapy	OS, ORR
CHECKMATE-9DW (NCT04039607)	PD1/CTLA4	Nivolumab + Ipilimumab	Sorafenib or Lenvatinib	First systemic therapy	OS
COSMIC-312 (NCT03755791)	PDL1/TKI	Atezolizumab + Cabozantinib	Cabozantinib vs. Sorafenib	First systemic therapy	PFS, OS
LEAP-002 (NCT03713593)	PD1/TKI	Pembrolizumab + Lenvatinib	Lenvatinib + Placebo	First systemic therapy	PFS, OS
RATIONALE-301 (NCT03412773)	PD1	Tislelizumab	Sorafenib	First systemic therapy	OS
HIMALAYA (NCT03298451)	PDL1/CTLA4	Durvalumab + Tremelimumab	Durvalumab vs. Sorafenib	First systemic therapy	OS
PHOCUS (NCT02562755)	VACCINE/TKI	Pexa-Vec (modified vaccine virus) + Sorafenib	Sorafenib	First systemic therapy	OS
KEYNOTE-937 (NCT03867084)	PD1	Pembrolizumab	Placebo	Radiological response following ablation or resection	OS, RFS
CHECKMATE-9DX (NCT03383458)	PD1	Nivolumab	Placebo	High recurrence risk following surgical resection or ablation	RFS
EMERALD-2 (NCT03847428)	PDL1/Anti- VEGF	Durvalumab + Bevacizumab	Durvalumab + placebo vs. Placebo + placebo	High recurrence risk following surgical resection or ablation	RFS
IMBRAVE-050 (NCT04102098)	PDL1/Anti- VEGF	Atezolizumab + Bevacizumab	Active surveillance	High recurrence risk following surgical resection or ablation	RFS
EMERALD-1 (NCT03778957)	PDL1/Anti- VEGF	TACE + Durvalumab + Bevacizumab	TACE + Durvalumab + placebo vs. TACE + placebo + placebo	First TACE	PFS
CHECKMATE-74W (NCT04340193)	PD1/CTLA4	TACE + Nivolumab + Ipilimumab	TACE + Nivolumab + placebo vs. TACE + placebo + placebo	First TACE	TTTP, OS
LEAP-012 (NCT04246177)	PD1/CTLA4	TACE + Pembrolizumab + Lenvatinib	TACE + placebo + placebo	First TACE	PFS, OS
TACE-3 (NCT04268888)	PD1	Drug-eluting bead TACE + Nivolumab	Drug-eluting bead TACE	First TACE	OS

expansion trial showing median overall survival of 7.6 months with Nivolumab in patients exposed to Sorafenib. This led to the approval of nivolumab for the indication of treatment of HCC by the FDA in  $2017^{[30]}$ . In the KEYNOTE-240 trial, pembrolizumab showed a median survival of 13.9 months compared to 10.6 months with placebo [Hazard ratio (HR) = 0.78]<sup>[31]</sup>. Nivolumab was studied as a first-line agent compared to sorafenib in the CheckMate-459 study. Although there was some evidence of increased survival in the Nivolumab group, this study did not meet its primary endpoint of statistically significant improvement in overall survival<sup>[32]</sup>.

The combination therapy with atezolizumab (PD-L1 inhibitor) and bevacizumab (Anti-VEGF) was compared to sorafenib in the IMbrave study<sup>[33]</sup>. This was a multicenter, randomized, phase III open-label trial, that showed a median progression-free survival of 6.8 months with atezolizumab/bevacizumab compared to 4.3 months with sorafenib (HR = 0.59), as well as increased overall survival (HR = 0.58) in the

atezolizumab/bevacizumab group<sup>[33]</sup>. This led to the approval of this combination by the FDA as first-line therapy for advanced HCC in 2020. Sintilimab (PD-L1 inhibitor) combined with a bevacizumab biosimilar (a biologic medical product highly similar to the already approved biological) has been compared to sorafenib in the ORIENT-32 trial. The overall survival and progression-free survival were both higher in the sintilimab/bevacizumab-biosimilar group (HR = 0.57 for both outcomes)<sup>[34]</sup>. Other combinations including ICIs in ongoing trials include: atezolizumab/cabozantinib (COSMIC-312, NCT03755791), lenvatinib/pembrolizumab (LEAP-002, NCT03713593) nivolumab/ipilimumab (CHECKMATE-9DW, NCT04039607) and durvalumab/bevacizumab (EMERALD-2, NCT03847428)<sup>[35]</sup>. It is expected that these additional ICIs will expand the immunologic treatment options for patients with HCC in the near future.

#### THE IMMUNOLOGICAL MILLEU OF THE TRANSPLANT RECIPIENT

Immunosuppression is essential to long-term patient and graft survival after LT. Compared to transplantation for other solid organs, the liver is quite immune tolerant, and this is related to the unique immunologic microenvironment created by the liver-derived dendritic cells, liver sinusoidal endothelial cells, liver-derived natural killer cells, and Kupffer cells<sup>[36]</sup>. This unique environment is crucial in maintaining organ homeostasis and keeping a balance between immune tolerance and inflammation when exposed to infectious and tumorigenic triggers<sup>[37,38]</sup>. In the LT recipient, this unique immune-environment may explain the need for less overall systemic immunosuppression and potential for immunosuppression withdrawal after LT<sup>[38,39]</sup>.

There has been significant advancement in the strategies aimed at successfully preventing rejection of the allograft since the first successful liver transplantation by Starzl *et al.*<sup>[40,41]</sup> in the 1960's. In the early days of LTs, corticosteroids and azathioprine were used as the primary immunosuppression strategy and this has evolved to more recent immunosuppression modalities such as calcineurin inhibitors (CNIs), anti-metabolites, mammalian targets of Rapamycin inhibitors (mTORs), T-cell depleting and T-cell inhibiting antibodies<sup>[42,43]</sup>.

The consequent effect of transplantation on the native immune system is the reduction of T-cell stimulation, proliferation and differentiation, impairment of natural killer cell proliferation, and significant downregulated production of co-stimulatory molecules by antigen-presenting cells with a decrease in the production of pro-inflammatory cytokines<sup>[44-46]</sup>. These changes, though necessary for long-term allograft survival, have a deleterious effect on the ability of the immune system to actively detect and attack cancer cells, so it is no surprise that the risk of some malignancies increases in the post-LT period. As previously alluded to, in those transplanted for HCC, tumor recurrence can be as high as 20%, and this risk is affected by immunosuppression, obesity, donor age, etiology of liver disease<sup>[47-49]</sup>. The *de-novo* cancer risk in patients post-LT, based on over 108,000 recipients between 1987 and 2015, was obtained from the United States Scientific Registry of Transplant Recipients database, and this estimated the cumulative incidence of de novo extrahepatic cancer to be about 1.3% (95%CI: 1.3-1.4) in the first year after LT; and up to 18.8% (18.4-19.3) at 20 years<sup>[47]</sup>. The most common *de-novo* malignancies in the LT population include Non-Hodgkin's lymphoma, keratinocyte skin cancer (basal cell cancer and squamous cell cancer), cervical cancer and head/neck cancers; and so, strategies such as judicious use of immunosuppression with reduction when possible, cancer screening (dermatologic visits, regular pap smears) and avoidance of excessive sun exposure may promote early detection<sup>[50,51]</sup>.

## THE IMPACT OF CHECKPOINT IMMUNOTHERAPY FOLLOWING LIVER TRANSPLANTATION

The treatment of recurrent HCC in the LT recipient is a complex endeavor. Given the rates of multiorgan involvement with tumor recurrence in this population, there is a limit to the treatment modalities available<sup>[13]</sup>. Furthermore, after HCC recurrence, the overall survival at 5 years is about 50%, even with treatment<sup>[52]</sup>. Historically, treatment of HCC in the post-transplant patient has focused on the use of targeted therapies such as sorafenib with a demonstrated mortality benefit. Additionally, stereotactic body radiation therapy in localized bone disease and localized ablation and/or resection of solitary, small recurrent tumors are adjunctive treatments that can be employed<sup>[14,53,54]</sup>.

Consideration for the use of immunologic therapy in LT recipients is wrought with a complex interplay between the provision of adequate immunosuppression to protect the graft and augmentation of the immune response to detect and kill cancer cells. In addition to the typically reported immune-related adverse effects from ICI therapy such as hypophysitis, diarrhea/colitis and dermatitis, there is an additional risk of acute immune-mediated hepatitis in the liver allograft and an increased risk of acute cellular rejection (ACR)<sup>[55]</sup>.

Registry trials that led to the ultimate approval of ICI use for the treatment of HCC did not include liver (and other solid organ) transplant recipients as study participants. Hence, most of the data on the efficacy and safety of ICIs in these patients are drawn from case reports, case series and single center experiences<sup>[56-60]</sup>. A summary of some studies evaluating the efficacy and adverse events of these medications in the transplant population is summarized in Table 2. Relative safety, especially with close monitoring, has been described in a few case reports, but severe and sometimes fatal outcomes have also been published<sup>[56,57,59]</sup>. Some of the main adverse effects to be considered, especially in an LT recipient, are that of venous (sub-distribution HR up to 1.36 depending on the agent) and arterial thrombosis<sup>[61,62]</sup>. Poor wound healing is also a concern given the overlapping cellular and molecular processes between wound healing and cancer; but this increased risk has not been apparent in studies, and ICIs have been suggested to be safe in the peri-operative period<sup>[63-65]</sup>. The severity of checkpoint inhibitor-induced injury in the allograft can vary, and it is unclear if the altered immunologic milieu associated with solid organ transplant (SOT) and need for chronic immunosuppression play a role in the incidence and severity of this phenomenon. The most commonly reported liver injury is hepatocellular injury, and this pattern of injury is predominant in those who have undergone SOT<sup>[66]</sup>. Moreover, complications beyond hepatocellular injury have been exposed. Our group reported a case of severe cholestatic disease in the allograft after the treatment of recurrent HCC with nivolumab during the post-transplant period. This patient had no evidence of ACR on liver biopsy, but died from complications related to the confluent hepatic necrosis, consequent synthetic dysfunction and concurrent esophagitis and gastrointestinal hemorrhage<sup>[58]</sup>.

The gravest concern regarding the use of ICIs in the post-transplant setting is related to severe graft rejection or even allograft failure. Initial reports documented rates of rejection in transplant recipients treated with ICIs, anywhere from 36% in LT to 54% in kidney transplant recipients<sup>[67]</sup>. Systematic reviews have evaluated the risk of rejection in SOT recipients treated with ICIs<sup>[60,68]</sup>. These reviews are quite heterogenous: including a mix of SOT recipients with a variety of solid tumor malignancies. One single-center analysis of 17 SOT (including 8 LT) recipients treated with ICIs found that 18% of patients had acute allograft rejection, a cumulative incidence of cancer progression of 50% at 6 months, and 65% mortality over the median follow up period of 4.6 months<sup>[60]</sup>. Another pooled analysis of 64 SOT recipients documented the rate of allograft rejection at 41% following checkpoint immunotherapy for malignancies in the post-transplant period. Of note, the highest risk of ACR was seen in those treated with PD-1 inhibitors, and the

Study	Study type	Number of patients	Type of ICI	Sot type	Major adverse findings
Biondani et al. <sup>[56]</sup>	Case report (Letter to the editor)	1	Nivolumab	Liver transplant	Patient had no adverse effects; suggesting that pre-emptive corticosteroids and the combination of tacrolimus and everolimus may have prevented hepatic immune-related adverse events
De Toni <i>et al</i> . <sup>[57]</sup>	Case report (Letter to the editor)	1	Nivolumab	Liver transplant	No adverse effects were seen suggesting that treatment with checkpoint inhibitors under close surveillance of liver function might be feasible in select transplant recipients
Anugwom et al. <sup>[58]</sup>	Case report	1	Nivolumab	Liver transplant	Patient developed cholestatic disease in the allograft, with fatal confluent hepatic necrosis, consequent synthetic dysfunction, severe esophagitis and gastrointestinal hemorrhage
Owoyemi et al. <sup>[60]</sup>	Retrospective study	17	Nivolumab (53%), Pembrolizumab (24%), Cemiplimab (12%), Atezolizumab (6%)	Mixed SOT (7 KT, 8 LT, 2 OHT)	25% (2) of LT recipients suffered ACR 29% (2) of KT recipients had IRAEs (allograft rejection and colitis) One OHT recipient (50%) developed acute heart failure and died from presumed nivolumab cardiotoxicity
Abdel-Wahab et al. <sup>[66]</sup>	Retrospective study	39	Pembrolizumab (44%), Nivolumab (36%)*, Ipilimumab (36%)*	Mixed SOT 23 KT, 11 LT, 5 OHT	ACR seen in 49% KT recipients, 20% OHT recipients and 36% LT recipients Overall death in 46% of cases due to allograft rejection or rejection complication (4 KT, 3 LT, 1 OHT)
Gassmann et al. <sup>[67]</sup>	Case report	1	Nivolumab	Liver transplant	Severe cellular graft rejection, consequent decline in liver function and severe coagulopathy and fatal intracranial hemorrhage.
Kumar et al. <sup>[68]</sup>	Case series	2	Pembrolizumab	Kidney transplant	Both patients developed acute cellular rejection, but grafts were salvaged
Tsung et al. <sup>[83]</sup>	Retrospective study	7	Cemiplimab (86%), Pembrolizumab (14%)	Mixed SOT (4 KT, 2 LT, 1 lung transplant)	1 (100%) lung transplant recipient developed steroid-responsive pneumonitis 1 (25%) KT recipient developed progressive renal injury Preserved allograft function and no adverse effects were seen in those (3 patients) who received prophylactic steroids (all patients underwent minimization or conversion of CNI to mTOR inhibitors)

 Table 2. Efficacy and adverse events noted with immune checkpoint inhibitors in the liver transplant recipient

\*Combination ipilimumab and nivolumab 3%. ICI: Immune checkpoint inhibitor; SOT: solid organ transplant; KT: kidney transplant; LT: liver transplant; OHT: orthotopic heart transplant; ACR: acute cellular rejection; IRAEs: immune-related adverse effects; CNI: calcineurin inhibitor; mTOR: mechanistic target of rapamycin.

lowest risk was in those on CTLA-4 inhibitor therapy<sup>[68]</sup>. This finding supports the previously proposed theory that the PD-1 pathway could play a critical role in determining graft tolerance<sup>[69]</sup>. In an LT recipient cohort, Munker *et al.*<sup>[70]</sup> carried out a systemic review of 14 cases of LT recipients treated with ICIs, with ACR reported in 29% of patients - and lethal outcomes in 75% of those with ACR.

It is important to note that ICIs have been investigated for use in the pre-transplant setting, with mixed outcomes. One study reported the use of a pre-transplant toripalimab (Anti-PD-1) with resultant post-transplant fatal acute hepatic necrosis<sup>[71]</sup>. Another case series of nivolumab use for pre-transplant tumor treatment reported the absence of allograft loss, tumor recurrence and death<sup>[72]</sup>. Though this is worth mentioning, the safety and efficacy of ICIs in the pre-transplant setting are quite broad and beyond the scope of this review<sup>[73]</sup>.

Page 8 of 13

A variety of factors may affect the development of rejection of liver allograft during ICI therapy. The timing of ICI use has been implicated by a few studies. In the LT population, the use of ICIs in those with a median interval of ~2 to 8 years post-LT has been associated with little to no reports of ACR, but rejection seems much higher when used in the early post-transplant period, up to a year following transplantation<sup>[74-76]</sup>. This phenomenon may be explained by the development of transplant immunological tolerance, which refers to the decreased immune activity against the allograft, and thus reduced immunosuppression needs<sup>[77]</sup>. Being an immunologically privileged organ, liver allograft immune tolerance can occur many years post-LT and is evidenced by maturation and depletion of self-reactive T-cells, progressive upregulation of CD4+ regulatory T-cells (which can suppress the injurious activity of Th cells) and regulatory dendritic cells, as well as the ongoing interaction of these allograft is responsible for the decline in basal immune activity in those with more remote transplantation as opposed to those in the early post-transplant period, hence the importance of considering the time interval from LT in the use of ICIs.

Modification of immunosuppression in LT recipients undergoing treatment with ICI is somewhat unclear. Data suggests that immunosuppression could be reduced in LT patients prior to starting ICIs; as a robust Tcell response is required for successful activity of ICIs and less stringent immunosuppression could facilitate this<sup>[28,80]</sup>. Different approaches to achieving this goal have been documented. The use of prophylactic corticosteroids in a patient maintained on Tacrolimus and Everolimus, with close monitoring was reported in a case by Biondani et al.<sup>[56]</sup>. This patient was managed successfully with no evidence of ACR or IRAEs. Systemic corticosteroids serve as a potent treatment for IRAEs or ACR, and this may explain the utility of their use<sup>[67]</sup>. De Toni et al.<sup>[57]</sup> reported a patient who was managed by progressive tapering of immunosuppression while being closely monitored on ICIs with no apparent adverse effects. A few studies showed improved survival in patients managed with ICIs and mTOR inhibitors. Compared to the CNIs, the mTOR inhibitors have been postulated as having significant anti-neoplastic, anti-angiogenetic and antiproliferative properties, related to the selective inhibition of protein synthesis required for cancer cell growth and proliferation, with the induction of G1 cell cycle arrest, promoting cancer cell apoptosis, decreased translation of DNA damage, as well as restoration of radiosensitivity in some radioresistant tumors<sup>[81,82]</sup>. It has been suggested that these properties may be responsible for the improved survival shown in these studies<sup>[83,84]</sup>. However, all these observations are based on case reports and small series, and there is no consensus recommendation for an immunosuppression strategy prior to initiating ICIs.

Interestingly, in a study reviewing liver biopsies of persons who were post-LT and on ICIs, Munker *et al.*<sup>[70]</sup> demonstrated that liver biopsies with ACR had increased levels of PD-1 expression, whereas those without ACR did not have increased PD-1 expression. This suggested a relationship between PD-1 expression and risk of acute cellular rejection following treatment with ICIs that could be further studied to better implement treatment in these patients (as this study evaluated only seven samples)<sup>[70]</sup>.

# IMPORTANT CONSIDERATIONS FOR THE USE OF CHECKPOINT INHIBITORS AFTER LIVER TRANSPLANTATION

Although there are no societal recommendations on the strategies for the use of ICIs in the treatment of HCC in LT recipients, some guidance can be drawn from published studies. The timing of ICI use should be considered. Based on the limited data available, initiating ICIs should be approached with caution in the early years post-LT for HCC or other tumors<sup>[74,75,85]</sup>. However, the choice of agent or agent combinations should be guided primarily by the tumor type, as well as available data behind its safety, efficacy and response. Moreover, in the case of HCC, choosing ICIs should be considered after other systemic therapies have failed. Where possible, a liver biopsy should be performed prior to initiation of ICIs in post-transplant

patients. Appropriate staining for, and measurement of, PD-1 expression can be performed. In this regard, overexpression of PD-1 may suggest an increased risk of rejection with PD-1 inhibitor use, and may therefore prompt consideration of anti-CTLA-4 therapy<sup>[70]</sup>. Limited data suggests that combination therapy with PD1/CTLA-4 inhibition can have lower rejection than monotherapy<sup>[se]</sup>. Moreover, anti-PD-1/PD-L1 monotherapy has been suggested to confer a higher risk of rejection than anti CTLA-4 monotherapy. This finding was suggested by an analysis of 12 post-LT recipients on ICI therapy with ACR occurring in 50% of the subjects on anti-PD1 therapy compared to none of those on anti-CTLA-4 therapy<sup>[87]</sup>. Also, a review of 34 published reports of ICI therapy in SOT recipients showed that 85% of the documented cases of ACR occurred in those on anti-PD1 therapy<sup>[ss]</sup>. The putative explanation for this is the role of the PD1 pathway in the development of transplant immune tolerance based on its ability to alter the balance between pathogenic and regulatory T-cells<sup>[89]</sup>. It is important to note that another study of 28 LT recipients reported similar rates of ACR in both groups of subjects<sup>[90]</sup>. Nonetheless, most reports of post-transplant ICI use in the treatment of HCC are based on cases where anti PD-1 therapy was used (as it is preferred for HCC), making it difficult to assess if anti-PD-1 therapy (compared to anti-CTLA-4) has a higher risk of rejection, or if the findings are biased towards its higher use<sup>[67,86]</sup>. When starting therapy, the highest risk for graft rejection has been reported over the first 3 weeks of therapy, and close follow up should be implemented in this period<sup>[86]</sup>. The choice of immunosuppression in the LT recipient and the need for changes before commencing ICI are still debatable. At this time, there is no clear data to provide recommendations on if, and when to make changes, as data on corticosteroid pre-treatment or progressive tapering of immunosuppressive medications are limited<sup>[56,57]</sup>. Lastly, patient preferences should be considered during the selection of these therapeutic agents. Prior to initiating therapy with ICIs, all patients should be properly counseled and provided informed consent on the efficacy and risks of immune-related adverse effects, as well as the risk of acute cellular rejection and even potential graft failure. These discussions should ideally be carried out by both the treating oncologist as well as the transplant expert providing liver-related care.

#### **FUTURE DIRECTIONS**

Treatment of HCC with ICI in LT recipients is an area of oncology, hepatology and transplant medicine that is actively advancing. Immunotherapy continues to develop beyond the use of checkpoint inhibitors to include adoptive cell therapy - especially engineered T-cell receptor (TCR) and chimeric antigen receptor (CAR) T-cell therapy. CAR-T-cells have been extensively used in hematological malignancies mainly due to the lack of antigen heterogeneity in heme-derived cells. However, CAR-T therapy is being evaluated in solid tumors, and CAR-T cells directed towards glypican-3 could possibly eliminate glypican-3 positive HCC cells - this is a promising future intervention<sup>[91,92]</sup>. Another encouraging modality of adoptive cell therapy involves the use of HBV-specific TCR therapy. In a study by Tan et al.<sup>[93]</sup>, it was shown that by utilizing the integrated short segments of HBV DNA in HCC cells, T-cells can be specifically engineered to recognize specific HBV epitopes, thus personalizing therapy. Following administration to two patients with metastatic HCC, one of the patients showed decreased size of most of his pulmonary metastasis<sup>[93]</sup>. The use of HBVspecific TCR therapy has therefore shown promise in the management of HBV-related HCC recurrence in the LT recipient<sup>[94,95]</sup>. The results of these adoptive cell therapies, though promising, need further research given the fine balance between optimal efficacy via robust T-cell activity and immunosuppression after LT<sup>[94]</sup>. The use of other potential approaches includes therapeutic vaccines against HCC tumor-associated antigens (such as glypican-3, alpha-feto protein), as well as the use of oncolytic viruses such as the orthoreovirus to modulate innate immune response<sup>[96-98]</sup>. More research into these novel methods is needed to determine the efficacy and safety of the LT recipient.

With the use of checkpoint inhibitors in the post-transplant population occurring more frequently, more randomized controlled trials evaluating its efficacy and safety in this specific population are necessary and

essential. In this incredible era of precision medicine, further studies should lead to an understanding of ICIs in those on immunosuppressive medications, thus providing a framework for individually optimized therapy in the treatment of HCC in this population.

#### DECLARATIONS

#### Authors' contributions

Conceptualization: Anugwom CM, Debes JD Literature search: Anugwom CM, Leventhal TM, Debes JD Writing - original draft preparation: Anugwom CM Writing - review and editing: Anugwom CM, Leventhal TM, Debes JD All authors have read and agreed to the published version of the manuscript.

#### Availability of data and materials

Not applicable.

#### Financial support and sponsorship

Robert Wood Johnson Foundation; AFMDP; University of Minnesota AIRP; EU Horizon2020 program, project number 825510; all to JDD.

#### **Conflicts of interest**

All authors declared that there are no conflicts of interest.

#### Ethical approval and consent to participate

Not applicable.

#### **Consent for publication**

Not applicable.

#### Copyright

© The Author(s) 2022.

#### REFERENCES

- 1. Petrick JL, Florio AA, Znaor A, et al. International trends in hepatocellular carcinoma incidence, 1978-2012. *Int J Cancer* 2020;147:317-30. DOI PubMed PMC
- 2. Bray F, Ferlay J, Soerjomataram I, Siegel RL, Torre LA, Jemal A. Global cancer statistics 2018: GLOBOCAN estimates of incidence and mortality worldwide for 36 cancers in 185 countries. *CA Cancer J Clin* 2018;68:394-424. DOI PubMed
- McGlynn KA, Petrick JL, El-Serag HB. Epidemiology of hepatocellular carcinoma. *Hepatology* 2021;73 Suppl 1:4-13. DOI PubMed PMC
- 4. Mittal S, El-Serag HB. Epidemiology of hepatocellular carcinoma: consider the population. *J Clin Gastroenterol* 2013;47 Suppl:S2-6. DOI PubMed PMC
- 5. Kew MC. Hepatocellular carcinoma: epidemiology and risk factors. J Hepatocell Carcinoma 2014;1:115-25. DOI PubMed PMC
- 6. Mazzaferro V, Regalia E, Doci R, et al. Liver transplantation for the treatment of small hepatocellular carcinomas in patients with cirrhosis. *N Engl J Med* 1996;334:693-9. DOI PubMed
- 7. Marrero JA, Kulik LM, Sirlin CB, et al. Diagnosis, staging, and management of hepatocellular carcinoma: 2018 practice guidance by the american association for the study of liver diseases. *Hepatology* 2018;68:723-50. DOI PubMed
- 8. Cheung TT, Poon RT, Yuen WK, et al. Long-term survival analysis of pure laparoscopic versus open hepatectomy for hepatocellular carcinoma in patients with cirrhosis: a single-center experience. *Ann Surg* 2013;257:506-11. DOI PubMed
- 9. Vitale A, Peck-Radosavljevic M, Giannini EG, et al. Personalized treatment of patients with very early hepatocellular carcinoma. *J Hepatol* 2017;66:412-23. DOI PubMed
- 10. Roayaie S, Schwartz JD, Sung MW, et al. Recurrence of hepatocellular carcinoma after liver transplant: patterns and prognosis. *Liver Transpl* 2004;10:534-40. DOI PubMed
- 11. Halazun KJ, Najjar M, Abdelmessih RM, et al. Recurrence after liver transplantation for hepatocellular carcinoma: a new MORAL to the story. *Ann Surg* 2017;265:557-64. DOI PubMed
- 12. de'Angelis N, Landi F, Carra MC, Azoulay D. Managements of recurrent hepatocellular carcinoma after liver transplantation: a

systematic review. World J Gastroenterol 2015;21:11185-98. DOI PubMed PMC

- Bodzin AS, Lunsford KE, Markovic D, Harlander-Locke MP, Busuttil RW, Agopian VG. Predicting mortality in patients developing recurrent hepatocellular carcinoma after liver transplantation: impact of treatment modality and recurrence characteristics. *Ann Surg* 2017;266:118-25. DOI PubMed
- 14. Guerrini GP, Berretta M, Tarantino G, et al. Multimodal oncological approach in patients affected by recurrent hepatocellular carcinoma after liver transplantation. *Eur Rev Med Pharmacol Sci* 2017;21:3421-35. PubMed
- 15. Couzin J. Cancer immunotherapy. Select T cells, given space, shrink tumors. Science 2002;297:1973. DOI PubMed
- Mariotto AB, Yabroff KR, Shao Y, Feuer EJ, Brown ML. Projections of the cost of cancer care in the United States: 2010-2020. J Natl Cancer Inst 2011;103:117-28. DOI PubMed PMC
- Cheng A, Kang Y, Chen Z, et al. Efficacy and safety of sorafenib in patients in the Asia-Pacific region with advanced hepatocellular carcinoma: a phase III randomised, double-blind, placebo-controlled trial. *Lancet Oncol* 2009;10:25-34. DOI PubMed
- Llovet JM, Ricci S, Mazzaferro V, et al; SHARP Investigators Study Group. Sorafenib in advanced hepatocellular carcinoma. N Engl J Med 2008;359:378-90. DOI
- Lué A, Serrano MT, Bustamante FJ, et al. Neutrophil-to-lymphocyte ratio predicts survival in European patients with hepatocellular carcinoma administered sorafenib. Oncotarget 2017;8:103077-86. DOI PubMed PMC
- 20. Sultan A, Anugwom CM, Wondifraw Z, Braimoh GA, Bane A, Debes JD. Single center analysis of therapy and outcomes of hepatocellular carcinoma in Sub-Saharan Africa. *Expert Rev Gastroenterol Hepatol* 2020;14:1007-11. DOI PubMed PMC
- Wilhelm SM, Carter C, Tang L, et al. BAY 43-9006 exhibits broad spectrum oral antitumor activity and targets the RAF/MEK/ERK pathway and receptor tyrosine kinases involved in tumor progression and angiogenesis. *Cancer Res* 2004;64:7099-109. DOI PubMed
- 22. Bruix J, Qin S, Merle P, et al. Regorafenib for patients with hepatocellular carcinoma who progressed on sorafenib treatment (RESORCE): a randomised, double-blind, placebo-controlled, phase 3 trial. *Lancet* 2017;389:56-66. DOI PubMed
- Abou-Alfa GK, Meyer T, Cheng AL, et al. Cabozantinib in patients with advanced and progressing hepatocellular carcinoma. N Engl J Med 2018;379:54-63. DOI PubMed PMC
- 24. Kudo M, Finn RS, Qin S, et al. Lenvatinib versus sorafenib in first-line treatment of patients with unresectable hepatocellular carcinoma: a randomised phase 3 non-inferiority trial. *Lancet* 2018;391:1163-73. DOI PubMed
- 25. Zhu AX, Park JO, Ryoo B, et al. Ramucirumab versus placebo as second-line treatment in patients with advanced hepatocellular carcinoma following first-line therapy with sorafenib (REACH): a randomised, double-blind, multicentre, phase 3 trial. *Lancet Oncol* 2015;16:859-70. DOI PubMed
- Yoong KF, McNab G, Hübscher SG, Adams DH. Vascular adhesion protein-1 and ICAM-1 support the adhesion of tumor-infiltrating lymphocytes to tumor endothelium in human hepatocellular carcinoma. *J Immunol* 1998;160:3978-88. PubMed
- 27. Hui E. Immune checkpoint inhibitors. J Cell Biol 2019;218:740-1. DOI PubMed PMC
- Chen L, Flies DB. Molecular mechanisms of T cell co-stimulation and co-inhibition. *Nat Rev Immunol* 2013;13:227-42. DOI PubMed PMC
- Gutierrez C, McEvoy C, Reynolds D, Nates JL. Toxicity of immunotherapeutic agents. *Crit Care Clin* 2021;37:605-24. DOI PubMed
   El-khoueiry AB, Sangro B, Yau T, et al. Nivolumab in patients with advanced hepatocellular carcinoma (CheckMate 040): an open-
- label, non-comparative, phase 1/2 dose escalation and expansion trial. *Lancet* 2017;389:2492-502. DOI PubMed PMC
- Finn RS, Ryoo BY, Merle P, et al; KEYNOTE-240 investigators. Pembrolizumab as second-line therapy in patients with advanced hepatocellular carcinoma in KEYNOTE-240: a randomized, double-blind, phase III trial. *J Clin Oncol* 2020;38:193-202. DOI PubMed
- 32. Yau T, Park J, Finn R, et al. CheckMate 459: A randomized, multi-center phase III study of nivolumab (NIVO) vs sorafenib (SOR) as first-line (1L) treatment in patients (pts) with advanced hepatocellular carcinoma (aHCC). *Ann Oncol* 2019;30:v874-5. DOI
- Finn RS, Qin S, Ikeda M, et al; IMbrave150 Investigators. Atezolizumab plus bevacizumab in unresectable hepatocellular carcinoma. N Engl J Med 2020;382:1894-905. DOI PubMed
- 34. Ren Z, Fan J, Xu J, et al. LBA2 Sintilimab plus bevacizumab biosimilar vs sorafenib as first-line treatment for advanced hepatocellular carcinoma (ORIENT-32)2. *Ann Oncol* 2020;31:S1287. DOI
- 35. Sangro B, Sarobe P, Hervás-Stubbs S, Melero I. Advances in immunotherapy for hepatocellular carcinoma. *Nat Rev Gastroenterol Hepatol* 2021;18:525-43. DOI PubMed PMC
- 36. Huang H, Lu Y, Zhou T, Gu G, Xia Q. Innate immune cells in immune tolerance after liver transplantation. *Front Immunol* 2018;9:2401. DOI PubMed PMC
- Thomson AW, Knolle PA. Antigen-presenting cell function in the tolerogenic liver environment. *Nat Rev Immunol* 2010;10:753-66. DOI PubMed
- de la Garza RG, Sarobe P, Merino J, et al. Trial of complete weaning from immunosuppression for liver transplant recipients: factors predictive of tolerance. *Liver Transpl* 2013;19:937-44. DOI PubMed
- **39**. Feng S, Bucuvalas JC, Mazariegos GV, et al. Efficacy and safety of immunosuppression withdrawal in pediatric liver transplant recipients: moving toward personalized management. *Hepatology* 2021;73:1985-2004. DOI PubMed
- Starzl TE, Marchioro TL, Vonkaulla KN, Hermann G, Brittain RS, Waddell WR. Homotransplantation of the liver in humans. Surg Gynecol Obstet 1963;117:659-76. PubMed PMC
- Starzl TE, Marchioro TL, Waddell WR. The reversal of rejection in human renal homografts with subsequent development of homograft tolerance. Surg Gynecol Obstet 1963;117:385-95. PubMed PMC
- 42. Eason JD, Loss GE, Blazek J, Nair S, Mason AL. Steroid-free liver transplantation using rabbit antithymocyte globulin induction: results of a prospective randomized trial. *Liver Transpl* 2001;7:693-7. DOI PubMed

- 43. Anugwom CM, Parekh JR, Hwang C, MacConmara M, Lee WM, Leventhal TM. Comparison of clinical outcomes of induction regimens in patients undergoing liver transplantation for acute liver failure. *Liver Transpl* 2021;27:27-33. DOI PubMed
- 44. Cangemi M, Montico B, Faè DA, Steffan A, Dolcetti R. Dissecting the multiplicity of immune effects of immunosuppressive drugs to better predict the risk of de novo malignancies in solid organ transplant patients. *Front Oncol* 2019;9:160. DOI PubMed PMC
- 45. Wai LE, Fujiki M, Takeda S, Martinez OM, Krams SM. Rapamycin, but not cyclosporine or FK506, alters natural killer cell function. *Transplantation* 2008;85:145-9. DOI PubMed PMC
- 46. Colic M, Stojic-Vukanic Z, Pavlovic B, Jandric D, Stefanoska I. Mycophenolate mofetil inhibits differentiation, maturation and allostimulatory function of human monocyte-derived dendritic cells. *Clin Exp Immunol* 2003;134:63-9. DOI PubMed PMC
- 47. Bhat M, Mara K, Dierkhising R, Watt KD. Gender, race and disease etiology predict de novo malignancy risk after liver transplantation: insights for future individualized cancer screening guidance. *Transplantation* 2019;103:91-100. DOI PubMed
- 48. Mathur A, Franco ES, Leone JP, et al. Obesity portends increased morbidity and earlier recurrence following liver transplantation for hepatocellular carcinoma. *HPB (Oxford)* 2013;15:504-10. DOI PubMed PMC
- 49. Liang W, Wang D, Ling X, et al. Sirolimus-based immunosuppression in liver transplantation for hepatocellular carcinoma: a metaanalysis. *Liver Transpl* 2012;18:62-9. DOI PubMed
- 50. Jiang Y, Villeneuve PJ, Fenton SS, Schaubel DE, Lilly L, Mao Y. Liver transplantation and subsequent risk of cancer: findings from a Canadian cohort study. *Liver Transpl* 2008;14:1588-97. DOI PubMed
- 51. Haagsma EB, Hagens VE, Schaapveld M, et al. Increased cancer risk after liver transplantation: a population-based study. *J Hepatol* 2001;34:84-91. DOI PubMed
- 52. Sapisochin G, Goldaracena N, Astete S, et al. Benefit of treating hepatocellular carcinoma recurrence after liver transplantation and analysis of prognostic factors for survival in a large Euro-American series. *Ann Surg Oncol* 2015;22:2286-94. DOI PubMed
- 53. Schlitt HJ, Neipp M, Weimann A, et al. Recurrence patterns of hepatocellular and fibrolamellar carcinoma after liver transplantation. J Clin Oncol 1999;17:324-31. DOI PubMed
- 54. Gomez-Martin C, Bustamante J, Castroagudin JF, et al. Efficacy and safety of sorafenib in combination with mammalian target of rapamycin inhibitors for recurrent hepatocellular carcinoma after liver transplantation. *Liver Transpl* 2012;18:45-52. DOI PubMed
- Haanen JBAG, Carbonnel F, Robert C, et al; ESMO Guidelines Committee. Management of toxicities from immunotherapy: ESMO Clinical Practice Guidelines for diagnosis, treatment and follow-up. *Ann Oncol* 2017;28:iv119-42. DOI PubMed
- 56. Biondani P, De Martin E, Samuel D. Safety of an anti-PD-1 immune checkpoint inhibitor in a liver transplant recipient. *Ann Oncol* 2018;29:286-7. DOI PubMed
- 57. De Toni EN, Gerbes AL. Tapering of immunosuppression and sustained treatment with nivolumab in a liver transplant recipient. *Gastroenterology* 2017;152:1631-3. DOI
- 58. Anugwom C, Leventhal T. Nivolumab-induced autoimmune-like cholestatic hepatitis in a liver transplant recipient. ACG Case Rep J 2020;7:e00416. DOI PubMed PMC
- 59. Friend BD, Venick RS, McDiarmid SV, et al. Fatal orthotopic liver transplant organ rejection induced by a checkpoint inhibitor in two patients with refractory, metastatic hepatocellular carcinoma. *Pediatr Blood Cancer* 2017;64:e26682. DOI PubMed
- 60. Owoyemi I, Vaughan LE, Costello CM, et al. Clinical outcomes of solid organ transplant recipients with metastatic cancers who are treated with immune checkpoint inhibitors: a single-center analysis. *Cancer* 2020;126:4780-7. DOI PubMed PMC
- 61. Wang TF, Khorana AA, Carrier M. Thrombotic complications associated with immune checkpoint inhibitors. *Cancers (Basel)* 2021;13:4606. DOI PubMed PMC
- 62. Moik F, Chan WE, Wiedemann S, et al. Incidence, risk factors, and outcomes of venous and arterial thromboembolism in immune checkpoint inhibitor therapy. *Blood* 2021;137:1669-78. DOI PubMed PMC
- 63. López-Cortés A, Abarca E, Silva L, et al. Identification of key proteins in the signaling crossroads between wound healing and cancer hallmark phenotypes. *Sci Rep* 2021;11:17245. DOI PubMed PMC
- 64. Elias AW, Kasi PM, Stauffer JA, et al. The feasibility and safety of surgery in patients receiving immune checkpoint inhibitors: a retrospective study. *Front Oncol* 2017;7:121. DOI PubMed PMC
- 65. Sun J, Kirichenko DA, Chung JL, et al. Perioperative outcomes of melanoma patients undergoing surgery after receiving immunotherapy or targeted therapy. *World J Surg* 2020;44:1283-93. DOI PubMed
- 66. Abdel-Wahab N, Safa H, Abudayyeh A, et al. Checkpoint inhibitor therapy for cancer in solid organ transplantation recipients: an institutional experience and a systematic review of the literature. *J Immunother Cancer* 2019;7:106. DOI PubMed PMC
- 67. Gassmann D, Weiler S, Mertens JC, et al. Liver allograft failure after nivolumab treatment-a case report with systematic literature research. *Transplant Direct* 2018;4:e376. DOI PubMed PMC
- 68. Kumar V, Shinagare AB, Rennke HG, et al. The safety and efficacy of checkpoint inhibitors in transplant recipients: a case series and systematic review of literature. *Oncologist* 2020;25:505-14. DOI PubMed PMC
- 69. Blazar BR, Carreno BM, Panoskaltsis-Mortari A, et al. Blockade of programmed death-1 engagement accelerates graft-versus-host disease lethality by an IFN-gamma-dependent mechanism. *J Immunol* 2003;171:1272-7. DOI PubMed
- Munker S, De Toni EN. Use of checkpoint inhibitors in liver transplant recipients. United European Gastroenterol J 2018;6:970-3. DOI PubMed PMC
- Chen GH, Wang GB, Huang F, et al. Pretransplant use of toripalimab for hepatocellular carcinoma resulting in fatal acute hepatic necrosis in the immediate postoperative period. *Transpl Immunol* 2021;66:101386. DOI PubMed
- Tabrizian P, Florman SS, Schwartz ME. PD-1 inhibitor as bridge therapy to liver transplantation? *Am J Transplant* 2021;21:1979-80. DOI PubMed
- 73. Qiao ZY, Zhang ZJ, Lv ZC, et al. Neoadjuvant programmed cell death 1 (PD-1) inhibitor treatment in patients with hepatocellular

carcinoma before liver transplant: a cohort study and literature review. Front Immunol 2021;12:653437. DOI PubMed PMC

- 74. DeLeon TT, Salomao MA, Aqel BA, et al. Pilot evaluation of PD-1 inhibition in metastatic cancer patients with a history of liver transplantation: the Mayo Clinic experience. *J Gastrointest Oncol* 2018;9:1054-62. DOI PubMed PMC
- Dueland S, Guren TK, Boberg KM, et al. Acute liver graft rejection after ipilimumab therapy. Ann Oncol 2017;28:2619-20. DOI PubMed
- 76. Herbaux C, Gauthier J, Brice P, et al. Efficacy and tolerability of nivolumab after allogeneic transplantation for relapsed Hodgkin lymphoma. *Blood* 2017;129:2471-8. DOI PubMed
- 77. Lechler RI, Sykes M, Thomson AW, Turka LA. Organ transplantation--how much of the promise has been realized? *Nat Med* 2005;11:605-13. DOI
- 78. Lei H, Reinke P, Volk HD, Lv Y, Wu R. Mechanisms of immune tolerance in liver transplantation-crosstalk between alloreactive T cells and liver cells with therapeutic prospects. *Front Immunol* 2019;10:2667. DOI PubMed PMC
- 79. Du X, Chang S, Guo W, Zhang S, Chen ZK. Progress in liver transplant tolerance and tolerance-inducing cellular therapies. *Front Immunol* 2020;11:1326. DOI PubMed PMC
- Varkaris A, Lewis DW, Nugent FW. Preserved liver transplant after PD-1 pathway inhibitor for hepatocellular carcinoma. Am J Gastroenterol 2017;112:1895-6. DOI PubMed
- 81. Hua H, Kong Q, Zhang H, Wang J, Luo T, Jiang Y. Targeting mTOR for cancer therapy. *J Hematol Oncol* 2019;12:71. DOI PubMed PMC
- 82. Zheng Y, Jiang Y. mTOR inhibitors at a glance. Mol Cell Pharmacol 2015;7:15-20. PubMed PMC
- 83. Tsung I, Worden FP, Fontana RJ. A pilot study of checkpoint inhibitors in solid organ transplant recipients with metastatic cutaneous squamous cell carcinoma. *Oncologist* 2021;26:133-8. DOI PubMed PMC
- Rao RD, Buckner JC, Sarkaria JN. Mammalian target of rapamycin (mTOR) inhibitors as anti-cancer agents. *Curr Cancer Drug Targets* 2004;4:621-35. DOI PubMed
- 85. Smedman TM, Line PD, Guren TK, Dueland S. Graft rejection after immune checkpoint inhibitor therapy in solid organ transplant recipients. *Acta Oncol* 2018;57:1414-8. DOI PubMed
- 86. Nguyen LS, Ortuno S, Lebrun-Vignes B, et al. Transplant rejections associated with immune checkpoint inhibitors: a pharmacovigilance study and systematic literature review. *Eur J Cancer* 2021;148:36-47. DOI PubMed
- Kittai AS, Oldham H, Cetnar J, Taylor M. Immune checkpoint inhibitors in organ transplant patients. *J Immunother* 2017;40:277-81. DOI PubMed
- Ros J, Matos I, Martin-Liberal J. Immunotherapy in organ-transplanted cancer patients: efficacy and risk of organ rejection. Ann Oncol 2019;30:1173-7. DOI PubMed
- Tanaka K, Albin MJ, Yuan X, et al. PDL1 is required for peripheral transplantation tolerance and protection from chronic allograft rejection. *J Immunol* 2007;179:5204-10. DOI PubMed PMC
- 90. Au KP, Chok KSH. Immunotherapy after liver transplantation: where are we now? *World J Gastrointest Surg* 2021;13:1267-78. DOI PubMed PMC
- 91. Gao H, Li K, Tu H, et al. Development of T cells redirected to glypican-3 for the treatment of hepatocellular carcinoma. *Clin Cancer Res* 2014;20:6418-28. DOI PubMed
- 92. Jiang Z, Jiang X, Chen S, et al. Anti-GPC3-CAR T cells suppress the growth of tumor cells in patient-derived xenografts of hepatocellular carcinoma. *Front Immunol* 2016;7:690. DOI PubMed PMC
- 93. Tan AT, Yang N, Lee Krishnamoorthy T, et al. Use of expression profiles of HBV-DNA integrated into genomes of hepatocellular carcinoma cells to select T cells for immunotherapy. *Gastroenterology* 2019;156:1862-76.e9. DOI PubMed
- 94. Hafezi M, Tan A, Bertoletti A. Personalized armored TCR-redirected T cell therapy for liver/organ transplant with recurrent cancer. *Cells* 2021;10:1861. DOI PubMed PMC
- 95. Qasim W, Brunetto M, Gehring AJ, et al. Immunotherapy of HCC metastases with autologous T cell receptor redirected T cells, targeting HBsAg in a liver transplant patient. *J Hepatol* 2015;62:486-91. DOI PubMed
- Tagliamonte M, Petrizzo A, Mauriello A, Tornesello ML, Buonaguro FM, Buonaguro L. Potentiating cancer vaccine efficacy in liver cancer. *Oncoimmunology* 2018;7:e1488564. DOI PubMed PMC
- 97. Mizukoshi E, Nakamoto Y, Tsuji H, Yamashita T, Kaneko S. Identification of alpha-fetoprotein-derived peptides recognized by cytotoxic T lymphocytes in HLA-A24+ patients with hepatocellular carcinoma. *Int J Cancer* 2006;118:1194-204. DOI PubMed
- 98. Samson A, Bentham MJ, Scott K, et al. Oncolytic reovirus as a combined antiviral and anti-tumour agent for the treatment of liver cancer. *Gut* 2018;67:562-73. DOI PubMed PMC