Tanos et al. Mini-invasive Surg 2020;4:39 **DOI:** 10.20517/2574-1225.2019.59

**Original Article** 

**Open Access** 



# **Endometrioma surgery and possibilities of early disease control**

Vasilios Tanos<sup>1,2</sup>, Elsie Sowah<sup>3</sup>

<sup>1</sup>University of Nicosia Medical School, Nicosia 2408, Cyprus.

Correspondence to: Prof. Vasilios Tanos, Aretaieo Hospital, 55-57 Andreas Avraamides, Strovolos, 2024, Nicosia, Cyprus. E-mail: v.tanos@aretaeio.com

**How to cite this article**: Tanos V, Sowah E. Endometrioma surgery and possibilities of early disease control. *Mini-invasive Surg* 2020;4:39. http://dx.doi.org/10.20517/2574-1225.2019.59

**Received**: 15 Dec 2019 **First Decision**: 24 Feb 2020 **Revised**: 13 Apr 2020 **Accepted**: 29 Apr 2020 **Published**: 24 Jun 2020

Science Editor: Simone Ferrero Copy Editor: Jing-Wen Zhang Production Editor: Jing Yu

#### **Abstract**

Aim: The purpose of this study is to investigate the efficacy of surgical management in ovarian endometrioma for early disease control and long-term fertility preservation in adolescents and women of very young age. A history of cyclic pains in adolescents is highly associated with endometriosis. Sonography enables the diagnosis of small endometriomas 1-2 cm in diameter. Although it is obvious that the risk of damage to normal ovarian tissue is diminished when operating and removing a 2 cm endometrioma, it is not approved since there are currently no tools available to identify at-risk patients. Additionally, performing laparoscopic surgery with 5 mm instruments in patients with small endometriomas will likely cause more harm than benefit.

**Methods**: A literature review was performed using key words for endometrioma surgery, *in vitro* fertilization (IVF), implantation rate, pregnancy rate and adolescents. The pros and cons of surgical removal prior to assisted reproductive therapy (ART), outcomes of endometrioma surgical treatment before IVF, and current recommendations for endometrioma removal were investigated.

**Results**: The total patient population from articles supporting removal of endometrioma before assisted reproductive therapy and evidence against were 30,741 and 9983 respectively. However, the only study reporting a statistically significant result found an 8.2% implantation rate for the surgical removal group vs. 12% in the direct-to-IVF group, and 14.9% pregnancy rate in the surgical removal group vs. 24.9% in the direct-to-IVF group. Damage to ovarian reserve and function due to surgery is exacerbated by large cyst size, stripping of the

© The Author(s) 2020. **Open Access** This article is licensed under a Creative Commons Attribution 4.0 International License (https://creativecommons.org/licenses/by/4.0/), which permits unrestricted use,

sharing, adaptation, distribution and reproduction in any medium or format, for any purpose, even commercially, as long as you give appropriate credit to the original author(s) and the source, provide a link to the Creative Commons license, and indicate if changes were made.





<sup>&</sup>lt;sup>2</sup>Department of Obstetrics and Gynaecology, Aretaieo Hospital, Strovolos, Nicosia 2024, Cyprus.

<sup>&</sup>lt;sup>3</sup>St. George's, University of London, London, SW17 ORE United Kingdom

pseudocapsule and older age. Larger endometrioma, ablation of the endometrioma base and younger age are associated with higher recurrence rate.

**Conclusion**: The patient's age, in addition to the size and type of endometrioma, can direct and indicate the timing of surgical management. Bilateral endometriomas and those larger than 7 cm are associated with more damage to ovarian reserve due to disease and surgery, as compared with unilateral lesions and those smaller than 7 cm. Highrisk adolescents and very young women seeking fertility treatment can thus benefit from an early diagnosis of endometrioma. Treatment by trans vaginal hydro-laparoscopy of selected cases can probably be suggested for the treatment of small endometriomas, since 5fr instruments are used following microsurgery principles. Therefore, an early diagnosis of endometrioma, especially in young patients, must be encouraged, improved and standardized, through stepwise clinical reasoning and diagnostic testing.

Keywords: Endometriosis, endometrioma, assisted reproductive therapy, in vitro fertilization, surgery, adolescents

## INTRODUCTION

Endometriomas affect 17%-44% of women with endometriosis<sup>[1]</sup>. Approximately 17% of women suffering from infertility are diagnosed with an endometrioma <sup>[2]</sup>. The pathogenesis of endometrioma is characterized by sequential and progressive damage of healthy ovarian tissue. During menses, the implantation of regurgitated endometrial cells on the ovarian surface (via tubal lumen) causes a series of biochemical reactions including persistent inflammation, bleeding (at the implantation site) and invagination of the ovarian cortex, adhesions, cystic formations, tissue alterations and deformity<sup>[3]</sup>. Invagination of the ovarian cortex secondary to metaplasia of celomic epithelium in the context of cortical inclusion cysts has also been proposed as a possible mechanism of endometrioma formation<sup>[4]</sup>. Hence, the endometrioma pseudocapsule itself is ovarian epithelium containing follicular structures and oocytes. Upon opening the endometrioma after irrigation, endoscopic imaging reveals pinkish tissue that is the ovarian epithelium. The ovarian tissue that is identifiable during endoscopic imaging is thus embedded with endometriotic cells that can continue to proliferate and migrate even, if not destroyed<sup>[5]</sup>.

In addition, ovarian endometriosis, is a marker of more significant pelvic and intestinal endometriotic lesions<sup>[6]</sup>. Despite the fact that the diagnosis of an endometrioma can be done by transvaginal ultrasound examination at a very early stage, the identification of patients who will deteriorate through development of larger endometriomas remains a major challenge.

Although cyclic pelvic pain, dyspareunia, bleeding, dysuria and/or infertility are the common presentations, symptoms do not indicate the extent and/or progression of the disease. Endometriosis awareness among general practitioners and the public is still very poor. Misdiagnosis and under-treatment occur not infrequently. As a result, endometriomas are often diagnosed when the cyst is very large, and/or the disease has reached an advanced stage - this is especially the case among adolescent women<sup>[7]</sup>. Hence, many infertility patients present with endometrioma and tubal factor problems with an indication for *in vitro* fertilization (IVF) treatment.

A systematic review of the literature was performed to identify the course of action in treating endometriomas prior to IVF. In addition, 9 current guidelines by international gynecological societies were used as a tool to guide identification of the current gaps in research and evidence for clinical practice. Research was also focused on the pros and cons, as well as outcomes of surgical treatment for endometrioma before IVF. Based on the evidence and conclusions of our research, an algorithm for the management options in endometrioma prior to IVF is proposed.

#### **METHODS**

#### **Materials**

A literature review of internet/online databases and formal papers and presentations was performed. Internet-based resources included the following: (1) search engines: Google and Google Scholar; (2) research databases: PubMed and Ovid Embase; (3) library database: St. George's University of London Hunter Database. Numerous scientific journals both print- and web-based were accessed through these databases. Main titles included: Fertility & Sterility, American Journal of Obstetrics & Gynecology, European Journal of Obstetrics & Gynecology & Reproductive Biology, Reproductive BioMedicine Online, Human Reproduction, and PlosOne.

#### Methods

Core search terms were: "ovarian endometrioma", "endometrioma + surgery", "endometrioma + surgery + IVF", "endometrioma + Assisted Reproductive Therapy (ART)". Additional search terms were: "ovarian endometrioma + adolescent", "ovarian endometrioma + surgery", "ovarian endometrioma + adolescent + surgery" and "ovarian endometrioma + adolescent + IVF + surgery". PubMed was used as the primary source of literature due to highest yield of relevant material.

Initial results were further filtered by publication date within 10 years. For the "ovarian endometrioma + adolescent" search, the filter was limited to 5 years as this is a more specific and contemporary research area, with the aim of amassing only the most relevant and current literature. From the final 180 articles, titles and publication dates were used to further distinguish relevant literature and isolate prospective studies. Additional filters were applied to focus on adolescents. Figure 1 outlines the database search process carried out.

A total of 33 articles matching our search criteria were analyzed and categorized into pro/con of endometrioma surgery prior to IVF depending on the evidence presented.

Fourteen articles provided evidence in support of surgical removal of endometriomas prior to ART. There were two retrospective case-control studies, two retrospective cohort studies and one retrospective analysis. Additionally, there was one committee opinion, one scientific impact paper, one pooled analysis, one literature review, one systematic review and two meta-analyses. Notably there were only two prospective studies - a prospective cohort study and a prospective randomized study [Table 1].

Nineteen articles provided evidence against removal. There were seven retrospective studies and six prospective studies. Additionally, there were two meta-analyses, two literature reviews, one systematic review and one scientific impact paper [Table 2].

Five articles provided evidence for both pros and cons of removal of endometrioma prior to IVF, with a combined total patient population of 6088<sup>[8-12]</sup>. In seven studies, the research design, number of patients and characteristics, and results extraction were not clear and thus, excluded from our calculations.

For analysis of current evidence on implantation and pregnancy rates between surgical removal of endometrioma and no surgery prior to IVF, only four studies matched the selection criteria. The following exclusion criteria were applied to the search: (1) sample population: women with endometrioma; intervention group: women having surgical treatment prior to IVF; and control group: women with unremoved endometrioma going into IVF; (2) primary outcomes: implantation rate and pregnancy rate; (3) interventional studies (no review papers); and (4) publication date within last 10 years. An exception was made to the fourth criteria in order to include Wong *et al.*<sup>[13]</sup> and Garcia-Velasco *et al.*<sup>[14]</sup>. The publication date criteria resulted in many relevant studies being excluded. Among the four studies selected, two were retrospective case-control studies<sup>[14,15]</sup> and the other two were retrospective cohort studies<sup>[13,16]</sup>.

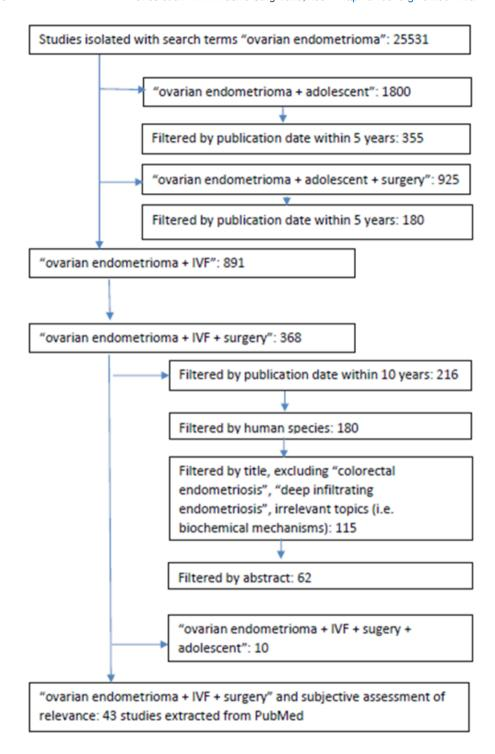

**Figure 1**. Methodology used to isolate relevant articles on endometrioma surgery prior to IVF and endometrioma surgery in adolescents. IVF: *in vitro* fertilization

Results for the additional investigation into adolescent endometrioma revealed nine relevant articles. Among these articles, three of these were international guidelines, three were review articles, two were retrospective cohort studies, and one was a retrospective case-control study.

Table 1. Pros of surgical removal of endometriomas before ART

Benefits of endometrioma excision prior to IVF	n	Types of Study	Ref.
Risk of ruptured endometrioma, abscess, infection, progression of endometriosis, contamination with endometrioma content	-	Systematic review Committee opinion	Somigliana et al. <sup>[17]</sup> ASRM <sup>[18]</sup>
Contamination of follicular fluid with endometrioma contents can affect IVF outcome	314	Retrospective, case-control study	Benaglia et al.[19]
Removal of large (5 cm) endometriomas improves follicular production and number of oocytes retrieved during IVF	26	Retrospective analysis study	Ferrero et al. <sup>[20]</sup>
Removal of large > 4 cm endometriomas can improve fertility outcomes	-	Committee opinion	ASRM <sup>[18]</sup>
Surgical removal of endometriomas > 4 cm increases pregnancy rate and decreases rate of endometrioma recurrence	-	Literature review	Rizk <i>et al</i> . <sup>[21]</sup>
Lower mean oocyte retrieval and higher cycle cancellation rate during IVF/ICSI in women with endometriomas $\nu s$ . those without	5753 103 64 1039	Meta-analysis Prospective cohort study Retrospective cohort study Meta-analysis	Hamdan <i>et al</i> . <sup>[10]</sup> Ashrafi <i>et al</i> . <sup>[112]</sup> Mao <i>et al</i> . <sup>[11]</sup> Yang <i>et al</i> . <sup>[22]</sup>
No difference in fertilization, implantation and pregnancy rates between pre-ICSI endometrioma surgery and control groups	99	Prospective randomized study	Demirol et al.[23]
Higher live birth rate post-IVF in patients without endometrioma $\emph{vs}$ . those with	61	Retrospective cohort study	Benaglia <i>et al</i> . <sup>[64]</sup>
Implantation rate lower in women with endometrioma as small as 0.25 mm $\nu s$ . women with simple ovarian cyst	168	Retrospective case-control study	Kumbak et al. <sup>[9]</sup>
Surgical removal avoids risk of malignancy associated with endometrioma	- 23,114	Scientific impact paper Pooled analysis of case-control studies	Jayaprakasan <i>et al</i> . <sup>[8]</sup> Pearce <i>et al</i> . <sup>[24]</sup>

ASRM: American Society for Reproductive Medicine; IVF: in vitro fertilization; ART: assisted reproductive therapy; ICSI: intracytoplasmic sperm injection

Table 2. Cons of surgical removal of endometriomas before ART

Disadvantages of endometrioma excision prior to IVF	n	Types of Study	Ref.
1642 Retrospective analysis 60 Prospective cohort study 291 Meta-analysis 5753 Meta-analysis		Scientific impact paper Prospective case-control study Retrospective analysis Prospective cohort study Meta-analysis	Bongioanni et al. <sup>(15)</sup> Jayaprakasan et al. <sup>(8)</sup> Turkcuoglu and Melekoglu <sup>(27)</sup> Hwu et al. <sup>(25)</sup> Uncu et al. <sup>(26)</sup> Raffi et al. <sup>(28)</sup> Hamdan et al. <sup>(10)</sup> Somigliana et al. <sup>(29)</sup>
Decreased post-surgery pregnancy rates $\ensuremath{\emph{vs}}$ other types of endometriosis	359	Retrospective observational cohort study	Maignien <i>et al</i> . <sup>[33]</sup>
Laparoscopic removal reduces ovarian reserve (low AMH) and increases FSH	193	Prospective study	Alborzi <i>et al</i> . <sup>[30]</sup>
Excision of endometriomas may remove healthy ovarian tissue	326 59	Retrospective cohort study Prospective study	Perlman and Kjer <sup>[32]</sup> Muzii <i>et al.</i> <sup>[31]</sup>
Lower mean number of oocytes retrieved in women with decreased ovarian reserves caused by endometrioma cystectomy <i>vs.</i> idiopathic	167	Retrospective case-control study	Roustan et al. <sup>[65]</sup>
Lower embryo quality and implantation rates associated with endometriotic cyst presence during IVF, potentially caused by disease itself $\nu s$ . the cystic mass	168	Retrospective case-control comparative study	Kumbak <i>et al</i> . <sup>[9]</sup>
Requirement of higher doses of gonadotrophins for ovarian stimulation post-surgical removal	- 99	Scientific impact paper Randomized control trial	Jayaprakasan <i>et al</i> . <sup>[8]</sup> Demirol <i>et al</i> . <sup>[23]</sup>
Ovarian responsiveness and oocyte quality did not significantly differ between endometrioma and non-endometrioma in women undergoing IVF	29	Prospective observational study	Filippi et al. <sup>[34]</sup>
Oocyte quality unimproved after surgery	-	Literature review	Ruiz-Flores and Garcia- Velasco <sup>[35]</sup>
Presence of endometrioma in controlled ovarian hyperstimulation is not associated with reduced absolute quantity of oocytes retrieved from the affected ovary	243	Retrospective case-control study (unilateral endometrioma)	Almog <i>et al</i> . <sup>[39]</sup>
Endometrial receptivity similar in both endometrioma and control groups; no significant impact on implantation, pregnancy rates	103	Prospective cohort study (unilateral/bilateral, < 3 cm)	Ashrafi <i>et al</i> . <sup>[12]</sup>

IVF: in vitro fertilization; ART: assisted reproductive technology; AMH: anti-Mullerian hormone; FSH: follicle-stimulating hormone

## **RESULTS**

# Pros and cons of surgical removal of endometrioma prior to IVF

The total population across both pro/con, including control and study patients was 40,724.

Pros of surgical removal of endometrioma prior to IVF

The total patient population of articles supporting removal of endometrioma before ART was 30,741. Table 1 summarizes the "pros" of surgical removal of endometrioma prior to IVF according to current evidence.

Three articles provided evidence that removal of endometriomas reduces the risk of abscess and infection. The risk of endometrioma rupture with or without pelvic abscess development is supported by five studies within the systematic review carried out by Somigliana *et al.*<sup>[17]</sup>. The American Society of Reproductive Medicine committee opinion<sup>[18]</sup> reports that this rupture may result in abscesses, infection and further progression of endometriosis as well as contamination of the ovary or peritoneum with endometrioma content. Contamination of follicular fluid via accidental aspiration of endometrioma contents, which occurred in 19/314 total patients (6.1%), resulted in lower adjusted clinical pregnancy (0.63; 95%CI: 0.49-0.87, P = 0.005) and live birth RRs (0.60; 95%CI: 0.51-0.86, P = 0.003) amongst the exposed and control groups respectively<sup>[19]</sup>.

Ten articles, with a combined total patient population of 7313, provided evidence that removal of endometriomas prior to IVF may improve IVF outcomes as measured by the increase in follicular production, oocyte retrieval, fertilization, implantation, and pregnancy rates, and reduced cycle cancellation rates. Three studies found that the removal of large endometriomas improves IVF outcomes [15,20,21]. One study found that, among patients with unilateral endometriomas measuring > 5 cm, the differences in IVF outcomes between the ovary with endometrioma and the healthy ovary were as follows: (1) less follicles produced in the ovary with endometrioma vs. healthy ovary (total number of follicles: 2.6 +/- 1.3 and 4.8 +/- 2.0, respectively; P < 0.0001); (2) less total number of retrieved oocytes (2.0 +/- 1.2 and 4.2 +/- 1.7 respectively;  $P \le 0.01$ ); and (3) less number of oocytes retrieved which were suitable for fertilization (0.5 +/- 1.1 and 3.3 +/- 1.5 respectively;  $P \le 0.01$ ) [20]. Four studies, including a combined total of 6895 patients, demonstrated a lower mean oocyte retrieval during IVF/intracytoplasmic sperm injection (ICSI) in women with endometriomas compared to normal [Standardized Mean Difference = -0.23 (95%CI: -0.37 to  $[-0.10]^{[10]}$ ,  $(6.6 \pm 3.74 \text{ vs. } 10.4 \pm 5.25; P < 0.001)^{[12]}$ ,  $(5.7 \pm 3.1 \text{ vs. } 10.4 \pm 4.4; P < 0.05)^{[11]}$ , (Mean Difference = -1.50; 95%CI: -2.84 to -0.15, P = 0.03) Among 64 total patients undergoing IVF, comparing 32 cases of endometrioma and 32 tubal-associated cases, there was a higher cycle cancellation rate amongst patients with endometrioma (18.3% and 1.7%, respectively; P < 0.05) One study compared IVF outcomes in 85 patients with endometriomas measuring 10-50 mm vs. 83 patients with simple ovarian cysts measuring 10-35 mm, found lower implantation rates in women with endometriomas compared to the cyst group (13.9 and 16.4, respectively; P = 0.03) [9]. A randomized control study of 99 patients with endometriomas, randomized to ovarian endometrioma cystectomy pre-ICSI or no surgery, found no statistically significant difference in fertilization (86% and 88%, respectively), implantation (16.5% and 18.5%, respectively) and pregnancy rates (34% and 38%, respectively) between pre-ICSI surgery and control groups [23].

Two articles, with a combined patient population of 23,114, provided evidence that the removal of endometriomas can also help in the diagnosis of malignancy at an early stage. The lifetime probability of developing ovarian cancer increases from 1% to 2% in the presence of endometriomas<sup>[8]</sup>. In their pooled analysis of case-control studies, covering a total patient population of 23,114, Pearce *et al.*<sup>[24]</sup> found that endometriosis is associated with increased risk for clear-cell (OR: 3.05; P < 0.0001), low-grade serous (OR: 2.11; P < 0.0001) and endometrioid invasive (OR: 2.04; P < 0.0001) ovarian cancers.

Cons of surgical removal of endometriomas

The total patient population of articles providing evidence against the benefit of endometrioma surgery before ART was 9983. Table 2 summarizes the "cons" of surgical removal of endometriomas prior to IVF according to current evidence.

Evidence that surgical removal of endometriomas damages ovarian reserve and function - reduced ovarian reserve, increased gonadotropin stimulation, lower embryo transfer, implantation and pregnancy rates, increased risk of cycle cancellation - was provided by 16 articles, with a total patient population of 9603. Eight studies provided evidence that surgical removal of endometriomas negatively affects ovarian reserve. These eight studies included a mix of retrospective [15,25], prospective [26,27], meta-analysis/systematic review<sup>[10,28,29]</sup> and the Royal College of Obstetricians and Gynaecologists scientific impact paper<sup>[8]</sup>. Among 1642 women with infertility across three age groups (< 30, 31-35, < 36), there was a lower anti-Mullerian hormone (AMH) in patients with previous endometrioma cystectomy (1.23 +/- 0.15) as compared to patients with endometriomas > 3 cm (2.22 +/- 0.23) and patients with non-endometrioma causes of infertility (3.08 +/- 0.1)  $(P < 0.0001)^{[25]}$ . In the retrospective case-control of 428 women undergoing IVF, of which 142 had *in situ* endometrioma at the time of IVF, 112 had laparoscopic endometrioma cystectomy pre-IVF and 174 women had tubal infertility, there were higher cycle cancellation rates in the cystectomy group (7.5% in endometrioma in situ, 9.8% in surgery, 2.9% in tubal factor; P < 0.02 [15]. Among 237 patients who were treated for endometriomas via cystectomy, there was a statistically significant decrease in AMH after surgery (mean difference: -1.13 ng/mL; 95%CI: -0.37 to -1.88)<sup>[28]</sup>. Another study of 193 patients with endometriomas undergoing laparoscopic cystectomy showed that the surgical removal of endometrioma results in reduced ovarian reserve (pre-operative AMH was 3.86 +/- 3.58; average post-operative AMH by 9 months was 1.83 +/- 2.06; P < 0.001)<sup>[30]</sup>.

Two studies, with a combined total patient population of 385 women with endometriomas showed that excision may remove healthy ovarian tissue. According to a histological analysis of endometrioma tissue from 59 patients, endometriotic tissue can cover up to 98% of the entire cyst wall (median of 60%) and reach up to 2 mm in depth<sup>[31]</sup>. Furthermore, proportionally more endometrioma cystectomies disclosed ovarian stroma vs. dermoid cystectomies (80.3% and 17.2%, respectively; P < 0.001) [32]. Since their study found higher implantation (28% and 19%, respectively; P = 0.02) and embryo transfer rates (79.7% and 70.7%, respectively; P = 0.03) in women with simple cysts vs. endometrioma, Kumbak et al. [9] proposed that poorer IVF outcomes due to the presence of endometriotic cysts during IVF may be attributable to the disease itself, rather than the cystic mass. Higher doses of gonadotrophin may be required for ovarian stimulation in patients with endometriomas surgically removed pre-IVF vs. patients with intact endometriomas<sup>[8]</sup>. This is supported by data from the RCT of 99 patients with endometriomas, which found that those who had endometriomas surgically removed pre-IVF required more days of stimulation (14.0 +/-2.5, P < 0.001) as compared with those who went directly to IVF (10.8 +/- 2.6, P < 0.001) A recent retrospective study investigated ART outcomes in endometriomas vs. other types of endometriosis and found that previous endometrioma removal surgery was independently associated with lower pregnancy rates with ART multivariate analysis OR: 0.39 (0.18-0.89; P = 0.16)<sup>[33]</sup>.

Limited benefit of surgery - based on ovarian responsiveness, oocyte quality and endometrial receptivity was reported by four articles with a combined total patient population of 375. A recent prospective study of women with unilateral endometriomas found no difference in: (1) ovarian responsiveness (3.7 +/- 2.4 and 4.1 +/- 1.7; P = 0.54), (2) number of suitable oocytes (3.1 +/- 2.6 and 3.5 +/- 2.3; P = 0.51), (3) number of 'high quality' embryos (1.8 +/- 2.1 and 1.8 +/- 1.4; P = 0.00) and (4) fertilization rate (64% and 64%, P = 0.96) between the affected vs. intact ovary, respectively<sup>[34]</sup>. Additionally, one literature review concluded that despite often lower numbers of oocytes retrieved, oocyte quality remains the same after surgery<sup>[35]</sup>. Finally, one prospective cohort study of 103 patients proposed that endometrial receptivity and accessibility

is similar both in the presence of endometriomas and without. When comparing normal and affected ovaries in patients with unilateral endometriomas, there is no statistical significance in the difference in fertilization rates (72.4% and 69.6%, P = 0.644)<sup>[12]</sup>.

# Surgical removal of endometriomas to improve fertility in the adolescent population

The few international guidelines which explicitly address treatment of adolescent ovarian endometriomas unanimously present a stepwise treatment plan commencing with medical treatment first, followed by surgical management, and finally combination treatment when necessary. The European Society of Human Reproduction and Embryology 2016 guidelines state that laparoscopy may be indicated in adolescents with chronic pelvic pain who do not respond to medical treatment<sup>[36]</sup>. Similarly, in their 2018 statement on adolescent endometrioma, the American College of Obstetricians and Gynecologists recommend conservative surgical treatment, followed by 6 months of GnRH as adjunct treatment if surgical management was inadequate<sup>[37]</sup>. In 2019, the Endometriosis Treatment Italian Club also recommended that laparoscopic surgical treatment of endometriomas in adolescents with moderate-severe dysmenorrhea should not be carried out until medical treatment with estrogen-progestins or progestins has been attempted<sup>[38]</sup>.

Regarding the specific techniques and decision-making for surgical removal of endometriomas in this population, transvaginal hydrolaparoscopy (TVHL) has been recommended in adolescent patients with ovarian endometriomas measuring < 3 cm<sup>[39]</sup>. More recently in 2018, Benagiano *et al.*<sup>[40]</sup> suggested TVHL for endometriotic cysts measuring < 20 mm and laparoscopic surgical removal of endometriotic cysts measuring > 20 mm in the context of disease that is refractive to medical treatment.

There are very few studies addressing the specific topic of surgical removal of endometriomas for fertility preservation in adolescents. Statistically significant findings from Coccia *et al.*<sup>[16]</sup> retrospective cohort study inclusive of women of all reproductive age with endometriomas who underwent IVF/ICSI showed an 8.2% implantation rate for the surgical removal group vs. 12% in the direct-to-IVF group, and 14.9% pregnancy rate in the surgical removal group vs. 24.9% in the direct-to-IVF group. Additional studies not limited to the adolescent population revealed that older age was found to be associated with lower AMH for both cystectomy and control groups<sup>[25]</sup>. Moreover, amongst women who had endometriomas removed surgically pre-IVF, higher pregnancy rates were found among women aged < 35 (34.3%) as compared to women aged > 35 (25.9%)<sup>[41]</sup>. One study described an 11-year-old patient with endometrioma who presented initially with amenorrhea and had spontaneous menarche post-surgical removal<sup>[42]</sup>.

## **DISCUSSION**

# Size and type of endometrioma can influence appropriateness of surgical management

Studies have shown that bilateral endometriomas and those larger than 7 cm are associated with more damage to ovarian reserve due to surgery, as compared to those that are unilateral and smaller than 7 cm [43]. Regarding laparoscopic surgical removal, damage to ovarian tissue may be proportionally related to the size of the endometrioma: excision of cysts measuring > 4 cm results in more significant damage [44]. Recently, Coccia *et al.* [16] reported that size is perhaps the most significant factor with regard to ovarian retrieval: for each mm increase in size, there is a decline in predicted number of oocytes retrieved. Bilateral ovarian endometrioma removal presents a worse outcome as compared to unilateral endometriomas: the decline in ovarian reserve, independent of age and destruction of the ovarian parenchyma, still predicts a worse outcome *vs.* unilateral and no surgery [16]. On the other hand, Ashrafi *et al.* [12] found in their prospective cohort study that clinical outcomes - such as fertilization, maturation rate and total formed embryos - were no different between unilateral endometriomas and no endometrioma. This is consistent with findings by Yu *et al.* [45] that there were no significant associations found among laterality of endometrioma, ovarian reserve, and pregnancy outcomes of IVF/ICSI for women with infertility having undergone laparoscopic cystectomy.

#### Ovarian reserves

Most studies employ the stripping technique to treat endometriomas in order to reduce recurrence, at the expense of significant damage to healthy ovarian tissue. One retrospective cross-sectional study found that AMH was not reduced in patients with endometriomas independently, but that it was reduced in patients with previous endometrioma removal surgery [46]. However, another study showed that among young women (aged 18-22) there were statistically significant lower median AMH levels even prior to surgery in those with bilateral endometriomas as compared to controls and those with unilateral endometriomas [47]. In a recent prospective case-control study which compared women without endometriomas, women with endometriomas, and women who had surgical removal of endometriomas, it was found that damage to ovarian reserve increased respectively across all three groups [27]. This presents the possibility that ovarian reserve damage may be proportional to the extent and frequency of surgery, again, with all employing the stripping technique. In many of these studies, it is suggested therefore to assess ovarian reserve before undertaking surgical removal of endometriomas, and that this factor may be significant enough to recommend against surgical removal. Proper preoperative evaluation, and adequate training and experience of the laparoscopist, are crucial parameters that determine the long-term success of the endoscopic approach [48,49].

# Surgery as a means of preserving ovarian tissue

Surgical removal of endometriomas can enable cryopreservation of ovarian tissue. During surgical removal of endometriomas, healthy fragments of ovarian cortex can be isolated and subsequently cryopreserved, reportedly a highly effective technique for fertility preservation [50]. Furthermore, Carrillo *et al.* [50] recommended that ovarian tissue preservation through cryotherapy be individualized based on factors that overlap with those we have identified as priorities for the surgical management of endometrioma: patient's age, ovarian reserve status, presence of bilateral lesions, and repeated surgery. In the adolescent population, ovarian tissue and/or oocyte cryopreservation is especially important to optimize future fertility as suggested by Benagiano *et al.* [40].

Since endometriomas progressively damage ovarian reserves, it seems logical that the surgical treatment of an endometrioma of a smaller size, preferably lower than 3 cm, would preserve healthy ovarian tissue. The problem is we lack the scientific knowledge to identify those patients that will rapidly deteriorate and develop larger lesions. Gynaecologists who perform TVHL can operate on small endometriomas less than 3 cm with precision and safety using 5Fr instruments<sup>[51]</sup>.

## Adolescent population

Adolescents and very young women with endometriomas present a very high risk of premature ovarian failure and infertility. Endometriomas in adolescents may have a different pathophysiological origin as well as different manifestation from that of adult endometriosis. The diagnosis of endometriosis in adolescents is often delayed. This delay is attributable to several factors including a puzzling clinical picture such as the presence of both cyclic and acyclic pain [52], lower proportion of incidental findings (23%) as compared to adults [53], or lesions which are difficult to identify laparoscopically due to clear color and benign appearances [57]. Yet, up to 80% of adolescents with chronic pelvic pain refractory to medical treatment end up with a diagnosis of endometriosis [54]. Currently, the diagnostic pathway involves presence of relevant symptoms (i.e., chronic pelvic pain, dysmenorrhea), response/no response to medical treatment, and finally diagnostic laparoscopy [37]. Once endometrioma is diagnosed, treatment follows guidelines mentioned previously - surgery is indicated if refractive to medical treatment. There are currently no original studies investigating the early detection and subsequent surgical removal of endometriomas in the adolescent population as it relates to the patients' fertility goals. Much of the existing body of research focuses on older adults because these are the women presenting with concerns for fertility or are actively seeking IVF; however, as endometriosis may often be present but lying dormant and undiagnosed

throughout adolescence, there is a major opportunity for early diagnosis and treatment at the very initial stages when focis of 2-3 mm in diameter of endometriosis appear on the ovarian surface, accompanied by neoangiogenesis and chronic inflammation promoting adhesions, ovarian dysfunction and infertility.

The main concern with regard to endometrioma surgery for adolescents is the high risk of future recurrence. A retrospective cohort study showed that long-term recurrence of endometriosis is higher amongst younger women as compared to older women sociated with recurrence in a 2014 retrospective study comparing recurrence rates across subgroups of 550 women with endometriomas subgroups. In their 2017 study of adolescents with endometrioma who had undergone laparoscopic cyst removal via enucleation, Lee *et al.* found that 16.2% experienced recurrence after first-line surgery, and that recurrence rates increased proportionally to time since surgery. An attempt to strip the pseudocapsule to reduce the risk of recurrence will lead to the destruction of a high volume of healthy ovarian tissue with inadvertent high AMH results and infertility.

# Proposal for individualization of management by case identification

Based on the literature, the clinical assessment of endometriomas requires endoscopic establishment of the diagnosis. High-risk adolescents, in addition to older women seeking fertility treatment, can benefit from early diagnosis of endometrioma. It is therefore essential that early identification of eligible patients is improved and standardized, through stepwise clinical reasoning and diagnostic testing as presented in Figure 2.

Modern ultrasound scanning machines enable accurate diagnosis of endometriomas as small as 1.0 cm, depending on the knowledge of the operator and BMI of the patient<sup>[58,59]</sup>. In addition to diagnosing endometriomas, the myometrial and the sub-endometrial areas should be meticulously examined, as adenomyosis and adenomyotic cysts may be found; when endometriomas measuring < 3 cm are identified, we should proceed with TVHL. Bigger endometriomas can progress straight to IVF or be treated with laparoscopic surgery. Figure 2 outlines options regarding endometrioma management.

Performing standard laparoscopic surgery using 5 mm bipolar instruments on small endometriomas < 5 cm minimizes the probability of preserving healthy ovarian tissue. Instead, smaller sized endometriomas enable an "easier" operation to be performed that results in less damage to healthy ovarian tissue, such as, surgery with 5F bipolar ball or Argon/Plasma jet laser<sup>[51]</sup>. This also reflects the change to transvaginal surgery as a preferable technique over standard laparoscopy in the case of small endometriomas prior to IVF<sup>[51]</sup>. Experts in reproductive surgery increasingly support the ablation method using bipolar techniques, avoiding excessive coagulation and carbonization effect<sup>[60]</sup>. Carrillo *et al.*<sup>[50]</sup> summarized various factors influencing post-surgery ovarian reserve, one of which was the competence of the surgeon as measured by the ability of the surgeon to minimize removal of healthy tissue, identify the extent of endometriotic infiltration and the borders of the lesion, and the ability to minimize coagulation during the procedure. The different treatment options of endometriomas in adolescents and very young women, according to their clinical characteristics are presented in Figure 2.

Recently, Roman *et al.*<sup>[61]</sup> proposed using plasma energy ablation as an alternative to cystectomy, finding first in their pilot study of eight women that this technique may spare 90% of healthy ovarian parenchyma that would otherwise be removed during cystectomy. In a subsequent study (30 women with unilateral endometrioma and no previous surgery), they found a statistically significant reduction in ovarian volume and antral follicle count (AFC) (P < 0.001) among women who were operated by cystectomy as compared to those operated on by plasma energy ablation. This association was independent of age, previous pregnancy, and endometrioma size<sup>[62]</sup>.

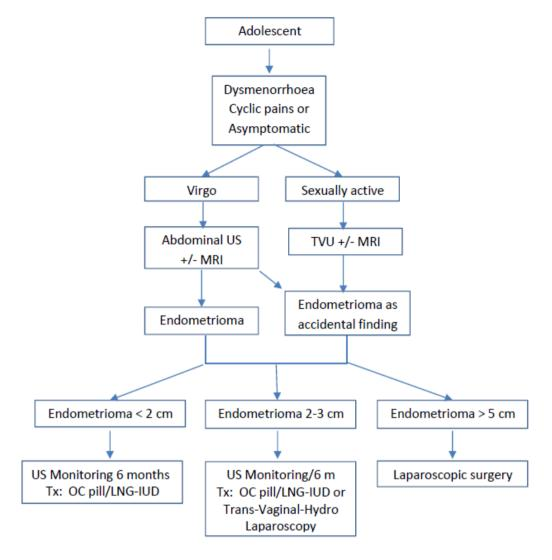

Figure 2. Treatment options for adolescents with endometriomas according to their clinical characteristics. TVU: transvaginal ultrasound; MRI: magnetic resonance imaging; US: ultrasound; OC: oral contraceptive; LNG-IUD: levonorgestrel intrauterine device

## Limitations of review

There are important limitations in both the quality and quantity of the available evidence. The lack of randomized control trials (RCTs) investigating surgical management of endometriomas and IVF significantly impacts the quality of evidence. This lack of RCTs results in (1) the inability to have internationally consistent guidelines and (2) a high level of inconsistency and contradiction in the pros and cons analysis of results. Overall, despite endometriosis and endometrioma being two relatively high yield research areas, endometriomas in IVF is a contemporary issue, which is reflected in limited existing data; available data often refer to endometriosis as whole, which resulted in their exclusion from our analysis, and among studies specific to endometriomas there are very limited material evaluating surgical treatment in the context of IVF. This is evidenced by the minimal number of recent studies matching our search criteria on the surgical removal of endometriomas *vs.* non-surgical as pre-IVF treatments (four studies). In addition to these limitations, which affect the yield for adolescent-focused endometrioma research, there is a dearth of studies on the effect on long-term fertility following surgical removal of ovarian endometriomas in adolescents. Despite making exceptions to the exclusion criteria to include more studies, the analysis was extremely limited.

There are specific limitations of the literature to acknowledge. The articles cited in the pros and cons analysis in which there was insufficient information on study size and patient characteristics may have provided biased or skewed data based on unknown factors relating to population characteristics. Regarding the diagnosis of malignancy following surgical removal of endometriomas, for which two articles were cited in Table 1, the majority of available data is limited to theoretical deduction or speculation, rather than statistically significant conclusions due to lack of (prospective studies or RCTs) studies investigating this specific association.

#### Conclusive remarks

Surgery for endometriosis/endometriomas has a strong potential to increase fertility and optimize ART outcomes under certain circumstances. Surgical outcomes depend significantly on the patient's age, size of endometrioma, interest in fertility preservation, and on the surgeon's skill and experience. Adolescents with endometriomas, considered a high-risk patient population due to delayed diagnosis and vulnerable fertility, stand to benefit from surgical removal not only as it is currently indicated for treatment but also, for long-term fertility preservation. Endometriosis is a very aggressive disease that severely compromises the quality of life and fertility of women, and TVHL can provide an early diagnosis for the treatment of high-risk patients.

Minimal invasive surgery of endometriomas offers safe and effective management. Several reports have demonstrated that recurrent operations of endometriomas, operating on bilateral endometriomas and big endometriomas > 7 cm are associated with diminished pregnancy rates. This evidence must guide the laparoscopic gynaecologist in his/her adjustment and modification of surgical protocols and especially, the timing of operation. Furthermore, endometrioma removal via plasma energy ablation is a relatively new but promising method with regard to both symptom and fertility improvement. A 2019 retrospective study of 21 women showed decrease in post-operative dysmenorrhea, dyspareunia and chronic pelvic pain as compared to preoperative baseline, as well as a 46.2% post-operative pregnancy rate<sup>[63]</sup>. While promising, currently there are no clear guidelines regarding ablation as research remains limited due to the lack of robust studies directly comparing ablation to other minimally invasive techniques.

Ultimately, the absence of randomized controlled studies as well as the significant damage to ovarian reserve resulting from the endometriosis disease process itself result in a topic that has garnered significant controversy over the years. An individualized approach to decision making on the surgical removal of endometriomas that is focused on early detection and optimization of ovarian reserve, as well as having a well-trained laparoscopic surgeon, are all essential for guiding management and improving fertility outcomes.

# **DECLARATIONS**

## Authors' contributions

Both authors contributed equally to the study.

Made substantial contributions to conception and design of the study and performed data analysis and interpretation, construction of the figures: Tanos V

Performed data acquisition, major writing of the manuscript, as well as provided administrative, technical, and material support: Sowah E

# Availability of data and materials

Data supporting the findings can be found in several publications as described in Materials and methods section of the manuscript.

## Financial support and sponsorship

None.

#### **Conflicts of interest**

All authors declared that there are no conflicts of interest.

## Ethical approval and consent to participate

Not applicable.

## Consent for publication

Not applicable.

# Copyright

© The Author(s) 2020.

#### **REFERENCES**

- 1. Jenkins S, Olive DL, Haney AF. Endometriosis: pathogenetic implications of the anatomic distribution. Obstet Gynecol 1986;67:335-8.
- Carnahan M, Fedor J, Agarwal A, Gupta S. Ovarian endometrioma: guidelines for selection of cases for surgical treatment or expectant management. Exp Rev Obstet Gynecol 2013;8:29-55.
- 3. Hughesdon PE. The structure of endometrial cysts of the ovary. J Obstet Gynaecol Br Emp 1957;64:481-7.
- 4. Donnez J, Nisolle M, Gillet N, Smets M, Bassil S, et al. Large ovarian endometriomas. Hum Reprod 1996;11:641-6.
- 5. Tanos V, El Akhras S. The effect of hemostatic method on ovarian reserve following endometrioma excision. Glob J Reproductive Med 2017;1:555564
- 6. Redwine D. Ovarian endometriosis: a marker for more extensive pelvic and intestinal disease. Fertil Steril 1999;72:310-5.
- Arruda MS, Petta CA, Abrao MS, et al. Time Elapsed From Onset of Symptoms To Diagnosis of Endometriosis in A Cohort Study of Brazilian Women. Hum Reprod 2003;18:756-9.
- 8. Jayaprakasan K, Becker C, Mittal M. on behalf of the Royal College of Obstetricians and Gynaecologists. The effect of surgery for endometriomas on fertility, scientific impact paper No. 55. BJOG 2018;125:e19-e28.
- 9. Kumbak B, Kahraman S, Karlikaya G, Lacin S, Guney A. In vitro fertilization in normoresponder patients with endometriomas: comparison with basal simple ovarian cysts. Gynecol Obstet Invest 2008;65:212-6.
- Hamdan M, Dunselman G, Li TC, Cheong Y. The impact of endometrioma on IVF/ICSI outcomes: a systematic review and metaanalysis. Hum Reprod Update 2015;21:809-25.
- 11. Mao YH, Zhou C, Zaccabri A. Outcome of the IVF for the Patients with Endometrioma Associated Infertility. J Reprod Contraception 2009;20:19-26. doi: 10.1016/S1001-7844(09)60003-1
- 12. Ashrafi M, Fakheri T, Kiani K, Sadeghi M, Akhoond MR. Impact of the endometrioma on ovarian response and pregnancy rate in in vitro fertilization cycles. Int J Fertil Steril 2014;8:29-34.
- 13. Wong BC, Gillman NC, Oehninger S, Gibbons WE, Stadtmauer LA. Results of in vitro fertilization in patients with endometriomas: is surgical removal beneficial? Am J Obstet Gynecol 2004;191:597-606; discussion 606-7.
- 14. Garcia-Velasco JA, Mahutte NG, Corona J, Zúñiga V, Gilés J, et al. Removal of endometriomas before in vitro fertilization does not improve fertility outcomes: a matched, case-control study. Fertil Steril 2004;81:1194-7.
- 15. Bongioanni F, Revelli A, Gennarelli G, Guidetti D, Delle Piane LD, et al. Ovarian endometriomas and IVF: a retrospective case-control study. Reprod Biol Endocrinol 2011;9:81.
- 16. Coccia ME, Rizzello F, Capezzuoli T, Evangelisti P, Cozzi C, et al. Bilateral endometrioma excision: surgery-related damage to ovarian reserve. Reprod Sci 2019;26:543-50.
- 17. Somigliana E, Vercellini P, Vigano P, Ragni G, Crosignani PG. Should endometriomas be treated before IVF-ICSI cycles? Hum Reprod Update 2006;12:57-64.
- 18. The Practice Committee of the American Society of Reproductive Medicine. Endometriosis and infertility: a committee opinion. Fertil Steril 2012;98:591-8.
- 19. Benaglia L, Cardellicchio L, Guarneri C, Paffoni A, Restelli L, et al. IVF outcome in women with accidental contamination of follicular fluid with endometrioma content. Eur J Obstet Gynecol Reprod Biol 2014;181:130-4.
- 20. Ferrero S, Scala C, Tafi E, Racca A, Venturini PL, et al. Impact of large ovarian endometriomas on the response to superovulation for in vitro fertilization: a retrospective study. Eur J Obstet Gynecol Reprod Biol 2017;213:17-21.
- 21. Rizk B, Turki R, Lotfy H, Ranganathan S, Zahed H, et al. Surgery for endometriosis-associated infertility: do we exaggerate the magnitude of effect? Facts Views Vis Obgyn 2015;7:109-18.
- 22. Yang C, Geng Y, Li Y, Chen C, Gao Y. Impact of ovarian endometrioma on ovarian responsiveness and IVF: a systematic review and meta-analysis. Reprod Biomed Online 2015;31:9-19.

- 23. Demirol A, Guven S, Baykal C, Gurgan T. Effect of endometrioma cystectomy on IVF outcome: a prospective randomized study. Reprod Biomed Online 2006;12:639-43.
- Pearce CL, Templeman C, Rossing MA, Lee A, Near AM, et al.; Ovarian Cancer Association Consortium. Association between
  endometriosis and risk of histological subtypes of ovarian cancer: a pooled analysis of case-control studies. Lancet Oncol 2012;13:385-94.
- 25. Hwu YM, Wu FS, Li SH, Sun FJ, Lin MH, et al. The impact of endometrioma and laparoscopic cystectomy on serum anti-Müllerian hormone levels. Reprod Biol Endocrinol 2011;9:80.
- 26. Uncu G, Kasapoglu I, Ozerkan K, Seyhan A, Oral Yilmaztepe A, et al. Prospective assessment of the impact of endometriomas and their removal on ovarian reserve and determinants of the rate of decline in ovarian reserve. Hum Reprod 2013;28:2140-5.
- 27. Turkcuoglu I, Melekoglu R. The long-term effects of endometrioma surgery on ovarian reserve: a prospective case-control study. Gynecol Endocrinol 2018;34:612-5.
- 28. Raffi F, Metwally M, Amer S. The impact of excision of ovarian endometrioma on ovarian reserve: a systematic review and metaanalysis. J Clin Endocrinol Metab 2012;97:3146-54.
- 29. Somigliana E, Berlanda N, Benaglia L, Viganò P, Vercellini P, et al. Surgical excision of endometriomas and ovarian reserve: a systematic review on serum antimüllerian hormone level modifications. Fertil Steril 2012;98:1531-8.
- 30. Alborzi S, Keramati P, Younesi M, Samsami A, Dadras N. The impact of laparoscopic cystectomy on ovarian reserve in patients with unilateral and bilateral endometriomas. Fertil Steril 2014;101:427-34.
- 31. Muzii L, Bianchi A, Bellati F, Cristi E, Pernice M, et al. Histologic analysis of endometriomas: what the surgeon needs to know. Fertil Steril 2007;87:362-6.
- 32. Perlman S, Kjer JJ. Ovarian damage due to cyst removal: a comparison of endometriomas and dermoid cysts. Acta Obstet Gynecol Scand 2016:95:285-90.
- 33. Maignien C, Santulli P, Gayet V, Lafay-Pillet MC, Korb D, et al. Prognostic factors for assisted reproductive technology in women with endometriosis-related infertility. Am J Obstet Gynecol 2017;216:280.e1-e9.
- 34. Filippi F, Benaglia L, Paffoni A, Restelli L, Vercellini P, et al. Ovarian endometriomas and oocyte quality: insights from in vitro fertilization cycles. Fertil Steril 2014;101:988-93.e1.
- 35. Ruiz-Flores FJ, Garcia-Velasco JA. Is there a benefit for surgery in endometrioma-associated infertility? Curr Opin Obstet Gynecol 2012;24:136-40.
- 36. European Society for Human Reproduction and Embryology. Guideline for the Diganosis and Treatment of Endometriosis. Accessed on 10 October 2019: http://guidelines.endometriosis.org/adolescents.html.
- 37. American College of Obstetricians and Gynecologists. ACOG Committee Opinion No.760: Dysmenorrhea and endometriosis in the adolescent. American College of Obstetricians and Gynecologists. Obstet Gynecol 2018;132:e249-58.
- 38. Endometriosis Treatment Italian Club. When more is not better: 10 don'ts in endometriosis management. An ETIC\* position statement. Human Reprod Open 2019;(3):hoz009.
- 39. Almog B, Shehata F, Sheizaf B, Tan SL, Tulandi T. Effects of ovarian endometrioma on the number of oocytes retrieved for in vitro fertilization. Fertil Steril 2011;95:525-7.
- 40. Benagiano G, Guo SW, Puttemans P, Gordts S, Brosens I. Progress in the diagnosis and management of adolescent endometriosis: an opinion. Reprod Biomed Online 2018;36:102-14.
- 41. Barri PN, Coroleu B, Tur R, Barri-Soldevila PN, Rodríguez I. Endometriosis-associated infertility: surgery and IVF, a comprehensive therapeutic approach. Reprod Biomed Online 2010;21:179-85.
- 42. Gogacz M, Sarzynski M, Napierala R, Sierocińska-Sawa J, Semczuk A. Ovarian Endometrioma in an 11-year-old girl before menarche: A case study with literature review. J Pediatr Adolesc Gynecol 2012;25:e5-e7. doi: 10.1016/j.jpag.2011.09.009
- 43. Chen Y, Pei H, Chang Y, Chen M, Wang H, et al. The impact of endometrioma and laparoscopic cystectomy on ovarian reserve and the exploration of related factors assessed by serum anti-Mullerian hormone: a prospective cohort study. J Ovarian Res 2014;7:108.
- 44. Tang Y, Chen SL, Chen X, He YX, Ye DS, et al. Ovarian damage after laparoscopic endometrioma excision might be related to the size of cyst. Fertil Steril 2013;100:464-9.
- 45. Yu HT, Huang HY, Lee CL, Soong YK, Wang CJ. Side of ovarian endometrioma does not affect the outcome of in vitro fertilization/intracytoplasmic sperm injection in infertile women after laparoscopic cystectomy. J Obstet Gynaecol Res 2015;41:717-21.
- 46. Streuli I, de Ziegler D, Gayet V, Santulli P, Bijaoui G, et al. In women with endometriosis anti-Müllerian hormone levels are decreased only in those with previous endometrioma surgery. Hum Reprod 2012;27:3294-303.
- 47. Nieweglowska D, Hajdyla-Banas I, Pitynski K, Banas T, Grabowska O, et al. Age-related trends in anti-Mullerian hormone level in women with unilateral and bilateral endometiromas prior to surgery. Reproductive Biology and Endocrinology. 2015;128. doi: 10.1186/s12958-015-0125-x
- 48. Jones KD, Sutton CJ. Recurrence of chocolate cysts after laparoscopic ablation. J Am Assoc Gynecol Laparosc 2002;9:315-20.
- 49. Pados G, Tsolakidis D, Bontis J. Laparoscopic Management of the Adnexal Mass. Annals of the New York Academy of Sciences. 2006; 1092:211-28.
- 50. Carrillo L, Seidman DS, Cittadini E, Meirow D. The role of fertility preservation in patients with endometriosis. J Assist Reprod Genet 2016;33:317-23.
- 51. Gordts S, Puttemans P, Gordts S, Valkenburg M, Brosens I, et al. Transvaginal endoscopy and small ovarian endometriomas: unravelling the missing link? Gynecol Surg 2014;11:3-7.
- 52. Parasar P, Ozcan P, Terry KL. Endometriosis: epidemiology, diagnosis and clinical management. Curr Obstet Gynecol Rep 2017;6:34-41.
- 53. Lee DY, Kim HJ, Yoon BK, Choi D. Clinical characteristics of adolescent endometrioma. J Pediatr Adolesc Gynecol 2013;26:117-9.

- 54. Yeung P, Gupta S, Gieg S. Endometriosis in adolescents: a systematic review. J Endometr Pelvic Pain Disorders 2017;9:17-29.
- 55. Tandoi I, Somigliana E, Riparini J, Ronzoni S, Vigano P, et al. High rate of endometriosis recurrence in young women. Journal of Pediatric and Adolescent Gynecology. 2011;24:376-9.
- 56. Maul LV, Morrison JE, Schollmeyer T, et al. Surgical Therapy of Ovarian Endometrioma: Recurrence and Pregnancy Rates. Journal of the Society of Laparoendoscopic Surgeons. 2014;18:1-8.
- 57. Lee SY, Kim ML, Seong SJ, Bae JW, Cho YJ. Recurrence of ovarian endometrioma in adolescents after conservative, laparoscopic cyst enucleation. J Pediatr Adolesc Gynecol 2017;30:228-33.
- 58. Sharma A, Gentry-Maharaj A, Burnell M, Fourkala EO, Campbell S, et al.; UK Collaborative Trial of Ovarian Cancer Screening (UKCTOCS). Assessing the malignant potential of ovarian inclusion cysts in postmenopausal women within the UK Collaborative Trial of Ovarian Cancer Screening (UKCTOCS): a prospective cohort study. BJOG 2012;119:207-19.
- 59. Teede HJ, Misso ML, Costello MF, Dokras A, Laven J, et al. International PCOS Network. International evidence-based guideline for the assessment and management of polycystic ovarian syndrome. Monash University 2018. Available from: https://www.monash.edu/medicine/sphpm/mchri/pcos/guideline [Last accessed on 7 May 2020]
- 60. Motte I, Roman H, Clavier B, Jumeau F, Chanavaz-Lacheray I, et al. In Vitro Fertilization Outcomes After Ablation of Endometriomas Using Plasma Energy: A Retrospective Case-Control Study. Gynecol Obstet Fertil 2016:44:541-7.
- 61. Roman H, Pura I, Tarta O, Mokdad C, Auber M, et al. Vaporization of ovarian endometrioma using plasma energy: histologic findings of a pilot study. Fertil Steril 2011;95:1853-6.e1-4.
- 62. Roman H, Auber M, Mokdad C, Martin C, Diguet A, et al. Ovarian endometrioma ablation using plasma energy versus cystectomy: a step toward better preservation of the ovarian parenchyma in women wishing to conceive. Fertil Steril 2011;96:1396-400.
- 63. Lockyer EK, Schreurs A, Lier M, Dekker J, Melgers I, et al. Treatment of ovarian endometriomas using plasma energy in endometriosis surgery: effect on pelvic pain, return to work, pregnancy and cyst recurrence. Facts Views Vis Obgyn 2019;11:49-55.
- 64. Benaglia L, Bermejo A, Somigliana E, Scarduelli C, Ragni G, et al. Pregnancy outcome in women with endometriomas achieving pregnancy through IVF. Hum Reprod 2012;27:1663-7.
- 65. Roustan A, Perrin J, Debals-Gonthier M, Paulmyer-Lacroix O, Agostini A, et al. Surgical diminished ovarian reserve after endometrioma cystectomy versus idiopathic DOR: comparison of in vitro fertilization outcome. Human Reproduction 2015;30:840-7.